INFECTIVE ENDOCARDITIS WITH SPONDYLODISCITIS AFTER PROSTATE BIOPSY

Fernando Pivatto Júnior¹, Carolina Stedile², Juliano Adams Perez², Cristiane Bauermann Leitão³

Clin Biomed Res. 2014;34(1):80-83

1 Serviço de Medicina Interna, Hospital de Clínicas de Porto Alegre – Porto Alegre (RS), Brazil.

2 Serviço de Radiologia, Hospital de Clínicas de Porto Alegre – Porto Alegre (RS), Brazil.

3 Departamento de Medicina Interna, Universidade Federal do Rio Grande do Sul – Porto Alegre (RS), Brazil.

Corresponding author:

Cristiane Bauermann Leitão crisbleitao@yahoo.com.br Porto Alegre, RS, Brasil

ABSTRACT

Transrectal ultrasound-guided prostate needle biopsy is the ideal method of obtaining prostate specimens for histological analysis and is therefore often used in clinical practice. In most studies, prostate biopsy is considered a safe procedure with few major complications. In the present report, we describe a case of endocarditis with spondylodiscitis, two very rare complications associated with prostate biopsy.

In the present report, we describe a case of infective endocarditis (IE) with spondylodiscitis (SD), two very rare complications of prostate biopsy. Only a few cases have been described in the literature reporting IE or SD as complications of prostate biopsy.

Keywords: endocarditis; discitis; prostate; biopsy; needle.

A 75-year-old former smoker man presented with 2 days of sudden onset back pain. The pain worsened with spinal mobilization and impaired his mobility, partially improving with rest. The patient did not report any associated paresis, paresthesia or prior history of back pain.

Past medical history included diabetes, hypertension, ischemic stroke with no significant sequelae, and benign prostatic hyperplasia. The patient had underwent a prostatic biopsy 2 weeks before the onset of symptoms due to an increase in the prostate-specific antigen (19.2ng/mL), which was negative for neoplasia. He had received antibiotic prophylaxis with ciprofloxacin (oral, 500mg twice daily for 3 days, starting the morning of the procedure).

Physical examination showed pale mucous membranes, high fever (38.1°C), and tachycardia (heart rate 102bpm). There was no other significant finding. Lower back was tender on palpation.

Admission lab tests showed anemia (hemoglobin 9.8g/dL), leukocytosis (19,750/L, with 10% of bands), elevated c-reactive protein (CRP) levels

(265mg/dL, normal value: < 5mg/dL) and high erythrocyte sedimentation rate (ESR) (82mm/h, normal value: < 30mm/h). Urine sediment was normal and urine culture was negative for bacteria. Signs of chronic obstructive pulmonary disease and small bilateral pleural effusions were observed on a chest x-ray. A lumbosacral column x-ray showed only degenerative changes.

A computed tomography (CT) scan of the lumbosacral spine was performed and showed vertebral degenerative changes and an extensive splenic hypodense lesion (7.4 x 7.0cm) (Figure 1), suggestive of splenic infarction. Upon suspicion of SD, empirical antibiotic treatment was initiated (cefepime 2g three times a day plus vancomycin 1g twice daily). A magnetic resonance imaging (MRI) was performed and showed alterations suggestive of SD (Figure 2). In addition, blood cultures collected upon admission showed the growth of *Enterococcus* sp. (susceptible to ampicillin and vancomycin; resistant to high-level streptomycin and gentamicin), and antibiotic therapy was guided by the antibiogram (ampicillin 3g four times a day).

Based on these findings, diagnosis of IE was considered. A transesophageal echocardiography was carried out and revealed a vegetation of 1.6 x 1.0cm adhering to the aortic valve coronary leaflet, with leaflet perforation causing a mild to moderate eccentric regurgitation. The patient developed heart failure, requiring valve replacement, and completely recovered after four weeks of intravenous antibiotic therapy (standard treatment duration for native valve IE with negative valve culture). At 12-month follow-up, there were no signs of clinical or laboratory relapse.

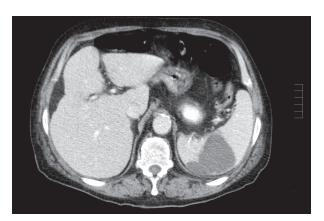

Figure 1: Splenic cystic wedge-shaped lesion. There is peripheral enhancement of the splenic capsule. These findings suggest splenic infarction.

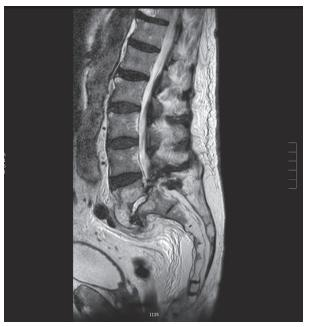

Figure 2: T2-weighted image shows hyperintense signal of the L5-S1 intervertebral disc, which is suggestive of SD. There are associated degenerative changes.

DISCUSSION

Pyogenic SD is a primary infection of the nucleus pulposus of the intervertebral disc (10). In most SD cases, the primary route of infection seems to be hematogenous spread secondary to bacteremia (15). Due to the avascular nature of the intervertebral disc space in adults, SD is rarely observed (16), with incidences ranging from 0.4 to 2.4 per 100,000 individuals each year (10).

Often there is a relatively recent history of an infective focus elsewhere, usually treated with antibiotic therapy. Recent history of an invasive procedure or surgery is important (3), as was the case with our patient. Although clinical presentation of SD varies, it typically presents as insidious onset of localized back pain combined with non-specific symptoms (17).

Laboratory findings may vary depending on the grade and causative agent, often revealing elevated ESR, white blood cell count and CRP values (3). Blood cultures should be collected on admission, and ideally a CT-guided biopsy of the infected disc should be performed in order to confirm diagnosis, identify the causal agent, precisely determine antibiotic sensitivity, and initiate the appropriate treatment (18). Biopsy was not performed in our patient, and diagnosis was made based on the

whole clinical picture. Diagnosis of SD can be confirmed by a bone scintigraphy, CT scan or MRI, with the latter being the most sensitive technique in the acute phase (19). Contrast enhancement is the earliest sign and pathognomonic in the acute inflammatory episode (3).

Treatment includes conservative treatment surgery. Antibiotics and immobilization and constitute the conservative treatment. Surgery may be indicated for spinal cord and radicular compression, biomechanical instability, severe persistent pain, or abscess (3). Antimicrobial therapy alone is appropriate for most cases (20). Empirical therapy should cover Staphylococcus aureus and Gram-negative organisms, taking into account local susceptibility rates and the likelihood of colonization with resistant organisms (21). Most authors recommend 4 to 6 weeks of intravenous therapy followed by 3 to 6 months of oral therapy (20). The overall rates for mortality and recurrence of infection have been reported as 2-11%. Recurrence is usually within six months, rarely up to one year (3).

SD may sometimes be the presenting sign of an IE. Early diagnosis of IE as the source of the SD is often difficult because clinical and radiologic patterns are similar to those present in SD alone. In all patients with SD, IE should be excluded, particularly in patients with a history of heart valve disease (22).

The frequency of this association is still controversial, ranging from 0.6-2.2% (23,24) when patients with known SD were screened for IE to 10-15% (22,26) when patients with known IE were screened for SD in retrospective studies. The most common clinical picture of this association is musculoskeletal symptoms preceding diagnosis of IE (19).

Except for duration of treatment and hospitalization, a previous study (26) did not find any significant differences between IE with and without SD, especially regarding patient age and gender, clinical and laboratory features, and evolution of disease. The prolonged treatment of patients with IE and SD can be explained by the lengthy treatment of SD. Although prognosis depends mainly on the valvular disease, appropriate determination of this association has important consequences, e.g., need for a longer antibiotic therapy course and a correct interpretation and target investigation of persistent elevated inflammatory markers (19).

We presented a case of SD with IE following a prostate biopsy. It was successfully treated with four-week ampicillin monotherapy and valve replacement. SD and IE together are a very rare complication of this procedure, and both diagnoses should be considered even when only one of them presents symptoms.

References

- Chiang IN, Chang SJ, Pu YS, Huang KH, Yu HJ, Huang CY. Major complications and associated risk factors of transrectal ultrasound guided prostate needle biopsy: a retrospective study of 1875 cases in Taiwan. J Formos Med Assoc. 2007;106(11):929-34.
- Ecke TH, Gunia S, Bartel P, Hallmann S, Koch S, Ruttloff J. Complications and risk factors of transrectal ultrasound guided needle biopsies of the prostate evaluated by questionnaire.Urol Oncol. 2008;26(5):474-8.
- Karapolat H, Akkoç Y, Arda B, Sesli E. Spondylodiscitis caused by sudden onset back pain following transrectal ultrasonography-guided prostate biopsy: a case report. Agri. 2009;21(3):121-5.
- Ansari J, Garcha GS, Huang H, Bakaeen FG, Virani SS, Jneid H. Acute aortic valve rupture from infective endocarditis after transrectal prostate biopsy: a call to revise the AHA guidelines for prevention of infective endocarditis. Clin Med Insights Case Rep. 2013;6:29-33.
- Arain FA, Williams BD, Lick SD, Boroumand N, Ahmad M. Echocardiographic, histopathologic, and surgical findings in Staphylococcus lugdunensis mitral valve endocarditis after prostate biopsy. Circulation. 2013;128(14):e204-6.
 - Irani J, Roblot F, Becq Giraudon B, Doré B. Acute bacterial endocarditis secondary to transrectal ultrasound-guided prostatic biopsy. Scand J Urol Nephrol. 2002;36(2):156-7.

- Roblot F, Le MG, Irani J, Paccalin M, Roblot P, Grollier G, Becq-Giraudon B. Infective endocarditis after transrectal prostatic biopsy. Scand J Infect Dis. 2002;34(2):131.
- Fradet V, McCormack M, Perrotte P, Karakiewicz P, Saad F. An epidural abscess following transrectal ultrasound-guided biopsies of the prostate. Can J Urol. 2005;12(6):2899-900.
- Junquera Crespo JM, Fernández-Escribano M, Santos Gil I. Prostatic biopsy and spondylodiscitis. An Med Interna. 2000;17(3):161-2.
- Kaya M, Kösemehmetoğlu K, Yildirim CH, Orman G, Çelebi Ö, Taşdemiroğlu E. Spondylodiscitis as a spinal complication of transrectal ultrasound-guided needle biopsy of the prostate. Spine (Phila Pa 1976). 2012;37(14): E870-2.
- Koefoed-Nielsen J, Mommsen S. Spondylodiscitis as a complication to ultrasound-guided transrectal prostatic biopsy. Ugeskr Laeger. 2002;165(1):51-2.
- Labarthe P, Laroche M, Massip P, Khedis M, Huyghe E, Plante P, et al. Epidural abscess after prostatic biopsies. Prog Urol. 2005;15(4):733-5.
- Majoros A, Bach D, Ostermann P, Amiri-Sani A. Spondylodiscitis caused by septicemia after transrectal prostate biopsy. An extremely rare complication--case report. Urologe A. 2004;43(11):1420-2.

- Taşdemiroğlu E, Sengöz A, Bagatur E. latrogenic spondylodiscitis. Case report and review of literature. Neurosurg Focus. 2004;16(6):ECP1.
- Lee KC, Tsai YT, Lin CY, Tsai CS. Vertebral osteomyelitis combined streptococcal viridans endocarditis. Eur J Cardiothorac Surg. 2003;23(1):125-7.
- Tufan MA, Hamide KK, Duygu EB, Ozlem A, Kadir T, Eftal YA. Spondylodiscitis and endocarditis caused by S. vestibularis. Braz J Infect Dis. 2010;14(4):377-9.
- 17. Kim JH, Kim SK, Kim DC, Park HC, Choi SI, Shin JH, et al. Recurrent infective endocarditis associated with pyogenic spondylodiskitis. Korean Circ J. 2011;41(3):167-70.
- Mauffrey C, Morgan-Hough C, John J. Spondylodiscitis, a red flag for endocarditis? A case report. Internet J Orthop Surg. 2006;3(2) [cited 2014 Mar 24]. Available from: http:// ispub.com/IJOS/3/2/5527
- Calderaro D, Gualandro DM, Yu PC, Marques AC, Puig LB, Caramelli
 B. Spondylodiscitis and infectious endocarditis: a round-trip to be considered. Braz J Infect Dis. 2008;12(6):544-5.
- Pigrau C, Almirante B, Flores X, Falco V, Rodríguez D, Gasser I, et al. Spontaneous pyogenic vertebral osteomyelitis and endocarditis: incidence, risk factors, and outcome. Am J Med. 2005;118(11):1287.

- Gouliouris T, Aliyu SH, Brown NM. Spondylodiscitis: update on diagnosis and management. J Antimicrob Chemother. 2010;65(Suppl 3):iii11-24.
- Morelli S, Carmenini E, Caporossi AP, Aguglia G, Bernardo ML, Gurgo AM. Spondylodiscitis and infective endocarditis: case studies and review of the literature. Spine. 2001;26(5):499-500.
- Hacène A, Flipo RM, Deprez X, Duquesnoy B, Delcambre B. Endocardites et spondylodiscites infectieuses. Rev Rhum. 1996;63(9):742.
- Calderaro D, Gualandro DM, Yu PC, Marques AC, Puig LB, Caramelli B. Spondylodiscitis and infectious endocarditis: a round-trip to be considered. Braz J Infect Dis. 2008;12(6):544-5.
- Meys E, Deprez X, Hautefeuille P, Flipo RM, Duquesnoy B, Delcambre B. Role of iatrogenic spondylodiscitis among pyogenic spondylodiscitis. 136 cases observed between 1980 and 1989. Rev Rhum Mal Osteoartic. 1991;58(12):839-46.
- Le Moal G, Roblot F, Paccalin M, Sosner P, Burucoa C, Roblot P, et al. Clinical and laboratory characteristics of infective endocarditis when associated with spondylodiscitis. Eur J Clin Microbiol Infect Dis. 2002;21(9):671-5.

Received: 15/12/2013 Accepted: 05/02/2014