UNIVERSIDADE FEDERAL DO RIO GRANDE DO SUL

FACULDADE DE MEDICINA

PROGRAMA DE PÓS-GRADUAÇÃO EM CIÊNCIAS MÉDICAS: ENDOCRINOLOGIA

PAPEL DO ANTIGENO CARBOIDRATO 19.9 COMO MARCADOR DE AGRESSIVIDADE NO CARCINOMA MEDULAR DE TIREOIDE

CARLA VAZ FERREIRA VARGAS

Porto Alegre, março de 2018.

UNIVERSIDADE FEDERAL DO RIO GRANDE DO SUL

FACULDADE DE MEDICINA

PROGRAMA DE PÓS-GRADUAÇÃO EM CIÊNCIAS MÉDICAS: ENDOCRINOLOGIA

PAPEL DO ANTIGENO CARBOIDRATO 19.9 COMO MARCADOR DE AGRESSIVIDADE NO CARCINOMA MEDULAR DE TIREOIDE

TESE DE DOUTORADO

CARLA VAZ FERREIRA VARGAS

Tese de Doutorado apresentada ao Programa de Pós-Graduação em Ciências Médicas: Endocrinologia da Universidade Federal do Rio Grande do Sul como requisito parcial para obtenção do título de Doutor em endocrinologia.

Orientadora: Prof^a. Dr^a. Ana Luiza Maia

Porto Alegre, março de 2018.

CIP - Catalogação na Publicação

```
Vargas, Carla Vaz Ferreira
Papel do antígeno carboidrato 19.9 como marcador
de agressividade no Carcinoma Medular de Tireoide /
Carla Vaz Ferreira Vargas. -- 2018.
52 f.
Orientadora: Ana Luiza Silva Maia.
Tese (Doutorado) -- Universidade Federal do Rio
Grande do Sul, Faculdade de Medicina, Programa de Pós-
Graduação em Ciências Médicas: Endocrinologia, Porto
Alegre, BR-RS, 2018.
1. Endocrinologia. 2. Tireoide. 3. Carcinoma
Medular de Tireoide. 4. CA19.9. I. Maia, Ana Luiza
Silva, orient. II. Título.
```

Elaborada pelo Sistema de Geração Automática de Ficha Catalográfica da UFRGS com os dados fornecidos pelo(a) autor(a).

AGRADECIMENTOS

À minha orientadora Profa. Dra. Ana Luiza Maia pela sua contribuição para o meu crescimento profissional e pessoal, pelo profissionalismo, dedicação, confiança e orientação a mim dedicados ao longo destes anos.

Aos coautores dos trabalhos desenvolvidos durante esses anos de doutorado, pela disponibilidade, colaboração e ajuda, dedicados ao desenvolvimento dos mesmos.

A todos os colegas do Grupo de Tireóide, especialmente as amigas Lucieli Ceolin, Shana Weber, Ana Patricia de Cristo, Carla Krause, Ana Paula Goularte e Simone Wajner, pela amizade, por tonar os meus dias mais alegres e palavras de incentivo nos momentos difíceis.

Aos profissionais do Centro de Pesquisa Experimental do Hospital de Clínicas de Porto Alegre – Laboratório de Patologia que contribuíram com a realização deste trabalho.

À minha família, pelo carinho e confiança a mim dedicados a cada nova escolha que faço, e acima de tudo pela família especial que formamos.

Ao meu esposo Vinícius, por toda compreensão, companheirismo e pelo constante incentivo para o meu crescimento, sempre me apoiando nas minhas escolhas.

À todas as pessoas e instituições que contribuíram direta ou indiretamente para a conclusão desta tese.

Esta Tese de Doutorado segue o formato proposto pelo Programa de Pós-Graduação em Ciências Médicas: Endocrinologia, Faculdade de Medicina, Universidade Federal do Rio Grande do Sul, sendo apresentada na forma de dois manuscritos sobre o tema da tese:

- Artigo de revisão: Advances and controversies in the management of medullary thyroid carcinoma; publicado no Current Opinion Oncology 2017, 29:25–32. Impact factor: 4.414.
- Artigo original: Role of antigen carbohydrate 19.9 as a marker of aggressiveness in thyroid medullary carcinoma

Dados preliminares do artigo original da presente tese foram apresentados nos seguintes eventos científicos:

- XVI Latin American Thyroid Congress, 2017, Rio de Janeiro/RJ Carbohydrate antigen 19.9 expression in tumor samples of medullary thyroid carcinoma is not associated with cellular dedifferentiation.
 *Travel Grant, na modalidade de apresentação pôster.
- XVII Encontro Brasileiro de Tireoide, 2016, Gramado/RS Expressão de antígeno carbohidrato 19.9 no carcinoma medular de tireoide.
 *Travel Grant, na modalidade de apresentação oral.

Além dos artigos que fazem parte da presente tese, ao longo do período do doutorado foram desenvolvidos os seguintes manuscritos:

- Global DNA Methylation Profile in Medullary Thyroid Cancer Patients. Ceolin, L; Goularte, APP; Ferreira, CV; Romitti, M; Maia, AL. Experimental and Molecular Pathology. Em revisão.
- Effect of 3-UTR RET Variants on RET mRNA Secondary Structure and Disease Presentation in Medullary Thyroid Carcinoma. Ceolin, L ; Romitti, M ; Siqueira, DR ; Ferreira, CV ; Scapineli, JO ; Assis-Brazil, B ; Maximiano, RV ; Amarante, TD ; Nunes, MCS ;Weber, G ; Maia, AL . Plos One, v. 11, p. e0147840, 2016.
- MAPK and SHH pathways modulate type 3 deiodinase expression in papillary thyroid carcinoma. Romitti, M ; Wajner, SM ; Ceolin, L ; Ferreira, CV ; Ribeiro, RVP ; Rohenkohl, HC ; Weber, SS ; Lopez, PLC ; Fuziwara, CS ; Kimura, ET ; Maia, AL. Endocrine Related Cancer, v. 23, p. 135-146, 2016.
- Role of *RET* genetic variants in men 2-associated pheochromocytoma. Siqueira, DR ; Ceolin, L ; Ferreira, CV ; Romitti, M ; Maia, SC ; Maciel, LMZ ; Maia, AL. European Journal of Endocrinology, v. 170, p. 400, 2014.
- Novos medicamentos no tratamento clínico do carcinoma medular de tireoide. Ferreira CV, Siqueira DR, Maia AL. In: Sociedade Brasileira de Endocrinologia e Metabologia; Graf H, Czepielewski M, Meirelles R, organizadores. PROENDOCRINO Programa de Atualização em Endocrinologia e Metabologia: Ciclo 5. Porto Alegre: Artmed/Panamericana; 2014. p.31-48. (Sistema de Educação Médica Continuada a Distância, v.3).

LISTA DE ABREVIATURAS E SIGLAS

AKT	Protein kinase B		
CA19.9	Carbohydrate antigen		
CEA	Carcinoembryonic antigen		
CI	Confidence interval		
c-Kit	Hepatocyte growth factor		
EBRT	External beam radiation therapy		
EGF	Epidermal growth factor		
ERK	Extracellular signal- regulated kinase		
ERs	Estrogen-responsive elements		
ESR2	Estrogen Receptor 2 gene		
FGFR	Fibroblast growth factor receptor		
GDNF	Glial-derived neurotrophic factor		
Gli2	Hypoxia-inducible factor-1		
MEN 2	Multiple endocrine neoplasia type 2		
MEN 2A	Multiple endocrine neoplasia type 2 A		
MEN 2B	Multiple endocrine neoplasia type 2 B		
miRNA	Micro Ribonucleic acid		
MTC	Medullary thyroid carcinoma		
mTOR	Mammalian target of rapamycin		
NFkB	Nuclear factor kB		
NGS	Next-generation sequencing		
ORR	Objective response rate		
PDGFRa	Platelet-derived growth factor receptor α		
PFS	Progression-free survival		
PI3K	Phosphoinositide 3-kinase		
RET	REarranged during Transfection		
RNA	Ribonucleic acid		
SHh	Sonic hedgehog		
Smo	Smoothened		
sMTC	Sporadic medullary thyroid carcinoma		
TKIs	Tyrosine kinase inhibitors		

UTR	Untranslated region
VEGF	Vascular endothelial growth factor

VEGFR Vascular endothelial growth factor receptor

SUMÁRIO

RESUMO10
ABSTRACT12
PARTE I - ADVANCES AND CONTROVERSIES IN THE MANAGEMENT OF MEDULLARY THYROID CARCINOMA14
PARTE II - ROLE OF ANTIGEN CARBOHYDRATE 19.9 AS A MARKER OF AGGRESSIVENESS IN THYROID MEDULLARY CARCINOMA
CONCLUSÃO

RESUMO

O carcinoma medular da tireoide (CMT) é um tumor maligno raro originário de células C parafoliculares da tireoide e corresponde a 4% das neoplasias malignas dessa glândula. O CMT apresenta-se como um tumor esporádico (75-80%) ou na forma hereditária (20-25%). O único tratamento curativo disponível no momento para o CMT é cirúrgico. No entanto, isso só é possível em casos em que o diagnóstico é realizado precocemente e a doença encontra-se restrita a glândula. Nos pacientes com doença avançada, onde as opções terapêuticas tradicionais como quimioterapia e radioterapia não são efetivas, os inibidores tirosino-quinase tem demonstrado eficácia na sobrevida livre de progessão da doença. Níveis de calcitonina sérica, um biomarcador específico para céluas C tireoideanas, e o antígeno-carcinoembrionário (CEA) são amplamente utilizados como marcadores no diagnóstico e seguimento dos pacientes com CMT. No entanto, estudos recentes têm indicado que níveis séricos elevados do antígeno carboidrato 19.9 (CA19.9), marcador tumoral bem estabelecido no em neoplasias pancreáticas, como um potencial marcador de agressividade e mortalidade em indivíduos com CMT avançado.

O objetivo desse trabalho foi avaliar o papel do CA19.9 como marcador de agressividade tumoral em pacientes com CMT.

Amostras tumorais de pacientes com CMT atendidos no Serviço de Endocrinologia do HCPA foram avaliados para expressão do CA19.9 por imunohistoquimica, através de anticorpo especifico. Para estudar a hipótese de os níveis de CA19.9 observados em pacientes com CMT estarem associados à desdiferenciação das células C, também avaliamos a expressão tecidual de CD133, um marcador para a identificação de células-tronco cancerígenas (CSC). A leitura das lâminas foi realizada por patologista, e quantificação da expressão foi inicialmente realizada pelo método de h-score. Adicionalmente as amostras foram classificadas de acordo com o padrão de expressão observado: células individuais, focos ou difuso.

Setenta pacientes com CMT foram incluídos no estudo, 57,1% apresentavam a forma hereditária e 42,9% a forma esporádica. A idade média ao diagnóstico foi 36.1 (±16.3) anos e 58,6% foram do sexo feminino. A mediana dos níveis de calcitonina e CEA foram de 536pg/ml (49,35-1300,5) e 21,3ng/ml (3,6-52,6), respectivamente. Aproximadamente 53% dos pacientes apresentavam metástases locais e 20% à distância ao diagnóstico. Das 64 amostras de tumor primário disponíveis para analise, 56 (87,5%) apresentaram expressão do CA19.9, com mediana de h-score 14 (2-30). De forma semelhante, o CD133 estava expresso em 90.5% das amostras de tumor primário, no entanto não se observou nenhuma correlação entre os dois marcadores estudados (r=-0.09; P=0.74). Não foram observadas diferenças na expressão de CA19.9 sobre idade, sexo, níveis

séricos calcitonina ou CEA (P>0,05). Curiosamente amostras de CMT hereditário tinham maior expressão de CA19.9 que amostras de CMT esporádico. Observamos três padrões de expressão distintos para o CA19.9: células individuais, focal e difuso. A maioria das amostras (64,3%) apresentaram o padrão de expressão focal. O padrão de células individuais foi observado em 17 (30,3%) das amostras e o padrão difuso em 3 (5,4%). As formas esporádica e hereditária da doença apresentaram diferentes padrões de expressão. De forma interessante, o CMT esporádico mostrouse associado ao padrão de células individuais (70,6%), enquanto a forma hereditária foi associada ao padrão focal de expressão (63,9%) (P=0,04). Adicionalmente, o padrão de células individuais foi associado a metástases local (P=0,055) enquanto que o padrão difuso, a metástases à distância (P=0,032).

Nossos resultados demonstram expressão do CA19.9 na maioria das amostras de CMT. Diferenças nos níveis de expressão do CA19.9 não foram associadas às características clínicas ou oncológicas, sendo no entanto significativamente mais elevados em amostras de CMT hereditário. Três padrões de expressão distintos foram observados, sendo que o padrão difuso foi associado à presença de metástases à distância ao diagnóstico. Em conclusão, o CA19.9 é amplamente expresso no CMT e apresenta características distintas de outros marcadores atualmente utilizados. Estudos adicionais podem definir o papel desse marcador no manejo de pacientes de CMT.

ABSTRACT

Medullary thyroid carcinoma (MTC) is a rare malignant tumor originating from parafollicular C-cell of the thyroid and corresponds to 4% of malignant neoplasms of this gland. MTC presents as a sporadic tumor (75-80%) or in hereditary form (20-25%). The only curative treatment currently available for MTC is surgical. However, this is only possible in cases of early diagnosis and the disease is restricted to the gland. In patients with advanced disease, where traditional therapeutic options such as chemotherapy and radiotherapy are not effective, tyrosine kinase inhibitors have demonstrated efficacy in disease-free survival. Levels of serum calcitonin, a specific biomarker for thyroid C-cells, and carcinoembryonic antigen (CEA) are widely used as markers in the diagnosis and follow-up of patients with MTC. However, recent studies have indicated that elevated serum levels of carbohydrate antigen 19.9 (CA19.9), a well established tumor marker in pancreatic neoplasms, are a potential marker of aggression and mortality in individuals with advanced MTC.

The objective of this study was to evaluate the role of CA19.9 as a marker of tumor aggressiveness in patients with MTC.

Tumor samples from MTC patients treated at the HCPA Endocrinology Service were evaluated for expression of CA19.9 by immunohistochemistry using a specific antibody. To study the hypothesis that CA19.9 levels observed in patients with MTC are associated with C-cell dedifferentiation, we also assessed the tissue expression of CD133, a marker for the identification of cancer stem cells (CSC). The reading of the slides was performed by a pathologist, and quantification of the expression was initially performed by the h-score method. Additionally, the samples were classified according to the observed expression pattern: individual cells, focal or diffuse.

Seventy patients with MTC were included in the study, 57.1% presented the hereditary form and 42.9% presented sporadic form. The mean age at diagnosis was $36.1 (\pm 16.3)$ years and 58.6%were female. The median levels of calcitonin and CEA were 536pg/ml (49.35-1300.5) and 21.3ng/ml (3.6-52.6), respectively. Approximately 53% of the patients had local metastases and 20% at a distance at diagnosis. Of the 64 primary tumor samples available for analysis, 56 (87.5%)presented CA19.9 expression, with median h-score 14 (2-30). Similarly, CD133 was expressed in 90.5% of the primary tumor samples. However, no correlation was observed between the two markers studied (r=-0.09; P=0.74). No differences in CA19.9 expression were observed on age, sex, serum calcitonin or CEA levels (P>0.05). Curiously, samples of hereditary MTC had higher CA19.9 expression than sporadic MTC samples. We observed three distinct expression patterns for CA19.9: individual cells, focal and diffuse. Most of the samples (64.3%) had the focal expression pattern. The individual cell pattern was observed in 17 (30.3%) of the samples and the diffuse pattern in 3 (5.4%). The sporadic and hereditary forms of the disease presented different patterns of expression. Interestingly, sporadic CMT was associated with the individual cell pattern (70.6%), while the hereditary form was associated with the focal expression pattern (63.9%) (P=0.04). In addition, the individual cell pattern was associated with local metastases (P=0.055) while the diffuse pattern, with distant metastases (P=0.032).

Our results demonstrate expression of CA19.9 in the majority of MTC samples. Differences in CA19.9 expression levels were not associated with clinical or oncological features disease but it were significantly higher in hereditary MTC samples. Three distinct expression patterns were observed, and the diffuse pattern was associated with the presence of distant metastases at diagnosis. In conclusion, CA19.9 is widely expressed in MTC and presents distinct characteristics of other markers currently used. Additional studies may define the role of this marker in the management of MTC patients.

Parte I

ADVANCES AND CONTROVERSIES IN THE MANAGEMENT OF MEDULLARY THYROID CARCINOMA

Artigo publicado no Current Opinion Oncology 2017, 29:25–32.

Advances and controversies in the management of medullary

thyroid carcinoma

Ana Luiza Maia, Simone Magagnin Wajner e Carla Vaz Ferreira Vargas

Thyroid Section, Endocrine Division, Hospital de Clínicas de Porto Alegre, Universidade Federal do Rio Grande do Sul, Rua Ramiro Barcelos 2350, 90035-003 Porto Alegre, Rio Grande do Sul, Brazil;

Corresponding author: Ana Luiza Maia, M.D., Ph.D.

Serviço de Endocrinologia

Hospital de Clínicas de Porto Alegre

Rua Ramiro Barcelos 2350

90035 –003 Porto Alegre, RS, Brazil

Phone: 55-51-33310207

E-mail: almaia@ufrgs.br

Purpose of review

Medullary thyroid carcinoma (MTC) comprises approximately 4% of all malignant thyroid neoplasias. While the majority of patients have good prognosis, a subgroup will have progressive disease and require systemic therapy. Here, we focus on the current MTC therapeutic approach and discuss the advantages and disadvantages of molecular targeted therapies based on data reported so far.

Recent findings

Targeted molecular therapies that inhibit RET and other tyrosine-kinase receptors involved in angiogenesis have showed improvement in progression-free survival in patients with advanced MTC. Two drugs, vandetanib and cabozantinib, were approved and several others demonstrated variable efficacy in progressive or symptomatic MTC. No compound has been shown to produce improve survival. Although no definitive recommendation can be currently drawn, cumulative data indicate that the tumor mutational profile may refine the use of targeted therapy in MTC.

Summary

Tyrosine-kinase inhibitors represent an effective therapeutic approach in progressive MTC. Nevertheless, it is not clear which patients will benefit most, and the decision regarding when and how to initiate tyrosine-kinase inhibitor therapy should be based on the medical history and tumor behavior. Hopefully, in the near future, molecular testing of MTC can be used to determine the best molecular target therapeutic.

Keywords: medullary thyroid carcinoma, RET proto-oncogene, tyrosine-kinase inhibitors

Introduction

Medullary thyroid carcinoma (MTC) is a rare type of tumor that originates from the parafollicular C-cells and accounts for 3–4% of all malignant thyroid neoplasias. Calcitonin, the main secretory product of MTC, is a specific and highly sensitive biomarker of C-cell disease. Carcinoembryonic antigen (CEA) is also produced by neoplastic C cells. These molecules are widely used as prognostic markers during follow-up in MTC patient. The reported 10-year mortality rate for MTC varies from 13.5% to 38%, accounting for approximately 15% of all thyroid cancer-related deaths[1,2].

MTC presents as sporadic (75–80%) or inherited tumors (20–25%). Hereditary MTC is part of an autosomal dominant disorder known as multiple endocrine neoplasia type 2 (MEN2). The most common form of this syndrome is MEN2A, characterized by MTC, pheochromocytoma, and/or hyperparathyroidism, whereas MEN2B includes MTC, pheochromocytoma, ganglioneuromatosis and marfanoid habitus. MEN2A is rarely associated with cutaneous lichen amyloidosis or Hirschsprung's disease. Germline activating mutations in the RET proto-oncogene are responsible for hereditary MTC. The majority of MEN2A kindred have point mutations in the RET extracellular domain (exon 10 and 11) and less commonly in exons 5, 8, 13, 14, and 15. Approximately 95% of the MEN2B cases occur through the specific M918T mutation[3-5].

The molecular mechanisms involved in sporadic MTC (sMTC) have not yet been clarified. Somatic RET or RAS mutations seem to represent alternative genetic events in sMTC tumorigenesis. Somatic RET M918T mutation occurs in approximately 23–66% of the cases. Mutations in codons 618, 603, 634, 768, 804, and 883 and a partial deletion of the RET gene have been described in a few tumors[4-6]. However, the mutations are not uniform among the various tumor cell subpopulations, suggesting that sMTC might be of polyclonal origin or that these mutations are not the initial events of MTC tumorigenesis[7].

RET polymorphisms have been associated with susceptibility to the development or progression of MTC[8,9]. The presence of multiple RET variants (G691S, L769L, S836S, or S904S) seems to increase the risk[10]. Nevertheless, the mechanism by which these variants modulate the MTC pathogenesis is still unclear. Recently, linkage disequilibrium between RET S836S and 3'UTR variants was demonstrated. The RET mRNA sequence carrying the S836S/3'UTR haplotype had higher structural and thermodynamic stability, suggesting a functional involvement of the 3'UTR variant allele in the posttranscriptional control of RET transcripts[11].

RAS mutations, mainly H- and K-subtypes have been described in RET-negative sMTC. The prevalence of RAS mutations varies between 0–41.2 and 0–40.9% for HRAS and KRAS, respectively, and between 0–1.8% for NRAS, depending on the reported series[12]. Remarkably, approximately 40–60% of sMTC cases are still negative for all known genetic abnormalities[13]. Recent studies using next-generation sequencing (NGS) have involved a comprehensive search for new genes involved in the MTC pathogenesis. However, to date, no new genes have been identified[14,15].

Prognostic Markers in MTC

The likelihood of attaining cure for MTC depends on the tumor stage at diagnosis. The main factors associated with poor prognosis include older age, tumor size, local and distant metastases, somatic M918T mutation, and the calcitonin and CEA doubling-times[16].

The calcitonin and CEA levels in persistent disease might remain steadily high for years or might exhibit rapid increases. Thus, serial calcitonin and CEA measurements allow a more accurate assessment of disease progression. The calcitonin doubling-time correlates with the survival and tumor recurrence rates. The 5- and 10-year survival rates are 25% and 8%, respectively, when the doubling-time is <6 months, and 92% and 37%, respectively, when the doubling-time ranges from 6 months to 2 years. The calcitonin doubling-times display a better

performance as a predictor of survival, whereas the CEA doubling-times had a greater impact on prognosis[16].

Higher levels of the carbohydrate antigen (CA19.9), classically used as a marker for pancreatic neoplasms, have been reported in patients with very aggressive MTC disease, low calcitonin levels and increased CEA levels[17,18]. Elisei et al. (2015) recently evaluated the serum CA19.9 levels in patients with advanced structural recurrent/persistent MTC. In the group of patients with high CA19.9 levels, 68.7% died from the disease, contrasting with only 23.8% in the group of patients with normal CA19.9 levels (P<0.001)[19]. CA19.9 was also associated with advanced disease stages in a recent small pilot study[20]. All specimens from patients with stage IV disease were positive for CA19.9 compared to only 40% of stage I-III cases (P=0.03).

Signaling Pathways of Medullary Thyroid Carcinoma

The RET encodes a transmembrane receptor, and activating mutations promote continuous autophosphorylation of tyrosine-kinase residues, thus triggering signaling pathways responsible for cell survival, differentiation and proliferation. Four glial-derived neurotrophic factor (GDNF) family ligands, bind RET with one of four glycosylphosphatidylinositol-anchored co-receptors. RET mutations lead to the activation of major intracellular oncogenic pathways, including RAS/ERK, PI3K/AKT, nuclear factor kB (NFkB) and JUN kinase pathways[21].

Although the inhibition of the RET is actually one of the most studied, other signal transduction pathways have been recognized to contribute to MTC pathogenesis and may constitute attractive therapeutic targets. The mammalian target of the rapamycin (mTOR) pathway is activated in hereditary and sMTC through RET mutations. Functional studies indicated a crosstalk between miR-183, mTOR and RET, leading to activation of

RAS/MAPKK/ERK and the phosphoinositide 3-kinase (PI3K)/AKT/mTOR pathways that control cell proliferation and invasion[22].

Recent experimental data supports a crosstalk between RET and hypoxia-inducible factor-1 (HIF) in MTC, leading to the activation of hypoxia-responsive genes. Indeed, the expression pattern of carbonic anhydrase IX, a direct HIF target implicated in tumor progression, suggested contribution of both hypoxic and oncogenic signaling in MTC[23]. Sonic Hedgehog (SHh) pathway has also been evaluated in TT/MZ-CRC-1 cell lines. Interestingly, SHh activation increased the expression of Smoothened (Smo) and Gli2, key signaling components. Conversely, inhibition of the SHh pathway decreased expression of these genes, leading to decreases in cellular growth and increased apoptosis [24].

Although not fully understood, a tumor loss of ER (heterodimers that bind DNA-specific estrogen-responsive elements) function was described in MTC cell lines, resulting in an ERαdriven ESR2 c.948delT frame shift mutation. ESR2 (Estrogen Receptor 2) inhibits cell proliferation in vitro and can lead to RET upregulation and increased cell proliferation[25]. Dysregulation in miRNA expression has also been implicated in the pathogenesis of MTC[12].

Update of Current Surgical Therapeutic Strategies

Total thyroidectomy is the only curative MTC treatment. Patients without evidence of lymph node or distant metastases should undergo a total thyroidectomy and central lymph node dissection[5,26]. Prophylactic dissection of the lateral compartments might be considered when the tumor is > 1 cm, if metastases are found in the central compartment, or with elevated calcitonin levels[27]. Recently, Tuttle and Ganly[28] proposed a novel dynamic risk stratification of postoperative MTC. The 5- and 10-year recurrence rates vary from <1–8.5% in patients who achieve an excellent response, defined as undetectable calcitonin levels after surgery.

Patients with persistent or recurrent MTC localized to the neck are candidates for repeat neck operations. However, in the presence of extensive regional or metastatic disease, extensive surgery is not associated with a higher cure rate, and less aggressive procedures should be considered[5,21].

As a rule, the surgical approach should be implemented at referral centers with large volume of thyroid surgeries.

General therapeutic approach in metastatic MTC

Several patients with distant metastases have an indolent course that may not require treatment for years. Chemotherapy and external beam radiation therapy for cervical recurrent or distant disease have limited response rates[5,26]. Localized therapy with external beam radiation (EBRT) and/or antiresorptive agents should be considered to palliate painful bone metastases or to prevent other skeletal-related events[29,30]. Embolization or cryoablation of liver metastatic disease may be of benefit in selected cases to decrease tumor burden, pain or refractory diarrhea[31]. Interestingly, MTC-related Cushing syndrome, a rare condition observed in MTC patients, has been successful controlled using vandetanib or sorafenib treatment[32,33].

Systemic Therapy for Advanced MTC: Tyrosine kinase inhibitors

Uncontrolled tyrosine-kinase receptor activation is one of the main mechanisms of cancer development and progression. The role of RET tyrosine-kinase receptor is well-documented in MTC pathogenesis. Vascular endothelial growth factor (VEGF), and hepatocyte growth factor (c-MET), as well as their tyrosine-kinase receptors, are overexpressed in MTCs and play an important role in the pathogenesis, progression, and disease recurrence[34,35]. Thus, the identification of compounds that inhibit the catalytic activity of tyrosine-kinase receptors has opened up an era of targeted MTC therapy. Tyrosine-kinase inhibitors (TKIs) are

orally administered agents that compete with adenosine-triphosphate for its binding site, leading to inhibition of phosphorylation of the proteins involved in signal transduction.

Several TKIs, such as motesanib[36], sorafenib[37,38], sunitinib[39], axitinib[40] and imatinib[41], have been studied in MTC. Overall, the response rate is ~30%, whereas stable disease is the most commonly achieved outcome. Two TKIs have been approved to treat advanced MTC. The first approved compound, vandetanib, selectively targets the RET, VEGF, and the epidermal growth factor (EGF) receptors[42]. The efficacy of vandetanib was evaluated in 331 individuals with metastatic MTC who were randomized to receive vandetanib (300 mg) or a placebo[43]. The results showed a significant increase in progression free survival (PFS) in the vandetanib-treated group (30.2 vs. 19.2 months; hazard risk (HR)=0.46, 95% confidence interval (CI)=0.31–0.69). Vandetanib has also been successfully used in children with MEN2B[44]. The second compound, cabozantinib, is a c-MET, VEGFR2, and RET multikinase inhibitor. A randomized study of 330 individuals with documented MTC progression found a significant increase in PFS in the cabozantinib-treated group (11.2 vs. 4.0 months; HR=0.28, 95% CI=0.19-0.40, p <0.0001)[45]. The effect of vandetanib or cabozantinib on the survival rate of MTC patients remains unknown, but interim analyses of the overall survival (OS) did not show a difference between the two drug-treated and placebo groups[43,45].

More recently, lenvatinib, a multi-targeted TKI of the VEGFRs 1, 2, and 3, FGFRs 1- 4, PDGFRα, RET, and KIT signaling networks, was evaluated in a phase 2 trial. Fifty-nine patients with unresectable progressive MTC were included. The disease-control rate was 80% (95% CI: 67–89%), the highest reported to date. Of interest, the objective response rate (ORR) was similar between patients with (35%) or without (36%) prior anti-VEGFR therapy, confirming the lack of cross resistance between TKIs in patients with prior VEGFR-targeted treatment. The 6-month PFS rate was 67% (95% CI: 52–78%) and the 12-month PFS rate was 46% (95% CI: 31–

60%). In this study, tumor response did not correlate with RET mutation status[46]. The results of TKI trials are summarized in Table 1.

A limitation of TKI therapy is the development of an escape mechanism, allowing the tumor start to grow again after a variable period of treatment. This phenomenon is independent of the type of TKI used or tumor treated[47]. In such cases, a second TKI might be considered.

Tumor mutational profile and response to TKI therapy

In vitro studies have shown specific effects of TKIs on cell proliferation according to the different RET mutations; cabozantinib was the most potent inhibitor in 634 codon mutations, and vandetanib was the most effective in cells harboring M918T mutations. Most interestingly, no compound displayed superiority for all of the cell lines tested, indicating that mutation-specific therapies could be beneficial in treating MTC[48].

In a phase 3 trial, MTC patients harboring somatic RET M918T mutations exhibited a better response rate to vandetanib compared with mutation-negative patients (54.5 vs. 30.9%). However, data was inconclusive due to the sample [43]. Interestingly, overexpression of miR-375 followed by SEC23A downregulation synergistically increased the sensitivity of transfected MTC cells to vandetanib, resulting in both a decrease in cell proliferation and augmented apoptosis. These findings raise the question whether the miR-375 and SEC23A expression levels may be used as indicator of eligibility for vandetanib use. [49]. The clinical relevance of identification of cooperating oncogenic driver alterations was recently illustrated. A patient harboring RET M918T mutation developed resistance to vandetanib. Everolimus (mTOR inhibitor), which alone has limited activity against MTC, was added to vandetanib treatment and a 25% reduction has occurred [50]. Of note, preclinical studies have indicated that RET codon 804 mutations induce resistance to vandetanib[51].

A recent phase 3 trial evaluated the influence of RET and RAS (HRAS, KRAS, and NRAS) mutations on cabozantinib efficacy. The median PFS for the RET mutation-positive population was 60 weeks with cabozantinib and 20 weeks with the placebo (HR, 0.23; 95% Cl, 0.14–0.38; P<.0001). Patients without RET mutation had a median PFS of 25 weeks with cabozantinib and 23 weeks with the placebo (HR, 0.53; 95% Cl, 0.19-1.50). The best PFS benefit seems to occur in the RET M918T subgroup (PFS values of 61 weeks against 17 weeks with the placebo, HR, 0.15; 95% Cl, 0.08-0.28; P<0001). Patients with RAS mutation had a median PFS of 47 weeks versus 8 weeks with placebo (HR, 0.15; 95% Cl, 0.02-1.10). These data suggest that cabozantinib provides the best clinical benefit to patients with MTC who have RET M918T or RAS mutations[52]. Cabozantinib induces the HIF pathway in hypoxic MTC cells, which may contribute to drug-resistance by increasing the expression of the downstream factors[53].

Safety and tolerability of tyrosine-kinase inhibitor therapy

The vast majority of TKI-related adverse events (AEs) are common to the different drugs. The most common AEs associated with TKIs are diarrhea, rash, fatigue, and nausea. Hypothyroidism is also a frequent TKI side effect and increases in levothyroxine dose are often required. As a rule, these effects are tolerable (G1-G2), and the majority of AEs are managed with symptom-related treatment[54]. However, in 5–10% of cases AEs are severe or life threatening (G3–G4) and may require dose reduction, interruption, or discontinuation (Table 1). Of note, recent studies on the use of vandetanib and sorafenib to MTC treatment outside a trial observed a similar profile of AEs[38,55]. Although rare, TKI-related serious AEs leading to death have also been reported[36-41,43,45,46,56]. Interestingly, TKI toxicities have be proposed as a surrogate marker of the drug response[57].

Selecting patient and tyrosine-kinase Inhibitor

As a function of their chronic use and side effect profiles, caution is mandatory when identifying patients who might benefit from systemic TKI therapy. The criteria for initiating therapy include tumor burden and the rate of disease progression using sequential imaging and tumor markers (calcitonin and CEA doubling-times), tumor involvement that threatens vital structures that cannot be managed with localized therapy or symptomatic disease[58]. To date, it is not entirely clear which patients will benefit most from TKI therapy. To optimize therapeutic benefit, clinicians should select treatment based on patient's medical history, adverse-event tolerance, and risk factors (Table 2). If a patient is not a good candidate for vandetanib or cabozantinib, a clinical trial or other commercially available TKIs may be considered.

Conclusions and future directions

Advanced TKI therapy has changed significantly the management of MTC in the last years. However, improvement in PFS suggests potential significant clinical benefit but, to date, no compound has been shown to improve OS. Toxicities of these compounds are common and clinicians must be familiar with drug-related side effects. The low rate of partial response, absence of complete responses and the eventual tumor progression points to the need to develop of either more effective TKI or to identify synergistic combinations of therapeutic targets. Based on cumulative knowledge of TKI-associated signaling pathways, one can anticipate that a comprehensive genomic profiling of genetic alterations in MTC specimens may refine the use of these compounds.

Key Points

- Tyrosine kinase target therapy has changed the management of MTC over the last years.
- Two compounds, vandetanib and cabozantinib, has been approved as first-line treatment for metastatic MTC but several others TKIs have demonstrated variable efficacy on disease control.
- Recent experimental and clinical data indicate that the assessment of the tumor mutation status may be useful on planning the therapeutic strategies.
- To date, it is not entirely clear who will benefit most from systemic therapy, and patients should be selected taken into account the disease progression and tumor characteristics, as well as adverse-event tolerance, and risk factors.
- The use of comprehensive genomic profiling of genetic alterations to identify the oncogenic drivers involved in MTC pathogenesis will, hopefully, refine the targeted therapy in near future.

Financial Support and Sponsorship

This work was supported by grants from Coordenação de Aperfeiçoamento de Pessoal de Nível Superior (CAPES), Conselho Nacional de Desenvolvimento Científico e Tecnológico (CNPq), Fundação de Amparo à Pesquisa do Estado do Rio Grande do Sul (FAPERGS) and Fundo de Incentivo a Pesquisa e Eventos do Hospital de Clinicas de Porto Alegre.

Conflicts of interest

ALM has served as advisor/speaker for AstraZeneca and Sanofi-Genzyme within the past 2 years. ALM and CVFV have served as principal investigator and coordinator, respectively, in multicenter studies for AstraZeneca within the past 2 years. SMW has nothing to disclosure.

Table 1. Tyrosine kinase inhibitors and results of clinical trials with in thyroid cancer patients.

Investigational Drugs	Molecular Targets	Partial response / Stable disease (%)		Serious Adverse Events (Grade ≥ 3)	References
Phase I and II clinical t	rials				
Motesanib	VEGFR-1-3, c-Kit, RET, PDGFR	2 / 48		Diarrhea (13%), fatigue (8%), hypertension (10%)	[36]
Sorafenib	VEGFR-2-3, c-Kit, RET	6 / 50		Diarrhea (10%), hand-foot-skin reactions (14%), hypertension (10%), neurologic infection (10%)	[37,38]
Sunitinib	VEGFR-1-3, RET, c-Kit	28 / 46		Fatigue (11%), diarrhea (17%), hand/foot syndrome (17%), cytopenias (46%)	[39]
Axitinib	VEGFR-1-3, c-Kit	18 / 2	27	Hypertension (12%)	[40]
Imatinib	RET, c-Kit, PDGFR	0 / 2	7	Hypothyroidism, rash, malaise, laryngeal mucosal swelling	[41]
Lenvatinib	VEGFR-1-3, FGFRs 1- 4, PDGFRα, RET,c- KIT, SCFR	50 / 4	13	Weight loss (12%), hypertension (10%), proteinuria (10%), diarrhea (10%), fatigue (9%), dehydration (9%)	[46]
Drugs approved	Molecular Targets	PFS drug vs. Placebo (months)	Hazard Ratio	Serious Adverse Events (Grade ≥ 3)	References
Phase III					
Clinicaltrials					
Vandetanib	VEGFR-1-3, RET, EGFR	30.5 <i>vs</i> . 19.3	0.46	Diarrhea (11%), hypertension (9%), ECG QT prolonged (8%)	[43]
Cabozantinib	VEGFR-2, RET, c-MET	11.2 vs. 4.0	0.28	Diarrhea (15,9%), hand/foot syndrome (12,6%), fatigue (9,3%)	[45]

Table 2. Clinical and laboratorial data that may favor a particular tyrosine-kinase inhibitor as first-choice therapy for MTC

	Drug	Rationale
Medical History/ comorbities	_	
Long QT syndrome / arrhythmias or heart conduction defects	Cabozantinib	Vandetanib carries a higher risk for prolongation of the QT interval [43]
Hemorrhage Peptic ulcer disease Diverticulitis	Vandetanib Vandetanib Vandetanib	Carbozantinib should be avoided due to higher risk of perforation or fistula [59]
Laboratorial findings		
Hypocalcemia Hypokalemia Hypomagnesemia	Cabozantinib Cabozantinib Cabozantinib	These electrolyte abnormalities can augment the risk for vandetanib- associated arrhythmias or heart conduction defects [59]
Patient characteristics		
Low body mass index	Vandetanib	Vandetanib administration restore muscle and adipose tissues [60]
No willing/able to protect from sum exposure	Cabozantinib	Photosensitivity is a common adverse effect of vandetanib [43]
Jobs or hobbies with the use of hands (musicians) or foots (athletes)	Vandetanib	Hand/foot syndrome is a relative common side effect of cabozantinib [45]
Medication review		
Drugs causing QT prolongation	Cabozantinib	Vandetanib carries a high risk for prolongation of the QT interval and arrhythmias [43]
CYP3A4 inhibitor	Vandetanib	Concomitant use of CYP3A4 inhibitor drugs may increase serum concentration of cabozantinib [59]
CYP3A4 inducer	Cabozantinib	Concomitant use of CYP3A4 inducers may decrease serum concentration of vandetanib [59]
Tumoral characteristics		
Invasion of trachea, esophagus, or major blood vessels	Vandetanib	Carbozantinib carries a higher risk of perforation or fistula [45]
Rapid tumor progression that threatens vital structures	Cabozantinib	Cabozantinib is the only drug tested in patients with progressive MTC [45]
Mutation profile		
804 codon mutations	Cabozantinib	Pre-clinical studies have shown resistance to vandetanib[51]

References and Recommended Literature

- 1. Davies L, Welch HG Increasing incidence of thyroid cancer in the United States, 1973-2002. JAMA (2006) 295: 2164-2167.
- Modigliani E, Cohen R, Campos JM, et al. Prognostic factors for survival and for biochemical cure in medullary thyroid carcinoma: results in 899 patients. The GETC Study Group. Groupe d'etude des tumeurs a calcitonine. Clin Endocrinol (Oxf) (1998) 48: 265-273.
- 3. Ferreira CV, Siqueira DR, Ceolin L, Maia AL Advanced medullary thyroid cancer: pathophysiology and management. Cancer Manag Res (2013) 5: 57-66.
- 4. Scapineli JO, Ceolin L, Punales MK, Dora JM, Maia AL MEN 2A-related cutaneous lichen amyloidosis: report of three kindred and systematic literature review of clinical, biochemical and molecular characteristics. Fam Cancer (2016).
- 5. Wells SA, Jr., Asa SL, Dralle H, et al. Revised American Thyroid Association guidelines for the management of medullary thyroid carcinoma. Thyroid (2015) 25: 567-610.
- 6. Romei C, Ciampi R, Elisei R A comprehensive overview of the role of the RET proto-oncogene in thyroid carcinoma. Nat Rev Endocrinol (2016) 12: 192-202.
- 7. Eng C, Mulligan LM, Healey CS, et al. Heterogeneous mutation of the RET proto-oncogene in subpopulations of medullary thyroid carcinoma. Cancer Res (1996) 56: 2167-2170.
- 8. Ceolin L, Siqueira DR, Romitti M, Ferreira CV, Maia AL Molecular basis of medullary thyroid carcinoma: the role of RET polymorphisms. Int J Mol Sci (2012) 13: 221-239.
- 9. Figlioli G, Landi S, Romei C, Elisei R, Gemignani F Medullary thyroid carcinoma (MTC) and RET proto-oncogene: mutation spectrum in the familial cases and a meta-analysis of studies on the sporadic form. Mutat Res (2013) 752: 36-44.
- Ceolin L, Siqueira DR, Ferreira CV, et al. Additive effect of RET polymorphisms on sporadic medullary thyroid carcinoma susceptibility and tumor aggressiveness. Eur J Endocrinol (2012) 166: 847-854.
- Ceolin L, Romitti M, Siqueira DR, et al. Effect of 3'UTR RET Variants on RET mRNA Secondary Structure and Disease Presentation in Medullary Thyroid Carcinoma. PLoS One (2016) 11: e0147840.
- 12. Moura MM, Cavaco BM, Leite V RAS proto-oncogene in medullary thyroid carcinoma. Endocr Relat Cancer (2015) 22: R235-252.
- This article provides a comprehensive review of the studies published in the literature concerning the prevalence of RAS point mutations in MTC.Other molecular alterations beyond RET mutations in MTC is also addressed.
- 13. Giordano TJ, Beaudenon-Huibregtse S, Shinde R, et al. Molecular testing for oncogenic gene mutations in thyroid lesions: a case-control validation study in 413 postsurgical specimens. Hum Pathol (2014) 45: 1339-1347.
- 14. Simbolo M, Mian C, Barollo S, et al. High-throughput mutation profiling improves diagnostic stratification of sporadic medullary thyroid carcinomas. Virchows Arch (2014) 465: 73-78.
- 15. Wei S, LiVolsi VA, Montone KT, Morrissette JJ, Baloch ZW Detection of Molecular Alterations in Medullary Thyroid Carcinoma Using Next-Generation Sequencing: an Institutional Experience. Endocr Pathol (2016).
- 16. Meijer JA, le Cessie S, van den Hout WB, et al. Calcitonin and carcinoembryonic antigen doubling times as prognostic factors in medullary thyroid carcinoma: a structured meta-analysis. Clin Endocrinol (Oxf) (2010) 72: 534-542.
- 17. Elisei R, Lorusso L, Romei C, et al. Medullary thyroid cancer secreting carbohydrate antigen 19-9 (Ca 19-9): a fatal case report. J Clin Endocrinol Metab (2013) 98: 3550-3554.
- 18. Milman S, Whitney KD, Fleischer N Metastatic medullary thyroid cancer presenting with elevated levels of CA 19-9 and CA 125. Thyroid (2011) 21: 913-916.

- 19. Elisei R, Lorusso L, Piaggi P, et al. Elevated level of serum carbohydrate antigen 19.9 as predictor of mortality in patients with advanced medullary thyroid cancer. Eur J Endocrinol (2015) 173: 297-304.
- 20. Milman S, Arnold JL, Price M, et al. Medullary Thyroid Cancer That Stains Negative for Ca 19-9 Has Decreased Metastatic Potential. Endocr Pract (2015) 21: 590-594.
- 21. Mulligan LM RET revisited: expanding the oncogenic portfolio. Nat Rev Cancer (2014) 14: 173-186.
- 22. Lyra J, Vinagre J, Batista R, et al. mTOR activation in medullary thyroid carcinoma with RAS mutation. Eur J Endocrinol (2014) 171: 633-640.
- 23. Takacova M, Bullova P, Simko V, et al. Expression pattern of carbonic anhydrase IX in Medullary thyroid carcinoma supports a role for RET-mediated activation of the HIF pathway. Am J Pathol (2014) 184: 953-965.
- 24. Bohinc B, Michelotti G, Diehl AM Hedgehog signaling in human medullary thyroid carcinoma: a novel signaling pathway. Thyroid (2013) 23: 1119-1126.
- Smith J, Read ML, Hoffman J, et al. Germline ESR2 mutation predisposes to medullary thyroid carcinoma and causes up-regulation of RET expression. Hum Mol Genet (2016) 25: 1836-1845.
- 26. Maia AL, Siqueira DR, Kulcsar MA, et al. Diagnosis, treatment, and follow-up of medullary thyroid carcinoma: recommendations by the Thyroid Department of the Brazilian Society of Endocrinology and Metabolism. Arq Bras Endocrinol Metabol (2014) 58: 667-700.
- 27. Dralle H, Machens A Surgical management of the lateral neck compartment for metastatic thyroid cancer. Curr Opin Oncol (2013) 25: 20-26.
- 28. Tuttle RM, Ganly I Risk stratification in medullary thyroid cancer: moving beyond static anatomic staging. Oral Oncol (2013) 49: 695-701.
- 29. Beuselinck B, Wolter P, Karadimou A, et al. Concomitant oral tyrosine kinase inhibitors and bisphosphonates in advanced renal cell carcinoma with bone metastases. Br J Cancer (2012) 107: 1665-1671.
- 30. Farooki A, Leung V, Tala H, Tuttle RM Skeletal-related events due to bone metastases from differentiated thyroid cancer. J Clin Endocrinol Metab (2012) 97: 2433-2439.
- 31. Fromigue J, De Baere T, Baudin E, et al. Chemoembolization for liver metastases from medullary thyroid carcinoma. J Clin Endocrinol Metab (2006) 91: 2496-2499.
- 32. Barroso-Sousa R, Lerario AM, Evangelista J, et al. Complete resolution of hypercortisolism with sorafenib in a patient with advanced medullary thyroid carcinoma and ectopic ACTH (adrenocorticotropic hormone) syndrome. Thyroid (2014) 24: 1062-1066.
- Nella AA, Lodish MB, Fox E, et al. Vandetanib successfully controls medullary thyroid cancer-related Cushing syndrome in an adolescent patient. J Clin Endocrinol Metab (2014) 99: 3055-3059.
- 34. Capp C, Wajner SM, Siqueira DR, et al. Increased expression of vascular endothelial growth factor and its receptors, VEGFR-1 and VEGFR-2, in medullary thyroid carcinoma. Thyroid (2010) 20: 863-871.
- Papotti M, Olivero M, Volante M, et al. Expression of Hepatocyte Growth Factor (HGF) and its Receptor (MET) in Medullary Carcinoma of the Thyroid. Endocr Pathol (2000) 11: 19-30.
- 36. Schlumberger MJ, Elisei R, Bastholt L, et al. Phase II study of safety and efficacy of motesanib in patients with progressive or symptomatic, advanced or metastatic medullary thyroid cancer. J Clin Oncol (2009) 27: 3794-3801.
- 37. Lam ET, Ringel MD, Kloos RT, et al. Phase II clinical trial of sorafenib in metastatic medullary thyroid cancer. J Clin Oncol (2010) 28: 2323-2330.
- 38. de Castroneves LA, Negrao MV, de Freitas RM, et al. Sorafenib for the Treatment of Progressive Metastatic Medullary Thyroid Cancer: Efficacy and Safety Analysis. Thyroid (2016) 26: 414-419.

- 39. Carr LL, Mankoff DA, Goulart BH, et al. Phase II study of daily sunitinib in FDG-PET-positive, iodine-refractory differentiated thyroid cancer and metastatic medullary carcinoma of the thyroid with functional imaging correlation. Clin Cancer Res (2010) 16: 5260-5268.
- Cohen EE, Rosen LS, Vokes EE, et al. Axitinib is an active treatment for all histologic subtypes of advanced thyroid cancer: results from a phase II study. J Clin Oncol (2008) 26: 4708-4713.
- 41. de Groot JW, Zonnenberg BA, van Ufford-Mannesse PQ, et al. A phase II trial of imatinib therapy for metastatic medullary thyroid carcinoma. J Clin Endocrinol Metab (2007) 92: 3466-3469.
- Wedge SR, Ogilvie DJ, Dukes M, et al. ZD6474 inhibits vascular endothelial growth factor signaling, angiogenesis, and tumor growth following oral administration. Cancer Res (2002) 62: 4645-4655.
- 43. Wells SA, Jr., Robinson BG, Gagel RF, et al. Vandetanib in patients with locally advanced or metastatic medullary thyroid cancer: a randomized, double-blind phase III trial. J Clin Oncol (2012) 30: 134-141.
- 44. Fox E, Widemann BC, Chuk MK, et al. Vandetanib in children and adolescents with multiple endocrine neoplasia type 2B associated medullary thyroid carcinoma. Clin Cancer Res (2013) 19: 4239-4248.
- 45. Elisei R, Schlumberger MJ, Muller SP, et al. Cabozantinib in progressive medullary thyroid cancer. J Clin Oncol (2013) 31: 3639-3646.
- 46. Schlumberger M, Jarzab B, Cabanillas ME, et al. A Phase II Trial of the Multitargeted Tyrosine Kinase Inhibitor Lenvatinib (E7080) in Advanced Medullary Thyroid Cancer. Clin Cancer Res (2016) 22: 44-53.
- •• This phase 2 trial study demonstrated that Lenvatinib, a TKI already approved for the treatment of iodine-refractory differentiated thyroid cancer, is also highly effective against MTC.
- Arao T, Matsumoto K, Furuta K, et al. Acquired drug resistance to vascular endothelial growth factor receptor 2 tyrosine kinase inhibitor in human vascular endothelial cells. Anticancer Res (2011) 31: 2787-2796.
- Verbeek HH, Alves MM, de Groot JW, et al. The effects of four different tyrosine kinase inhibitors on medullary and papillary thyroid cancer cells. J Clin Endocrinol Metab (2011) 96: E991-995.
- 49. Lassalle S, Zangari J, Popa A, et al. MicroRNA-375/SEC23A as biomarkers of the in vitro efficacy of vandetanib. Oncotarget (2016).
- •• An interesting *in vitro study* which demonstrated that miR-375 overexpression is associated with decreased cell proliferation and synergistically increased sensitivity to vandetanib, a TKI approved for the first-line treatment of metastatic MTC.
- 50. Heilmann AM, Subbiah V, Wang K, et al. Comprehensive Genomic Profiling of Clinically Advanced Medullary Thyroid Carcinoma. Oncology (2016) 90: 339-346.
- This study used Hybrid-capture-based comprehensive genomic profiling to identify the full range of RET alterations in metastatic MTC and illustrates the clinical potential use of the knowledge of cooperating oncogenic driver alterations on therapeutic strategies.
- 51. Carlomagno F, Guida T, Anaganti S, et al. Disease associated mutations at valine 804 in the RET receptor tyrosine kinase confer resistance to selective kinase inhibitors. Oncogene (2004) 23: 6056-6063.
- 52. Sherman SI, Clary DO, Elisei R, et al. Correlative analyses of RET and RAS mutations in a phase 3 trial of cabozantinib in patients with progressive, metastatic medullary thyroid cancer. Cancer (2016).

••The results obtained in this phase 3 trial indicate that cabozantinib provides the greatest clinical benefit to MTC patients who have RET M918T or RAS mutations. Conversely, patients

lacking both RET and RAS mutations have no improvement in PFS. These findings may have important implications on planning MTC targeted therapy.

- 53. Lin H, Jiang X, Zhu H, et al. 2ME2 inhibits the activated hypoxia-inducible pathways by cabozantinib and enhances its efficacy against medullary thyroid carcinoma. Tumour Biol (2016) 37: 381-391.
- 54. Viola D, Valerio L, Molinaro E, et al. Treatment of advanced thyroid cancer with targeted therapies: ten years of experience. Endocr Relat Cancer (2016) 23: R185-205.
- This article is a comprehensive review of the accumulated experience with targeted thyroid cancer in the last decade.
- 55. Chougnet CN, Borget I, Leboulleux S, et al. Vandetanib for the treatment of advanced medullary thyroid cancer outside a clinical trial: results from a French cohort. Thyroid (2015) 25: 386-391.
- 56. Scheffel RS, Dora JM, Siqueira DR, et al. Toxic cardiomyopathy leading to fatal acute cardiac failure related to vandetanib: a case report with histopathological analysis. Eur J Endocrinol (2013) 168: K51-54.
- 57. Shah DR, Shah RR, Morganroth J Tyrosine kinase inhibitors: their on-target toxicities as potential indicators of efficacy. Drug Saf (2013) 36: 413-426.
- 58. Tuttle R, Haddad R, Ball D, al e NCCN clinical practice guidelines in oncology: thyroid carcinoma. Natl Compr Canc Netw (2014) 1.
- 59. Carhill AA, Cabanillas ME, Jimenez C, et al. The noninvestigational use of tyrosine kinase inhibitors in thyroid cancer: establishing a standard for patient safety and monitoring. J Clin Endocrinol Metab (2013) 98: 31-42.
- 60. Massicotte MH, Borget I, Broutin S, et al. Body composition variation and impact of low skeletal muscle mass in patients with advanced medullary thyroid carcinoma treated with vandetanib: results from a placebo-controlled study. J Clin Endocrinol Metab (2013) 98: 2401-2408.

Parte II

ROLE OF ANTIGEN CARBOHYDRATE 19.9 AS A MARKER OF AGGRESSIVENESS IN THYROID MEDULLARY CARCINOMA

Artigo em preparação

ROLE OF ANTIGEN CARBOHYDRATE 19.9 AS A MARKER OF AGGRESSIVENESS IN THYROID MEDULLARY CARCINOMA

Carla Vaz Ferreira Vargas¹, Antônio Felippe Benini¹, Lucieli Ceolin¹, Márcia Silveira Graudenz² e Ana Luiza Maia¹

Thyroid Unit, Divisionof Endocrinology¹ and Pathology², Hospital de Clínicas de Porto Alegre, Universidade Federal do Rio Grande do Sul, Porto Alegre, Brazil

Grant support: Conselho Nacional de Desenvolvimento Científico e Tecnológico (CNPq), Fundação de Amparo a Pesquisa do Rio Grande do Sul (FAPERGS), Fundo de Incentivo a Pesquisa do Hospital de Clínicas de Porto Alegre (FIPE) and Programa de Apoio a Núcleos de Excelência (PRONEX), Brazil.

Running title: CA19.9 in Medullary Thyroid Carcinoma

Correspondence: Ana Luiza Maia, M.D., Ph.D. Serviço de Endocrinologia Hospital de Clínicas de Porto Alegre Rua Ramiro Barcelos 2350 90035-003 Porto Alegre, RS, Brazil Phone: 55-51-3359-8127; Fax: 55-51-3331-0207; E-mail: almaia@ufrgs.br

Abstract

Background: Recently, elevated serum levels of carbohydrate antigen 19.9 (CA19.9), a well-established tumor marker in pancreatic neoplasms, has been proposed as a marker of aggressiveness and mortality in individuals with advanced MTC. To study the hypothesis for the CA19.9 levels observed in MTC patients to be associated with the dedifferentiation of the C cells we also evaluated the expression of CD133, a marker for the identification of cancer stem cell (CSC).

Objective: To evaluate the CA19.9 expression in MTC samples and correlate it with clinical and laboratory data.

Methods: MTC tumor samples from patients attending the Thyroid Division of a tertiary, University-based Hospital were evaluated for CA19.9 and CD-133 expression by immunohistochemistry using specific antibodies. The slide reading was performed by a pathologist and the quantification by the h-score method.

Results: Tumor specimens from 70 MTC patients (57.1% hereditary and 42.9% sporadic) were evaluated. The age at diagnosis was 36.1±16.3 years and 58.6% were female. The median levels of calcitonin and CEA were 536pg/ml (49.35-1300.5) and 21.3ng/ml (3.6-52.6), respectively. At diagnosis, 53% of patients had local metastasis and 20% distant metastases. Eighty-seven percent of primary tumor expressed CA19.9, and the median h-score was 14 (2-30). We observed no association of CA19.9 expression with age, sex, calcitonin, CEA, local or distant metastases (all P>0.05). Similarly, CD133 was expressed in 90.5% of primary tumor samples. However, no correlations were observed between these markers (r=-0.09; P=0.74). Interestingly, we identified three distinct expression patterns to CA19.9: individual, focal, and diffuse cells. Most of the samples, 36 (64.3%) presented the focal expression pattern, while the individual cell pattern was observed in 17 (30.3%) and the diffuse pattern in 3 (5.4%) of the cases. Of note, sporadic MTC was associated with the individual cell pattern (70.6%), while the hereditary form with the focal expression pattern (63.9%; P=0.04). Remarkable, the individual cell pattern was associated with local metastasis (P=0.055), and the diffused to distant metastasis (P=0.032).

Conclusions: CA19.9 is expressed in the vast majority of MTC samples. Three distinct patterns of expression were identified which were associated with MTC presentation such as a hereditary and advanced disease.

Introduction

Medullary thyroid carcinoma (MTC) is a malignant neoplasm of C-cells or parafollicular cells of the thyroid, corresponding to approximately 4% of all malignant neoplasms of the thyroid gland and responsible for 13.5% of the gland-related deaths (1, 2). In general, the survival rate of patients with MTC is 75% in 10 years (2, 3); however, when distant metastases are present, the survival rate decreases to 42% in 5 years and 31% in 10 years (2). At the time of diagnosis, approximately 50% of the patients present local metastasis and 20% distant metastasis (4-6). MTC presents as sporadic (75–80%) or inherited tumors (20–25%). Germline activating mutations in the RET proto-oncogene are responsible for hereditary MTC. The molecular mechanisms involved in sporadic MTC (sMTC) have not yet been clarified. Somatic RET or RAS mutations seem to represent alternative genetic events in sMTC tumorigenesis (7).

Calcitonin is the major secretory product of MTC, a specific and highly sensitive biomarker for C-cell disease. Carcinoembryonic antigen (CEA) is also produced by neoplastic C cells. These two molecules are widely used as prognostic markers during the follow-up of patients with MTC (8, 9). Indeed, calcitonin doubling time (calcitonin dt) is an independent predictor of survival (10).

The carbohydrate antigen (CA19.9), a mucinous glycoprotein of high molecular weight (> 400kD), which has a sialic structure originating from the Lewis blood group antigen (11). CA19.9 is classically used as a tumor marker in pancreatic neoplasms (12-14).

Recently, two case studies describe elevated serum levels of CA19.9 antigen in MTC patients. In both cases the patients had multiple distant metastases, low calcitonin levels, and increased CEA levels, suggesting that this marker as a potential marker of aggressiveness and mortality in individuals with advanced MTC (15, 16). In this sense, a study by Elisei et al. (2015) evaluated CA19.9 serum levels in 100 patients with advanced MTC with persistent or recurrent disease and observed a statistically significant increase in serum levels of CA19.9 in patients with distant metastases (17). Nevertheless, the scarce literature on the subject raises doubts on the role of this marker in MTC.

The purpose of this study was to investigate the influence of tissue expression CA19.9 on the clinical presentation and disease outcome in a large cohort of individuals with MTC. To further explore the hypothesis for the CA19.9 levels observed in MTC

patients to be associated with the dedifferentiation of the C cells we also evaluated the expression of CD133, a cholesterol interacting penta-span transmembrane glycoprotein (120kd), used extensively as a marker for the identification of cancer stem cell (CSC) in several types of cancer, included thyroid cancer (18-23).

Material and Methods

Patients and study design

We evaluated a cohort of hereditary and sporadic MTC patients consecutively attended the Endocrine Division at Hospital de Clínicas de Porto Alegre (a tertiary care, university-based teaching hospital). Since 1997, our division has been a reference center for the molecular testing of RET germline mutations in Brazil, and therefore patients referred to us by other Brazilian centers for molecular investigation were also are included in our cohort. All patients with histological diagnosis of MTC who had tumor tissue sample paraffin-embedded available were included. All patients and/or their legal guardians provided written consent in accordance with the institutional Ethics Committee.

Clinical and histopathological data

The data collected for each individual included the clinical and histopathological characteristics of MTC, the association of another endocrine neoplasia, the presence of affected family members and the presence of *RET* germline mutations. Clinical and laboratory data were collected for each individual. Patients underwent a complete clinical examination, and laboratory tests were performed as described previously (24). In our division, the MTC treatment follows the protocols recommended by the current guidelines (24, 25). Total thyroidectomy was performed in all patients with varying cervical neck dissection procedures. The diagnosis of lymph node metastasis was based on histological examination. Patients with suspicious distant metastasis (i.e. the presence of local metastasis and/or serum calcitonin>150pg/ml) underwent imaging exams (cervical, thoracic and abdomen CT (or liver magnetic resonance imaging), and bone scintigraphy). Patients with undetectable calcitonin levels were considered free of disease. Tumor staging was performed according to the current International Union against Cancer TNM classification (26).

RET germline mutation protocol

All patients with hereditary MTC harbor a RET germline mutation. Our RET germline mutation protocol consists of performing mutational analysis by the Sanger sequencing on exons 8, 10, 11,13,14 and 15 of this protooncogene. Standard procedures were described previously (24). For those with sporadic MTC, the diagnosis was established based on the absence of known *RET* germline mutation, family history of MTC and/or clinical phenotype of a specific syndrome.

Somatic M918T RET Mutation Analysis

Thirty-five paraffin-embedded MTC samples were available by sequencing. Samples were sequenced at the Unidade de Análises Moleculares e de Proteínas (Centro de Pesquisa Experimental, HCPA) using ABI 3500 Genetic Analyzer with 50 cm capillaries and POP7 polymer (Applied Biosystems). PCR products were labeled with 5.0 pmol of the primer 5'-AGGGATAGGGCCTGGGGCTTC-3' and 1 μ L of BigDye Terminator v3.1 Cycle Sequencing Kit (Applied Biosystems) in a final volume of 10 μ L. Labeling reactions were performed in a Veriti1 96-Well Thermal Cycler (Applied Biosystems) with an initial denaturing step of 96°C for 1 min followed by 35 cycles of 96°C for 15 sec, 50°C for 15 sec and 60°C for 4 min. Labeled samples were purified using BigDye XTerminator Purification Kit (Applied Biosystems) and electron injected in the automatic sequencer.

Immunohistochemistry analysis (IHC)

Immunohistochemical analysis was performed on 78 tissues (64 primary and 13 metastatic tissue samples, of these 7 were patient-matched samples). Paraffin sections (3 μ m) of previously formalin-fixed and paraffin-embedded tissues were cut and prepared for IHC staining. The antibodies used were monoclonal mouse anti-CA 19-9 (Clone 1116-NS-19-9, M3517, DakoCytomation, Carpinteria, CA), and polyclonal rabbit CD133 antibody (CD133: orb18124, Biorbyt, Sections representing MTC were submitted to routine immunohistochemical technique, which comprises deparaffination and rehydration, antigenic recovery, inactivation of endogenous peroxidase, and blockage of unspecific reactions. Primary antibodies were incubated overnight at a temperature of 4°C, at dilutions of 1:800 (anti-CA19-9) and 1:300 (CD-133), followed application of streptavidinhorseradish conjugate by peroxidase (LSAB; DakoCytomation), diaminobenzidine-tetrahydrochloride and (Kit DAB:

DakoCytomation). Sections of human tissue were used as a positive control (pancreatic tissue for CA19.9 and glioblastoma tissue for CD133), and absence of the primary antibody as a negative control.

The intensity of CA19.9 and CD133 staining in each lesion was determined by a pathologist and the quantification by the h-score method. The score consists of the sum of the percent of tumor cells staining multiplied by an ordinal value corresponding to the intensity level (0=none, 1=weak, 2=moderate, and 3=strong). With four intensity levels, the resulting score ranges from 0 (no staining in the tumor) to 300 (diffuse intense staining of the tumor).

Statistical analysis

The clinical and laboratory data are reported as the mean \pm standard deviation (SD) values or as the median and percentiles 25 and 75 (P25-75) for continuous variables, or as absolute numbers and percentages for categorical variables. Comparative analyses were performed using an unpaired Student's *t*-test, Mann-Whitney U test or χ^2 , as appropriate.

All tests were two-tailed, and all analyses were performed using the Statistical Package for Social Science Professional software version 20.0 (SPSS, Chicago, IL, USA). A two-tailed P < 0.05 was considered statistically significant.

Results

Patients

From a cohort of 369 MTC patients, 70 individuals were evaluated based on study inclusion criteria (figure 1). Clinical and oncological characteristics of the included patients are described in Table 1. The mean age at the time of diagnosis was $36.14 (\pm 16.3)$ years, and 41 (58.6%) were women. The median levels of calcitonin and CEA were 536pg/ml (49.35-1300.5) and 21.3ng/ml (3.6-52.6), respectively. The median tumor size was 2.3 cm; 37 (52.9%) patients had lymph node metastases, and 14 (20%) patients had distant metastases. The clinical and oncological characteristics of the 70 patients included in this analysis were similar of the whole cohort (all P>0.05).

Expression of CA19.9 and CD133 in MTC

Some level of CA19.9 expression was observed in the vast majority (87.5%) of primary tumor MTC samples. The median of h-score was 14 (2-30). Positive immunoreactions CA19.9 was detectable in the cytoplasm of the thyroid cancer cells. We observed no differences in the expression of CA19.9 on age, sex, calcitonin and CEA values, calcitonin tissue expression, lymph node metastases or distant metastases (All P>0.05; figure 2). Higher h-score of CA19.9 are correlated with smaller tumor size (r=-0.422, P=0.001; figure 2E). Of interest 87.5% of cases non-staining were of patients with sporadic MTC.

We also analyze 13 metastases samples, of these 7 were patientmatched samples. The h-score of CA19.9 in metastases samples were similar to that found in primary tumors (figure 3).

To explore the hypothesis of expression CA19.9 be associated with the dedifferentiation of the C cells, we evaluated CD133, a marker for the identification of CSC. Approximately 90.5% of samples analyzed have positive cytoplasmatic staining when CD-133 immunohistochemistry was performed. The median of h-score was 40 (1.5-110). We found no difference in the h-score of CD133 on age, sex, calcitonin and CEA values, lymph node and distant metastases or tumor size (All P>0.05; figure 4).

Of note, despite the positivity of both markers studied in most of the samples, the h-score values were not correlated (r = -0.09; P=0.74; figure 5).

Sporadic and hereditary MTC tumors

Since there are both a hereditary and a sporadic form of thyroid medullary tumors, we also analyzed both groups separately. Clinical and oncological characteristics of hereditary and a sporadic form are described in Table 1. Our sample was comprised 57.1% sporadic MTC and 42.9% of hereditary MTC. The hereditary MTC group comprised predominantly of patients with codon mutation 634 (83.3%). Of the 40 sporadic MTC, 35 were evaluated for M918T somatic mutation, and 9 (25.7%) were positive for this mutation.

We observed that patients hereditary MTC had higher h-score expression of CA19.9 than sporadic MTC patients, the median of h-score of hereditary MTC was 23.5, whereas that sporadic MTC was 3.5 (P=0.018; figure 2F).

No differences were observed between h-score of CA19.9 in hereditary patients and clinical parameters. Similar results were showed when sporadic form was analyzed. (All P>0.05).

Immunohistochemistry staining patterns

The presence of three distinct immunohistochemistry staining patterns among themselves caught our attention: individual cells, focal and diffuse pattern (figure 6). The large majority, 36/56 (64.3%) of our sample presented focal pattern. Individuals cells pattern was observed in 17/56 (30.3%) of the samples, and diffuse in 3/56 (5.36%). Interestingly, sporadic MTC was associated with the individual cell pattern (70.6%), while the hereditary form was associated with the focal expression pattern (63.9%) (P = 0.04).

Next, we evaluated whether the pattern would correlate with presentation at disease. Interestingly, we observed a trend toward an association between the individual cell pattern and presence of local metastasis, although this did not reach statistical significance (73.3%; P = 0.055). On the other hand, diffuse pattern was associated with the presence of distant metastasis (66.7%; P = 0.032).

Discussion

Recently, elevated serum levels of CA19.9, a well-established tumor marker in pancreatic neoplasms, has been proposed as a marker of aggressiveness and mortality in individuals with advanced MTC. Here we show that CA19.9 immunohistochemical staining is present in the vast majority of MTC (86.5%), even in small tumor samples. No association was found between CA19.9 expression levels (h-score) and tumoral staging. Interestingly, we observed three distinct patterns of expression of CA19.9 which were associated with hereditary or sporadic form, and advanced disease.

Currently, serum calcitonin and CEA are the classical markers used for diagnosis, prognosis, and follow-up of MTC patients (25, 27). Serial calcitonin and CEA measurements allow for accurate assessment of persistent, recurrent and/or progression of disease. The calcitonin doubling time has been shown to be a better predictor of survival, whereas the CEA doubling time seems to be more useful for predicting prognosis. Indeed, the calcitonin doubling time correlates with the survival

and tumor recurrence rates. The 5-year and 10-year survival rates are 25 and 8%, respectively, when the doubling time is less than 6 months, and 92 and 37%, respectively, when the doubling time ranges from 6 months to 2 years (9).

More recently, the CA19.9 has also been advocated as a potential MTC marker. The first case reporting increased of serum levels CA19.9 expression associated with aggressiveness in patients with MTC was described in 2011. The patient presented with extensive metastatic spread of MTC to the lungs and liver. Nevertheless, the calcitonin levels were relatively low for the amount of disease, contrasting with the serum CEA levels which had increased to 6800 ng/mL (reference range: <5.1 ng/mL) over a period of 10 years. To evaluate the possibility of another malignancy, CA19.9 levels were measured and the result showed an impressive level of 39,334 U/mL (reference range: <35.1 U/mL). The patient died, an autopsy was performed. The metastatic lesions were evaluated and MTC was confirmed (16). Two years later, a similar case was described in a patient with multiples metastases in lymph node, liver, and bones; Serum CEA and CA19.9 levels were significantly increased while the calcitonin remained stable at low high levels, with rapidly clinical worsening and death (15).

To further explore the role of the CA19.9 in MTC, Elisei and cols. performed studies focusing on the prognostic value of serum levels of CA19.9 in a group of selected 100 advanced/metastatic MTC patients. The authors observed a significant correlation between serum CA19.9 and calcitonin and CEA levels, thus suggesting that CA19.9 is also dependent on the tumoral mass. Moreover, distant metastases were more frequent in patients with elevated CA19.9 levels. In addition, immunohistochemical analysis was performed on 55 tissue samples available (13 with elevated and 42 with normal serum CA19.9 levels). Ca19.9 was expressed in 84.6% of the samples with the elevated serum levels and in 26.2% with normal serum levels (P=0.0002) (17).

In the present study, we evaluate CA19.9 tissue MTC expression and observed the presence of this marker in the vast majority of MTC samples (86.5%). However, we were unable to demonstrate association between the level of CA19.9 tissue expression and any clinical or oncological feature analyzed (all P>0.05). Remarkable, CA19.9 expression was detected even in micromedullary tumors. Interestingly, however, we found a significant difference in expression between the samples from hereditary or sporadic MTC forms. The majority of non-staining samples were from sporadic tumors whereas only one hereditary tumor sample was negative to CA19.9. In a small pilot study conducted by Milman and cols., it was also observed CA19.9 expression in most MTC cases (62.5%). However, constracting with our results, they found correlation between the intensity of CA19.9 staining and metastatic MTC potential (28). Some differences between our work and these studies should be taken into account. The study performed by Milman and cols. included 16 tumor samples of MTC and few cases of hereditary diseases. The study conducted by Elisei and cols. evaluated serum levels of CA19.9 in patients with advanced MTC whereas we measured the tissue expression of this marker in patients with MTC at different stages of the disease.

An interesting finding of our study was the observation of three distinct patterns of CA19.9 expression (individual cells, focal and diffuse), which was previously described (28). Curiously, when we sought correlations between these patterns and the clinical and laboratory findings, it was possible to verify that patients who had the individual cell pattern had more local metastases than the patients who had the focal pattern. In addition, the diffuse pattern was associated with distant metastases.

To investigate the hypothesis that CA19.9 expression levels in MTC samples would be associated with C cell dedifferentiation, we also evaluated the expression of CD133, a marker for the identification of cancer stem cell (CSC) and used to observation of dedifferentiation cellular in differentiated tissues. The existence of CSC in MTC was described in 2010, by demonstration of CD133 positivity in MTC tumor samples and well-characterized MTC cell lines (23). Nevertheless, the role of CD133 in MTC is still unclear. Here, we observed that the majority of MTC samples analyzed presented CD133 expression (90.5%). However, we did not observe any correlation between the CA19.9 and CD133. In addition, the expression of CD133 did not reach a significant difference with any of the clinical and laboratory characteristics studied, confirming previous results same result had already been found in a recent study (29).

Our study has some limitations. First, we conducted a retrospective study using tumor tissue sample paraffin-embedded and the clinical data were collected from databases of healthcare records. The retrospective aspect may introduce information bias since we need rely on others for accurate recordkeeping. Besides, another limitation of our study was the absence of serum levels CA19.9 data. However, our findings are supported by a large number of samples analyzed, which included samples from hereditary and sporadic forms, as well as at different tumoral stages.

In conclusion, our results demonstrate that the CA19.9 is expressed in the vast majority of MTC samples, including small tumors in early stages of the disease. Higher levels of CA19.9 expression were observed in hereditary MTC as compared with those

with sporadic disease. However, CA19.9 expression was not associated with cell dedifferentiation nor advanced MTC disease. Three distinct patterns of expression have been identified and associated with clinical features of MTC as a hereditary or sporadic form and presence of metastases. Additional studies may define the role of this marker in the management of MTC patients.

Figures and Tables

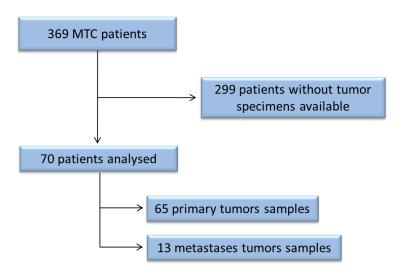

Figure 1. Flow chart of the study.

	All patients	Hereditary MTC	Sporadic MTC
Patients (n)	70	30	40
Sex female (%)	41 (58.6)	18 (60)	23 (57.5)
Age at diagnosis (yr)	36.13 (±16.3)	32.5 (±14.5)	42.27 (±15.2)
Calcitonin (pg/ml)	536 (49.35-1300.5)	314 (30.75-994.3)	799 (171-1886)
CEA (ng/ml)	21.3 (3.6-52.6)	14.6 (1.96-36.35)	41 (12.15-117)
Tumor size (cm)	2.3 (1.2-3.3)	1.3 (1-2.5)	2.8 (2-3.5)
N1 (%)	37 (54.4)	9 (30)	29 (74.4)
M1 (%)	14 (21.9)	-	14 (36.8)

Table 1 Clinical and laboratory features in Medullary Thyroid Cancer patients

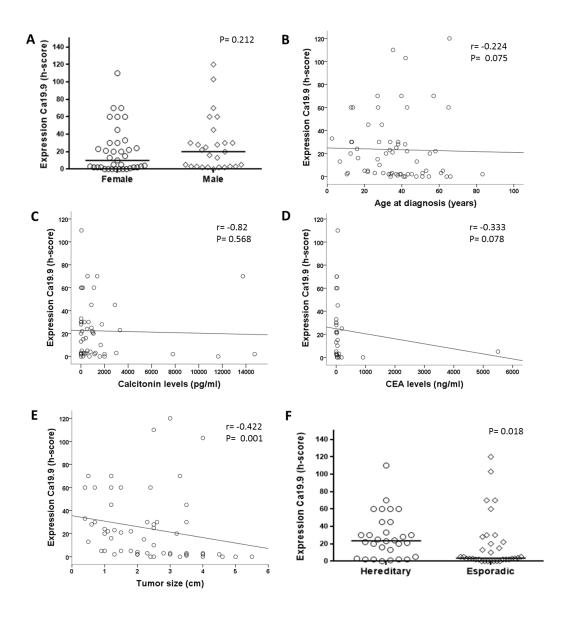

Figure 2. Association between sex (A), age (B), calcitonin levels (C), CEA levels (D), tumor size (E), phenotype (F) and immunohistochemical h-score of CA19.9.

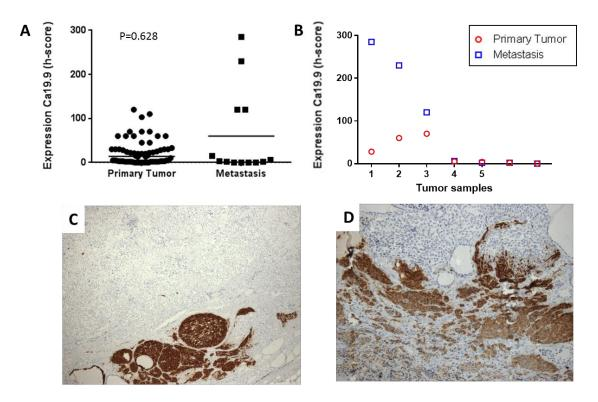

Figura 3. Mean expression of CA19.9 in primary tumor and metastases (A). CA19.9 values in patient-matched samples (B). CA19.9 staining of patient-matched sample, primary tumor (C) and bone metastases (D).

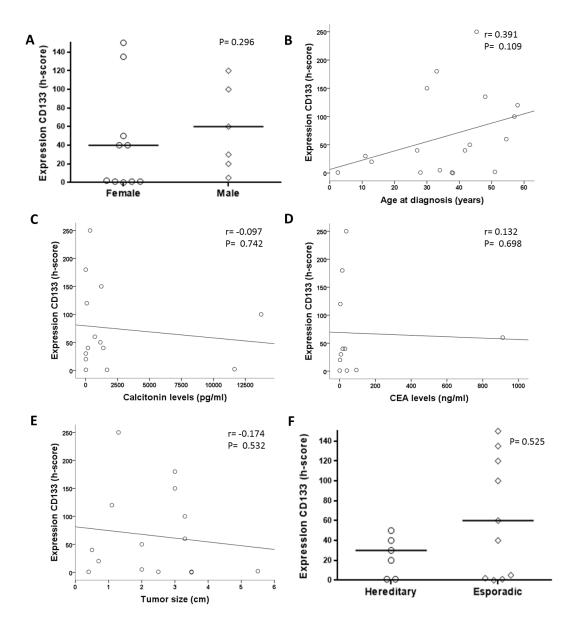

Figure 4. Association between sex (A), age (B), calcitonin levels (C), CEA levels (D), tumor size (E), phenotype (F) and immunohistochemical h-score of CD133.

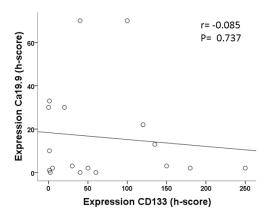

Figure 5. Correlation h-score values of CA19.9 and CD133.

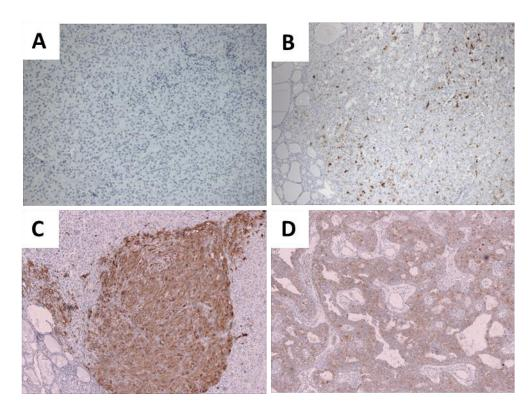

Figure 6. Patterns expression of CA19.9 in MTC samples. Non-staining (A), Individual cells (B), Focal (C) and Diffuse (D).

References

1. Davies L, Welch HG. Increasing incidence of thyroid cancer in the United States, 1973-2002. JAMA. 2006;295(18):2164-7.

2. Hundahl SA, Fleming ID, Fremgen AM, Menck HR. A National Cancer Data Base report on 53,856 cases of thyroid carcinoma treated in the U.S., 1985-1995 [see commetns]. Cancer. 1998;83(12):2638-48.

3. Pelizzo MR, Boschin IM, Bernante P, Toniato A, Piotto A, Pagetta C, et al. Natural history, diagnosis, treatment and outcome of medullary thyroid cancer: 37 years experience on 157 patients. Eur J Surg Oncol. 2007;33(4):493-7.

4. Elisei R, Cosci B, Romei C, Bottici V, Renzini G, Molinaro E, et al. Prognostic significance of somatic RET oncogene mutations in sporadic medullary thyroid cancer: a 10-year follow-up study. J Clin Endocrinol Metab. 2008;93(3):682-7.

5. Moura MM, Cavaco BM, Pinto AE, Domingues R, Santos JR, Cid MO, et al. Correlation of RET somatic mutations with clinicopathological features in sporadic medullary thyroid carcinomas. Br J Cancer. 2009;100(11):1777-83.

6. Scollo C, Baudin E, Travagli JP, Caillou B, Bellon N, Leboulleux S, et al. Rationale for central and bilateral lymph node dissection in sporadic and hereditary medullary thyroid cancer. J Clin Endocrinol Metab. 2003;88(5):2070-5.

7. Maia AL, Wajner SM, Vargas CV. Advances and controversies in the management of medullary thyroid carcinoma. Curr Opin Oncol. 2017;29(1):25-32.

8. Laure Giraudet A, Al Ghulzan A, Auperin A, Leboulleux S, Chehboun A, Troalen F, et al. Progression of medullary thyroid carcinoma: assessment with calcitonin and carcinoembryonic antigen doubling times. Eur J Endocrinol. 2008;158(2):239-46.

9. Meijer JA, le Cessie S, van den Hout WB, Kievit J, Schoones JW, Romijn JA, et al. Calcitonin and carcinoembryonic antigen doubling times as prognostic factors in medullary thyroid carcinoma: a structured meta-analysis. Clin Endocrinol (Oxf). 2010;72(4):534-42.

10. Barbet J, Campion L, Kraeber-Bodere F, Chatal JF. Prognostic impact of serum calcitonin and carcinoembryonic antigen doubling-times in patients with medullary thyroid carcinoma. J Clin Endocrinol Metab. 2005;90(11):6077-84.

11. Lamerz R. Role of tumour markers, cytogenetics. Ann Oncol. 1999;10 Suppl 4:145-9.

12. Hess V, Glimelius B, Grawe P, Dietrich D, Bodoky G, Ruhstaller T, et al. CA 19-9 tumour-marker response to chemotherapy in patients with advanced pancreatic cancer enrolled in a randomised controlled trial. Lancet Oncol. 2008;9(2):132-8.

13. Maisey NR, Norman AR, Hill A, Massey A, Oates J, Cunningham D. CA19-9 as a prognostic factor in inoperable pancreatic cancer: the implication for clinical trials. Br J Cancer. 2005;93(7):740-3.

 Micke O, Bruns F, Kurowski R, Horst E, deVries AF, Hausler JW, et al. Predictive value of carbohydrate antigen 19-9 in pancreatic cancer treated with radiochemotherapy. Int J Radiat Oncol Biol Phys. 2003;57(1):90-7.
 Elisei R, Lorusso L, Romei C, Bottici V, Mazzeo S, Giani C, et al. Medullary thyroid cancer secreting

carbohydrate antigen 19-9 (Ca 19-9): a fatal case report. J Clin Endocrinol Metab. 2013;98(9):3550-4.
Milman S, Whitney KD, Fleischer N. Metastatic medullary thyroid cancer presenting with elevated levels of CA 19-9 and CA 125. Thyroid. 2011;21(8):913-6.

17. Elisei R, Lorusso L, Piaggi P, Torregrossa L, Pellegrini G, Molinaro E, et al. Elevated level of serum carbohydrate antigen 19.9 as predictor of mortality in patients with advanced medullary thyroid cancer. Eur J Endocrinol. 2015;173(3):297-304.

18. Ma S, Chan KW, Hu L, Lee TK, Wo JY, Ng IO, et al. Identification and characterization of tumorigenic liver cancer stem/progenitor cells. Gastroenterology. 2007;132(7):2542-56.

19. Miraglia S, Godfrey W, Yin AH, Atkins K, Warnke R, Holden JT, et al. A novel five-transmembrane hematopoietic stem cell antigen: isolation, characterization, and molecular cloning. Blood. 1997;90(12):5013-21.

20. Mizrak D, Brittan M, Alison M. CD133: molecule of the moment. J Pathol. 2008;214(1):3-9.

21. Monzani E, Facchetti F, Galmozzi E, Corsini E, Benetti A, Cavazzin C, et al. Melanoma contains CD133 and ABCG2 positive cells with enhanced tumourigenic potential. Eur J Cancer. 2007;43(5):935-46.

22. Ricci-Vitiani L, Lombardi DG, Pilozzi E, Biffoni M, Todaro M, Peschle C, et al. Identification and expansion of human colon-cancer-initiating cells. Nature. 2007;445(7123):111-5.

23. Zhu W, Hai T, Ye L, Cote GJ. Medullary thyroid carcinoma cell lines contain a self-renewing CD133+ population that is dependent on ret proto-oncogene activity. J Clin Endocrinol Metab. 2010;95(1):439-44.

24. Siqueira DR, Romitti M, da Rocha AP, Ceolin L, Meotti C, Estivalet A, et al. The RET polymorphic allele S836S is associated with early metastatic disease in patients with hereditary or sporadic medullary thyroid carcinoma. Endocr Relat Cancer. 2010;17(4):953-63.

25. Wells SA, Jr., Asa SL, Dralle H, Elisei R, Evans DB, Gagel RF, et al. Revised American Thyroid Association guidelines for the management of medullary thyroid carcinoma. Thyroid. 2015;25(6):567-610.

26. O'Sullivan B, Shah J. New TNM staging criteria for head and neck tumors. Semin Surg Oncol. 2003;21(1):30-42.

27. Maia AL, Siqueira DR, Kulcsar MA, Tincani AJ, Mazeto GM, Maciel LM. Diagnosis, treatment, and follow-up of medullary thyroid carcinoma: recommendations by the Thyroid Department of the Brazilian Society of Endocrinology and Metabolism. Arg Bras Endocrinol Metabol. 2014;58(7):667-700.

28. Milman S, Arnold JL, Price M, Negassa A, Surks MI, Fleischer N, et al. Medullary Thyroid Cancer That Stains Negative for Ca 19-9 Has Decreased Metastatic Potential. Endocr Pract. 2015;21(6):590-4.

29. Bi Y, Meng Y, Wu H, Cui Q, Luo Y, Xue X. Expression of the potential cancer stem cell markers CD133 and CD44 in medullary thyroid carcinoma: A ten-year follow-up and prognostic analysis. J Surg Oncol. 2016;113(2):144-51.

CONCLUSÃO

Nossos resultados demonstram que o CA19.9 é expresso na grande maioria das amostras de CMT, até mesmo nos pequenos tumores. Níveis mais elevados de expressão de CA19.9 foram observados em MTC hereditário em comparação com aqueles com doença esporádica. No entanto não se observou correlação significativa entre a expressão de CA19.9 e estádio tumoral. De modo interessante, observamos três padrões distintos de expressão que foram associados a forma hereditária ou esporádica, e doença avançada ao diagnóstico.