



OPEN ACCESS

Edited by:

Nora L. Nock, Case Western Reserve University, United States

Reviewed by:

Zhenxing Liu, Chongqing University, China Maria Elena Crespo-Lopez, Federal University of Pará, Brazil

*Correspondence:

Lavínia Schuler-Faccini lavinia.faccini@ufrgs.br

[†]These authors have contributed equally to this work

Specialty section:

This article was submitted to Toxicogenomics, a section of the journal Frontiers in Genetics

Received: 14 August 2021 Accepted: 27 January 2022 Published: 08 March 2022

Citation:

Schuler-Faccini L, del Campo M, García-Alix A. Ventura LO. Boquett JA. van der Linden V, Pessoa A, van der Linden Júnior H, Ventura CV, Leal MC, Kowalski TW, Rodrigues Gerzson L, Skilhan de Almeida C, Santi L, Bevs-da-Silva WO. Quincozes-Santos A, Guimarães JA, Garcez PP, Gomes JdA, Vianna FSL, Anjos da Silva A, Fraga LR, Vieira Sanseverino MT, Muotri AR, Lopes da Rosa R. Abeche AM. Marcolongo-Pereira C and Souza DO (2022) Neurodevelopment in Children Exposed to Zika in utero: Clinical and Molecular Aspects. Front. Genet. 13:758715. doi: 10.3389/fgene.2022.758715 Neurodevelopment in Children Exposed to Zika *in utero*: Clinical and Molecular Aspects

Lavínia Schuler-Faccini^{1,2}*[†], Miguel del Campo^{3†}, Alfredo García-Alix⁴, Liana O. Ventura⁵, Juliano André Boquett¹, Vanessa van der Linden⁶, André Pessoa^{7,8}, Hélio van der Linden Júnior⁹, Camila V. Ventura⁵, Mariana Carvalho Leal¹⁰, Thayne Woycinck Kowalski^{1,11}, Lais Rodrigues Gerzson¹, Carla Skilhan de Almeida¹, Lucélia Santi^{1,2}, Walter O. Beys-da-Silva^{1,2}, André Quincozes-Santos¹, Jorge A. Guimarães², Patricia P. Garcez¹², Julia do Amaral Gomes¹, Fernanda Sales Luiz Vianna^{1,2}, André Anjos da Silva^{13,14}, Lucas Rosa Fraga^{1,2}, Maria Teresa Vieira Sanseverino^{2,15}, Alysson R. Muotri³, Rafael Lopes da Rosa¹, Alberto Mantovani Abeche^{1,2}, Clairton Marcolongo-Pereira¹⁶ and Diogo O. Souza^{1†}

¹Universidade Federal do Rio Grande do Sul, UFRGS, Porto Alegre, Brazil, ²Medical Genetics Service, Hospital de Clinicas de Porto Alegre, HCPA, Porto Alegre, Brazil, ³Department of Pediatrics, School of Medicine, University of California San Diego, and Rady Children's Hospital San Diego, San Diego, CA, United States, ⁴Neonatal Neurology, NeNe Foundation, Madrid, Spain, ⁵Department of Ophthalmology, Fundação Altino Ventura, FAV, Recife, Brazil, ⁶Hospital Barão de Lucena, Recife, Brazil, ⁷Hospital Infantil Albert Sabin, Fortaleza, Brazil, ⁸Universidade Estadual do Ceará, Fortaleza, Brazil, ⁹Dr. Henrique Santillo Rehabilitation and Readaptation Center, Goiânia, Brazil, ¹⁰Universidade Federal de Pernambuco, UFPE, Recife, Brazil, ¹¹CESUCA—Centro Universitário, Cachoeirinha, Brazil, ¹²Universidade Federal do Rio de Janeiro, Rio de Janeiro, Brazil, ¹³School of Medicine, Graduate Program in Medical Sciences–Universidade do Vale do Taquari–UNIVATES, Lajeado, Brazil, ¹⁴School of Medicine, Universidade do Vale do Rio de Sinos–UNISINOS, São Leopoldo, Brazil, ¹⁵Pontificia Universidade Católica do Rio Grande do Sul, PUCRS, Porto Alegre, Brazil, ¹⁶Centro Universitário do Estírito Santo, UNESC, Colatina, Brazil

Five years after the identification of Zika virus as a human teratogen, we reviewed the early clinical manifestations, collectively called congenital Zika syndrome (CZS). Children with CZS have a very poor prognosis with extremely low performance in motor, cognitive, and language development domains, and practically all feature severe forms of cerebral palsy. However, these manifestations are the tip of the iceberg, with some children presenting milder forms of deficits. Additionally, neurodevelopment can be in the normal range in the majority of the non-microcephalic children born without brain or eye abnormalities. Vertical transmission and the resulting disruption in development of the brain are much less frequent when maternal infection occurs in the second half of the pregnancy. Experimental studies have alerted to the possibility of other behavioral outcomes both in prenatally infected children and in postnatal and adult infections. Cofactors play a vital role in the development of CZS and involve genetic, environmental, nutritional, and social determinants leading to the asymmetric distribution of cases. Some of these social variables also limit access to multidisciplinary professional treatment.

Keywords: microcephaly, zika (ZIKV), epilepsy, cerebral palsy, neurodevelopement, eye

INTRODUCTION

Although the Zika Virus (ZIKV) was first identified in monkeys in Uganda in 1947, and later in humans, it has received little attention since the clinical manifestations of its infection was comparatively mild relatively to other flavivirus, notably yellow fever and dengue viruses (Macnamara, 1954). In late 2015, however, the consequences of prenatal infection by the Zika virus were suspected based on the occurrence of a cluster of children born with microcephaly in Northeast Brazil (França et al., 2016; Schuler-Faccini et al., 2016). The associaton between congenital zika infection and microcephaly was soon confirmed (Rasmussen et al., 2016) and the increase in congenital microcephaly cases followed outbreaks of zika infection outbreaks in other Latin American countries (Morris et al., 2021).

The five major components of the phenotype used to define CZS were external physical dysmorphic features, a pattern of neurologic anomalies, joint contractures, neuroimaging findings, and ocular and hearing abnormalities (Moore et al., 2017; del Campo et al., 2017). Here, we review the phenotypes associated with prenatal ZIKV infection and the neurodevelopment in these affected children. We also cover the experimental data about the cellular and molecular mechanisms underlying these clinical outcomes.

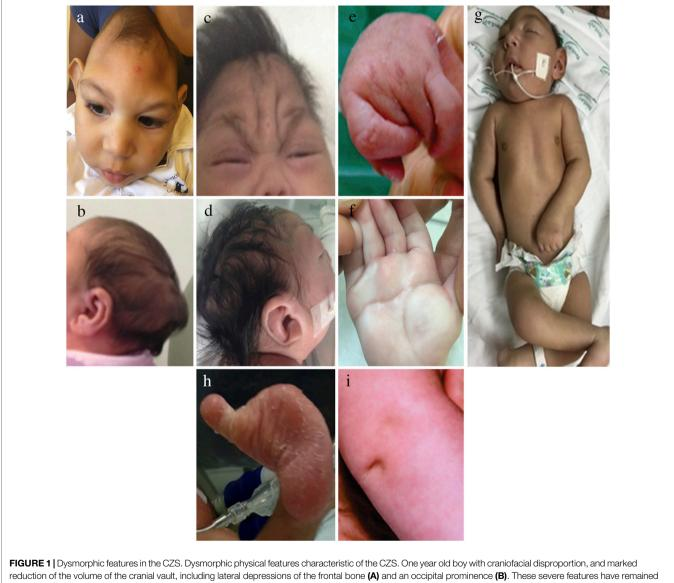

reduction of the volume of the cranial valit, including lateral depressions of the frontal bone (A) and an occipital prominence (B). These severe features have remained visible since birth. Skin redundance in frontal and glabellar area with vertical folds in a 3 month old (C) and multiple folds across the scalp, called *cutis rugata* in a 1 month old (D). Generalized contractures of large and small joints (E). Contractures of all fingers (F). Abnormal single transverse palmar crease (G). Club foot (H). Deep dimple at the knee (I).

Neurodevelopment in Prenatal ZIKV Exposure

Literature Search

Literature searches were performed in the Ovid-Medline, PubMed, EMBASE, SciELO, and Cochrane databases. The search terms "Zika", "ZIKV", "congenital Zika syndrome", "CZS" and "Zika neuro*" were used. There were no language restrictions. The final reference list was generated based on the relevance to the topics covered in this review. Studies published until 29 March 2021 were included. To ensure the full coverage of the literature, additional screenings of the reference lists of important reviews and eligible studies were performed to discover any research articles that were not identified in the initial database searches.

CONGENITAL ZIKA SYNDROME

In those studies in which descriptions of the physical and neuroimaging phenotypes are thorough, including case control studies, two groups of children were identified. Those exposed to ZIKV *in utero* that did not have any abnormal phenotypic physical or neurologic findings, and those that had severe and complex physical and neurological phenotypes with devastating consequences for later development, a spectrum which was called the Congenital Zika syndrome (Moore et al., 2017; del Campo et al., 2017). In some studies, in which isolated microcephaly was reported, an incomplete description of other phenotypic features may underlie this false appearance of a mild isolated phenotype.

Microcephaly and Dysmorphic Features

Figure 1 illustrates the main craniofacial findings in babies affected by CZS, including a small head circumference (HC) with markedly decreased volume of the cranial vault in disproportion with a normal face (Figure 1A), abnormally shaped skulls (Figures 1A,B), and redundant scalp (Figures 1C,D) which were the main dysmorphic findingsreported in the majority of cases since the initial case series in the literature (Moore et al., 2017; del Campo et al., 2017; van der Linden et al., 2016a; Aragao et al., 2016). Craniofacial disproportion (Figure 1A). Microcephaly was described in 87.3% of 48 cases, 7 and in 75.4% in 87 cases in Brazil (del Campo et al., 2017; Moura da Silva et al., 2016) and the anomaly was severe (<-3Z scores below the mean) in more than 50% of cases in both studies. Postnatal microcephaly in the first months of life was also reported (Moura da Silva et al., 2016; van der Linden et al., 2018). Case control studies have later shown somewhat similar numbers, 69% born with microcephaly among infants and fetuses with birth defects in the US (Honein et al., 2017). In the US territories, among all cases that had microcephaly, 20/84 (24%) were born with normal head circumference but developed it after birth (Rice et al., 2018).

A "collapsed" skull appearance and redundant scalp had been previously described as the foetal brain disruption sequence (FBDS), a dysmorphology term used to define the disruption of the development of the brain resulting in the visible phenotypic morphological changes in the skull and scalp (Russel et al., 1984). An abrupt decrease in intracranial hydrostatic pressure was suggested to underlie the apparent collapse of the skull (Russel et al., 1984). Generalized arthrogryposis is a serious complication exhibited by up to 7% of children with CZS as shown in **Figure 1E**. Predominantly distal arthrogryposis is present in greater than 10% of children, involving only or mainly the smaller joints of the wrists, ankles, hands and feet as shown in **Figures 1A,F,H** and previously described by del Campo et al. (2017), Moura da Silva et al. (2016), and van der Linden et al. (2016b) amongst others. The club foot and other abnormal foot positions, restriction of hand movements, and flexion contractures of the fingers (camptodactilies) are frequently seen associated with CZS (del Campo et al., 2017).

Early Neurological Phenotypes

Besides irritability, sometimes unconsolable (Figure 2A), the primary and more consistent signs associated with CZS during the first months of life were hypertonia, spasticity, and hyperreflexia (Figure 2C), reflecting the involvement of the primary motor system (motor cortex and corticospinal tract) in almost all affected newborns and infants (Moore et al., 2017; del Campo et al., 2017) This is coupled with etrapiramidal signs such as dystonia and dyskinetic movements (Figures 2B,D) The peripheral motor neurons may be affected, leading to predominant hypotonia and weakness in some cases (van der Linden et al., 2016b; Aragao et al., 2017). Brainstem cranial nerves are often affected, leading to oromotor dysfunction, persistent swallowing disorders and respiratory problems (Pereira et al., 2020). Diaphragmatic paralysis due to the phrenic nerve dysfunction was reported in 3 of 120 (3.6%) infants with CZS with the need for assisted ventilation, and led to early death (van der Linden et al., 2019a).

Although the pyramidal signs are predominant during the first year, dystonic movements and postures are prominent during the second year. In a single-centre cohort of 32 patients with CZS, dystonic movements and postures were observed in 95.2% of the cases (van der Linden et al., 2020a). The high association of movement disorders, neuromuscular findings and pyramidal signs in those patients resulted in the diagnosis of the combined form of cerebral palsy with predominant corticospinal or neuromuscular manifestations (Pereira et al., 2020). In addition, children between 34 and 40 months of age had persisting primitive reflexes in 90.5% of the cases (van der Linden et al., 2020a). Deficits in the higher neurological function are reflected by excessive crying with poor consolability, minimal contact with the environment and abnormally weak responses to stimuli (del Campo et al., 2017).

Structural Brain Anomalies

Brain abnormalities are the key manifestations of CZS. Most cases are easily identified on cranial ultrasound (CUS) shown in **Figure 3A**, computed tomography (CT) in **Figure 3B**, or magnetic resonance imaging (MRI) in **Figures 3C,D**, although each technique will better identify some of the findings. The least invasive and most available neuroimaging approach in every clinical setting should be favored at present, including foetal or neonatal ultrasound as the first option (Adebanjo et al., 2017).

Although none of the imaging findings alone is exclusive of CZS, the combination of calcifications at the junction of the

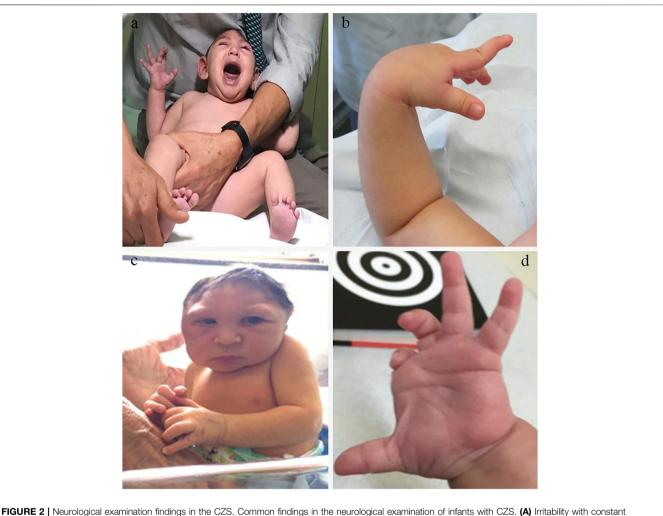

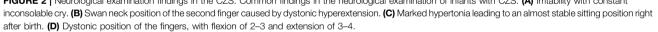

cortical and subcortical white matter and in the basal ganglia, with a thin cortex, simplified gyral patterns, ventriculomegaly, and increased extra-axial fluid is observed in more than 90% of the infants with CZS (Aragao et al., 2106; Soares de Oliveira-Szejnfeld et al., 2016; Cavalheiro et al., 2016; Sanz Cortes et al., 2018) as shown in **Figures 3**, **4**. The number of calcifications varies, their distribution is scant and the pattern is sparse to multiple and coalescent (Pereira et al., 2020; Soares de Oliveira-Szejnfeld et al., 2016) Malformations of the cortical development, including polymicrogyria, white matter anomalies, thin corpus callosum, and cerebellar and brain stem hypoplasias, may be present and will be better identified by MRI as shown in **Figures 3C,D** and reported elsewhere (Soares de Oliveira-Szejnfeld et al., 2016; Sanz Cortes et al., 2018).

There are very few studies examining the changes of the neuroimaging abnormalities over time in infants with CZS. Some children developed progressive enlargement of the ventricles (**Figures 4B,D**) and severe progressive hydrocephalus that required the placement of a

ventriculoperitoneal shunt (**Figure 4F**) also seen in other studies (van der Linden et al., 2019b). One longitudinal study showed that the calcifications might be reduced or even not detected on the images at 1 year of age, hence recommending the need for neuroimaging soon after birth when CZS is suspected (Aragao et al., 2017). These calcifications were more difficult to identify at 6 months of age (**Figures 4C,D**) than at birth (**Figures 4A,B**) in some of the cases evaluated by the authors of this manuscript.

The majority of exposed children without abnormal clinical dysmorphological and neurological symptoms at birth had normal brain imaging and were developmentally normal, as we discuss later (Cardoso et al., 2019; Einspieler et al., 2019; Valdes et al., 2019; Gerzson et al., 2020; Sobral da Silva et al., 2020; Grant et al., 2021). In a population study in Martinique, all babies from the mothers with the ZIKV infection who were clinically normal at birth were examined by MRI. None of the infants showed brain injuries attributable to the ZIKV, and all had normal myelination, gyration, and brain parenchyma for their

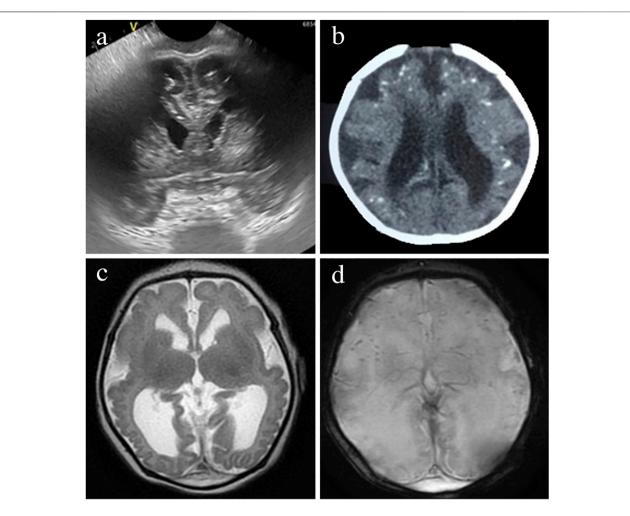

FIGURE 3 | Brain neuroimaging studies in an infant with microcephaly and prenatal Zika infection. Head ultrasound image of a prefrontal coronal plane showing dilated frontal horns and cerebral calcifications below the subcortical border (A). CT axial image showing ventriculomegaly, calcifications predominantly located in the cortical-subcortical border and simplified gyral pattern (B). MRI- T2-weigthed axial image showing a very simplified frontal gyral pattern, ventriculomegaly, germinolytic pseudocysts in the caudothalamic groove, an open operculum, reduced white matter volume and absence of myelin in the posterior limb of the internal capsule (C). Gradient Echo T2* axial MRI image showing cerebral calcifications seeb as small, rounded, homogeneous, dark dot-like lesions (D).

age (Mejdoubi et al., 2017). This observation is consistent with other studies of neonates with intrauterine ZIKV exposure who were normocephalic at birth (Mulkey et al., 2018; Sobral da Silva et al., 2020). A single study found that one-third of infants that appeared clinically normal at birth presented nonspecific postnatal neuroimaging findings, such as lenticulostriate vasculopathy, germinolityc or subependimal cysts, and had lower scores on the motor examination (Mulkey et al., 2019). Therefore, additional data are needed to confirm whether the infants with normal MRI early may have abnormal imaging findings later. If they develop abnormal clinical outcomes the information on the recurrence needs to be elucidated as well.

Electroclinical Profile

Epilepsy is a frequent finding in CZS. According to a recent metaanalysis with 903 patients, the overall rate of epilepsy in children with CZS was estimated at 60% [95% confidence interval (CI) 0.51—0.68] (van der Linden et al., 2018). The epileptic spasms were the primary type of seizures during the first year of life (72%), while focal seizures were more common in the second year (van der Linden et al., 2018), and the frequency of epilepsy varies with age, experiencing higher rates in older children. Epilepsy usually presents in the initial months of life (mean age 4.9 months) (van der Linden et al., 2018). Electroencephalogram (EEG) demonstrates severe abnormal activities in 94% of the cases, with slow and disorganized tracings in most patients (van der Linden et al., 2018). Focal (51%) and multifocal (44%) epileptiform discharges were the critical findings of the EEG. Although identified less often, hypsarrhythmia (11%) and burst suppression (8%) patterns were associated with a higher risk of drug resistance (van der Linden et al., 2018). Abnormal background (100%) and focal epileptiform activity (54%) were the most frequent findings after the first year of life in children with CZS (Maia et al., 2021). In a series of 55 children, a pattern of continuous or almost continuous epileptiform discharges during sleep was seen in

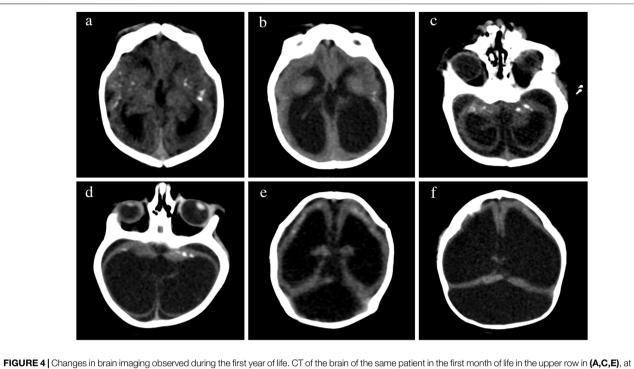

FIGURE 4 | Changes in brain imaging observed during the first year of life. CT of the brain of the same patient in the first month of life in the upper row in (A,C,E), at 6 months of age in lower rows (B,D), and at 13 months of age in (F). Calcifications are more difficult to visualize at 6 months of age (B,D) than at birth (A,B). We observed increases in volume of intraventricular and extra-axial fluids (bottom pictures) in comparison to the initial exam (top pictures). The increasing ventricular dilatation did not show clinical or imaging signs of increased intracranial pressure at 6 months (B,D), but a high tentorium confirmed progressive hydrocephalus requiring surgical shunting at 13 months (F).

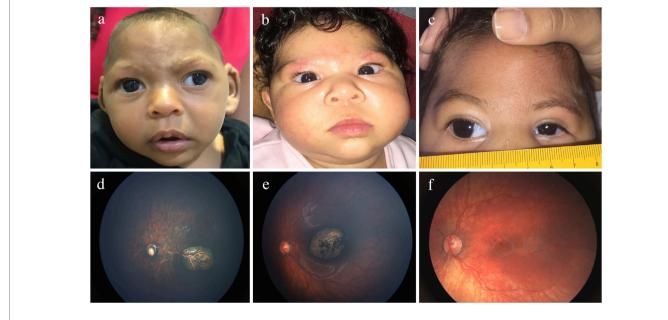

FIGURE 5 | Eye findings in children with prenatal Zika infection. (A) Exotropia. (B) Esotropia. (C) Microphthalmia. (D) Optic nerve hypoplasia. (E) Chorio-retinal scarring. (F) Pigmentary macular mottling.

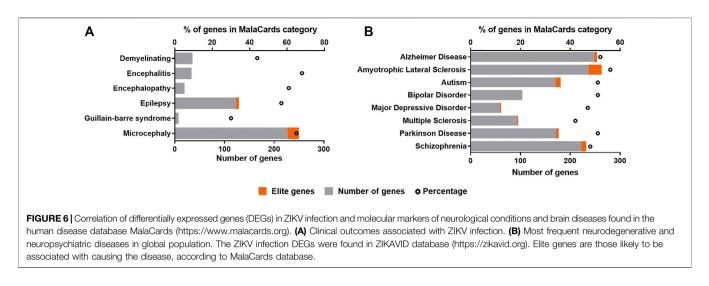

40% of the cases, and it was correlated with the presence of subcortical calcifications and multifocal epileptiform discharges from the previous EEG showing (van der Linden et al., 2020b). The response to anti-epileptic drugs is generally low, ranging from only 20% seizure control in the first year to 30% seizure control in the second year (Maia et al., 2021).

A recent study cross sectional study including 43 children with CZS examining the relationship between epilepsy and structural neuroimaging findings found that the EEG characteristics were correlated with the degree of neuroimaging abnormalities (Nunes et al., 2021). The group of patients with mild neuroimaging findings showed a greater probability of having more frequently normal EEG sleep patterns and no interictal epileptogenic activity. Another recent study has reported that certain findings on cranial CT associate a greater probability of developing epilepsy (Sequerra et al., 2020). Smaller brain volumes were associated with epilepsy and the presence of interictal epileptiform discharges as well as with impaired development of sleep spindles, in the first year of life. The presence of rhombencephalon malformation was associated with higher risk of epilepsy.

Visual and Hearing Findings

Although the mechanisms of ocular pathogenesis in CZS are not completely elucidated, experimental studies suggest that the viral spread to the eye can be haematogenous, through the inner and outer blood-retinal barriers, and/or the axonal along the visual tract (Fernandez et al., 2017). **Figure 5** and **Supplementary Table S1** shows the wide range of ocular manifestations in children with CZS (Ventura et al., 2018; de Paula Freitas et al., 2016; Ventura et al., 2016a; Zin et al., 2017; de Paula Freitas et al., 2017a; de Paula Freitas et al., 2017b; Ventura et al., 2016b; Ventura et al., 2021).

Structural ocular findings can be present in up to 55% of infants, and although not totally specific, they are distinguishable from the manifestations of other types of prenatal infection (Ventura et al., 2016a; de Paula Freitas et al., 2016; Yepez et al., 2017; Zin et al., 2017; Ventura et al., 2018). The frequent characteristics are well-defined chorioretinal scars and pigmentary mottling located in the macula (Ventura et al., 2016a;

Ventura et al., 2016b; de Paula Freitas et al., 2016; de Paula Freitas et al., 2017a; de Paula Freitas et al., 2017b; Yepez et al., 2017; Zin et al., 2017; Ventura et al., 2018). Optic nerve abnormalities are present in approximately one-third of the patients and consist of optic disk hypoplasia, and pallor and increased cupping (Ventura et al., 2016a; Ventura et al., 2016b; de Paula Freitas et al., 2016; de Paula Freitas et al., 2017a; de Paula Freitas et al., 2017b; Yepez et al., 2017; Zin et al., 2017; Ventura et al., 2018). Abnormal retinal vasculature, including vasculature attenuation, avascularity, increased tortuosity, and haemorrhages, may be present (Ventura et al., 2019). Since these vascular anomalies may be associated with tractional retinal detachment, lifelong clinical surveillance is crucial. Anterior segment structural abnormalities such microphthalmia, microcornea, as congenital glaucoma, congenital cataract, iris coloboma, and lens subluxation have been reported (de Paula Freitas et al., 2016; de Paula Freitas et al., 2017a; de Paula Freitas et al., 2017b). Hypoaccomodation and significant refractive errors are also seen, requiring correction with spectacles for better visual development (Ventura et al., 2017; Ventura et al., 2018). Ocular manifestations with severe microcephaly are more frequently observed in newborns infected with the ZIKV during the first trimester of pregnancy (Ventura et al., 2016a), but one study detected ocular abnormalities in 42% of children without microcephaly (Zin et al., 2017). Therefore, comprehensive ocular evaluation is recommended for all children born to ZIKV-exposed mothers.

The impairment of the visual performance in children with CZS is a result of ocular abnormalities but also due to the associated CNS damage (Ventura et al., 2018). Initial studies reported visual impairment in 90–100% and severe or worse visual impairment in 72% of children with CZS (Ventura et al., 2016b; Ventura et al., 2018). In one study, 85% of the children affected with CZS and normal ocular examinations had visual impairment, and all children with CZS had abnormal visual evoked potentials (Ventura et al., 2018). These studies support the diagnosis of cortical visual impairment in children with CZS. As a consequence, early strabismus and nystagmus are far more frequent than in neurologically typical children (Ventura et al.,

2016b; Ventura et al., 2018). Therefore, visual rehabilitation is of fundamental importance to maximally enhance the residual vision (Ventura et al., 2018; Ventura et al., 2019).

Although few studies evaluated hearing in the ZIKV-exposed infants beyond neonatal screenings, sensorineural hearing loss (SNHL) appears to be infrequent and occurs in infants with microcephaly and other severe anomalies of CZS (Leal et al., 2016). Among 70 children with laboratory-confirmed ZIKV infection and microcephaly in Brazil, 5.8% presented hearing loss (SNHL) (Faria et al., 2020). This percentage was 3.8% among 78 prospectively ascertained infants likely exposed to the ZIKV *in utero* (Faria et al., 2020). Although we predicted that the conductive hearing loss secondary to otitis, upper airway congestion, and infections would be increased in these infants, no data are yet available.

Differential Diagnosis

The combination of brain and ocular defects leading to severe disabilities and sensory deficits seen in CZS is also encountered in other neurotropic congenital infections by Toxoplasma gondii, Other infections, Cytomegalovirus, Rubella, and Herpes simplex virus known by the acronym TORCH, (Khan and Khan, 2018). The phenotypes caused by ZIKV infection, including microcephaly, are found more consistently and are more severe in CZS than in other TORCH infections. While most of the key neuroimaging findings of CZS are far more severe and complex than those caused by other TORCH infections, severe neurological abnormalities may be seen in cases of congenital CMV (Alarcon et al., 2013). The combination of calcifications at the junction of the cortical and subcortical white matter with ventriculomegaly and abnormal simplified gyral pattern are highly suggestive of CZS, whereas a periventricular distribution of the calcifications is suggestive of CMV (Aragao et al., 2016). In contrast to other TORCH infections, no active ocular inflammation has been reported in CZS. Optic nerve hypoplasia and pigmentary mottling outside of the areas of chorioretinal atrophy together are typical of CZS and are usually not seen in the other TORCH. Additionally, CZS does not affect other organs and systems, as other in utero infections often do.

Some genetic disorders including autosomal recessive disorders caused by pathogenic variants in a number of genes including *JAM3*, *NDE1* and *ANKLE2* may also cause an abnormal phenotype of foetal brain disruption sequence with somewhat similar neuroimaging abnormalities (Shaheen et al., 2019). Other conditions, such as Aicardi-Goutieres syndrome and pseudo-TORCH syndromes show multiple calcifications but lack other findings seen in CZS (Sanchis et al., 2005; Jean et al., 2020).

One of the main challenges in the diagnosis of infection by ZIKV is laboratory testing. The PCR tests are considered the gold standard for the identification of the Zika virus. However, this type of molecular analysis using viral RNA is only possible in the acute phase of the infection, and up to 80% of adults infected by ZIKV can be asymptomatic or only mildly symptomatic. In the newborn, it is usually difficult to have a positive PCR due to the period between the time of infection *in utero* and diagnostic testing in newborns. Therefore, a negative RT-PCR test does not exclude a congenital infection. Pregnant women with negative viral RNA in blood, urine or amniotic fluid were observed even with proven fetal infection (Baud et al., 2017). Specific serologies can be performed using the ELISA method (Enzyme Linked Immuno Sorbent Assay), with the possibility of detecting immunoglobulin M (IgM) antibodies from 4 to 5 days after infection to 12 weeks after disease. However, there are pitfalls discussed in this methodology, such as the possibility of crossreacting with other flaviviruses, such as Dengue and Yellow Fever Viruses (Rabe et al., 2016). The plaque reduction neutralization test (PRNT) associated to the ELISA test can improve the sensitivity in dengue-endemic areas (Loyola et al., 2021).

Therefore in the absence of definitive laboratory diagnostic tests, we emphasize the importance of the clinical/ epidemiological suspicion of CZS, based on thorough dysmorphologicaland neurological examinations, brain images, and visual evaluations associated in individuals living or travelling to countries where ZIKV is circulating.

Neurodevelopment in Congenital Zika Syndrome

Supplementary Table S2 Numerous studies consistently showed that 80-100% of the children older than 1 year with CZS have severe forms of cerebral palsy, and they are therefore unable to walk, need to be transported in a manual wheelchair and are limited in their ability to hold their head and trunk and control leg and arm movements (van der Linden et al., 2016a; Alves et al., 2018; Carvalho et al., 2019; Campos et al., 2020; Melo et al., 2020; Pereira et al., 2020; Ventura et al., 2020; Takahasi et al., 2021). The most frequent motor disorder in CZS was spasticity (60-100%), characterized by pyramidal signs, such as hypertonia, hyperreflexia, and persistent primitive reflexes (Carvalho et al., 2019; Pereira et al., 2020; Ventura et al., 2020). The neuromuscular type, characterized by hypotonia, is second in frequency, and the most uncommon type presents dyskinetic signs, dystonia, and/or chorea. Approximately 30% of the children with a neuromuscular clinical presentation also show dyskinetic signs, while a higher percentage of children (40-90%) with a spastic presentation also present dystonic movements and postures during the second year (Pereira et al., 2020; Wheeler et al., 2020). Most children with CZS showed no improvement in motor function and remained relatively stable in their gross motor impairment after the second year (Takahasi et al., 2021).

Approximately one third of children with CZS based on neuroimaging studies and with laboratory confirmation do not present microcephaly at birth, but 87.5% of them develop it postnatally, the degree of microcephaly being severe in most cases. Many of these infants without microcephaly show phenotypic morphological changes in the skull and scalp suggestive of the FBDS (Cavalcante et al., 2021). Even though the majority of these infants with CZS without microcephaly at birth have an unfavorable outcome, one study reported that drug resistant epilepsy, spasticity, and continuous crying were less common among those without microcephaly when compared to those with microcephaly at birth. In addition, the severity of the motor disability was significantly higher in those with microcephaly at birth (Cavalcante et al., 2021).

The functional assessment of the developmental domains of cognition, language and motor skills, with the Bayley Scales of Child Development (BSID) III in these children with such severe motor impairment is difficult and sometimes impossible However, in the few studies that have assessed the development of children with confirmed or suspected CZS using the Bayley Scales of Child Development (BSID) III, all patients showed extremely low-performance scores (<70) in motor, cognitive, and language developmental domains (Carvalho et al., 2019; Marques et al., 2019; Wheeler et al., 2020).

A correlation was observed between more severe alterations in the developmental domains with smaller head size at birth (Carvalho et al., 2019; Melo et al., 2020; Wheeler et al., 2020; Takahasi et al., 2021). Other factors related to the outcome have been poorly studied. Severe reduction in the brain volume and/or malformations of the cortical developmental area in neuroimaging studies (Melo et al., 2020; Takahasi et al., 2021), and the lower economic class (Melo et al., 2020), or poor socioeconomic indicators as well as the occurrence of comorbidities such as dysphagia and epilepsy (Frota et al., 2020; Takahasi et al., 2021), were associated with poorer gross motor skills repertoire. Comorbidities and functional limitations are very common in these children including irritability, continuous crying (>50%) (Cavalcante et al., 2021; Gouvea et al., 2021), difficulty swallowing or dysphagia (>50%) (Frota et al., 2020; Pereira et al., 2020; Gouvea et al., 2021), requiring gastrostomy almost half of the cases (Gouvea et al., 2021), sleep disorders (30-47%), (Campos et al., 2020; Pereira et al., 2020; Gouvea et al., 2021), epilepsy (60-91%) (Sequerra et al., 2020; Cavalcante et al., 2021; Gouvea et al., 2021), and musculoskeletal problems, mainly hip dysplasia (19-43%) are very common (Frota et al., 2020; Pereira et al., 2020). Other comorbidities such as hearing or visual problems have been previously addressed. Although chronic pain is a frequent physical comorbidity of cerebral palsy (CP), only one study has reported no increased pain sensation in patients with CZS using a visual analog scale (Ferreira et al., 2018).

Neurodevelopment in Exposed Children Without Microcephaly

A major concern following the *in utero* ZIKV exposure is whether the infants born without obvious structural brain abnormalities and/ or microcephaly have impairment in development. Only a few studies compared the outcomes of the normocephalic ZIKVexposed children with those of a neurotypical control group, or with children without ZIKV infection (**Supplementary Table S3**) (Cardoso et al., 2019; Einspieler et al., 2019; Valdes et al., 2019; Gerzson et al., 2020; Sobral da Silva et al., 2020; Familiar et al., 2021; Grant et al., 2021). Six studies did not find differences between prenatal ZIKV exposure without microcephaly and the unexposed controls (Cardoso et al., 2019; Einspieler et al., 2019; Valdes et al., 2019; Gerzson et al., 2020; Sobral da Silva et al., 2020; Grant et al., 2019; Gerzson et al., 2020; Sobral da Silva et al., 2020; Grant et al., 2021). However, one study found altered general movements at 9–20 weeks in 16% of the group exposed to the ZIKV without CZS; abnormal BSID-III in 18% at 12 months; 5% with a score below 70 in at least one domain (Einspieler et al., 2019). In one recent study, ZIKV exposed children showed somewhat lower scores on each subscale of Mullen Scales of Early Learning, except expressive language, but no statistical differences was observed in Fagan test of infant intelligence using eye-tracking measures of fixation and gaze (Familiar et al., 2021).

Studies that have examined the neurodevelopment of children exposed prenatally to ZIKV who do not have a neurotypical group of unexposed infants have shown more controversial and difficult-tointerpret findings. While some studies reported a high percentage of children (24-95%) with the impaired development (Cardoso et al., 2019; Faical et al., 2019; Abtibol-Bernardino et al., 2020; Pecanha et al., 2020), these observations have not been consistent in the studies (Cardona-Ospina et al., 2021). The ages at which the children were evaluated were very heterogeneous, as were the neurobehavioral testing approaches. Out of a total of 12 available studies, eight of them used the BSDI-III mainly during the second or third year of life, and the most consistent delays were found in language followed by motor domains (Lopes Moreira et al., 2018; Faical et al., 2019; Abtibol-Bernardino et al., 2020; Pecanha et al., 2020; Andrade et al., 2021). Only one study assessed the temporal trajectory of the neurodevelopment in those infants. This study reported an evolving trajectory showing a slow decline from normal scores, mainly in the social cognition and mobility domains as the children became older (Mulkey et al., 2019). A recent study compared the incidence rate of epilepsy among children of ZIKV-infected mothers with those born of uninfected mothers at 1 year of life (Blackmon et al., 2020). This study, using a pediatric epilepsy screening questionnaire and video electroencephalography, detected only two epileptic positive cases in 71 infants whose mothers were ZIKV infected versus 0/71 children born of uninfected mothers, indicating that epilepsy rates could be modestly elevated in children of ZIKV infected mothers.

Despite the availability of numerous studies on the neurodevelopment of children exposed to ZIKV during fetal life, doubts remain about the possible impact on neurodevelopment in the long term. The marked neurodevelopmental difference observed between the studies with a control group and those without a control group is striking. We need more well-designed, studies with matched control-group that examine the long-term neurodevelopmental trajectory, at least until school age, and comorbidities in the children exposed to the ZIKA prenatally who do not have microcephaly and abnormalities on neuroimaging. Evaluations at 5-7 years will be more precise to characterize differences on learning disability and more complex cognitive function. Another challenging point is to reduce the heterogeneity of the assessments, hence the need to use validated and well standardized test that assesses multiple neurodevelopmental domains for different ages, culturally validated and in the native language.

Estimating Risks of Vertical Transmission and Adverse Outcomes

Only a minority of the ZIKV-exposed pregnancies result in any adverse outcomes. Two different prospective studies in pregnant women with laboratory confirmation of maternal and/or foetal infection referred to tertiary perinatal centers identified the clinical consequences of the gestational infection by the ZIKV but seemingly overestimated the risks of vertical transmission and adverse foetal outcomes. In Rio de Janeiro (Brazil), pregnancy loss, growth deficiency, and birth defects were detected in over 40% of the exposed pregnancies and were higher in the first trimester (55%) and second trimester (52%) than in the third trimester (29%) (Brasil et al., 2016). In French Guyana, documented vertical transmission occurred in 26% of the pregnancies (Pomar et al., 2018). The Zika-associated birth defects occurred in approximately 10% of the babies born to women with the suspected or confirmed recent Zika infection in the U.S. states and approximately 5% babies in the U.S. territories, using both CDC-sponsored Zika pregnancy registries with matched unexposed controls (Reynolds et al., 2017; Shapiro-Mendoza et al., 2017). The percentage of the foetuses or infants with the possible Zika-associated birth defects was estimated at 8, 5, and 4% in the first, second and third trimesters, respectively, in the US registry, and similar risks were identified in Pernambuco and the French territories in the Americas (Honein et al., 2017; de Araújo et al., 2018; Hoen et al., 2018). Complete phenotyping including the quality of the physical examination, was a limitation in all cases. The studies did not use a common set of diagnostic criteria for CZS. For example, in the U.S. Zika Registry, only 25% of cases had neuroimaging and therefore, milder Zikarelated brain defects could have been missed (Honein et al., 2017).

Using a Bayesian synthesis in seven prospective studies of the Zika virus in pregnancy with different designs, the vertical transmission was estimated as 47% after maternal infection in the first trimester, 28% in the second trimester, and 25% in the third trimester. The risk of CZS based on at least one of the five diagnostic components was 9% following infections in the first trimester, 3% in the second trimester, and 1% in the third trimester (Ades et al., 2020).

Fatality rates were estimated as 10% (95% CI, 9.2–10.7) in a nationwide linkage study involving 6,059 livebirths of confirmed/ possible cases of CZS born in Brazil from 2015 to 2017 (Costa et al., 2020).

MECHANISMS: LESSONS FROM EXPERIMENTAL STUDIES

Animal Models and Brain Organoids

Among the animal species are included rodents, non-human primates (Rhesus, Marmoset, Pigtail, Cynomolgus), chicken embryos, porcine, guinea pigs and hamsters (Cugola et al., 2016; Deng et al., 2017; Siddharthan et al., 2017; Pena et al., 2018; Wichgers et al., 2018; Wachholz, 2021). Studies in mice investigated different lineages, different stages of development of the embryo when exposed to ZIKV, different ZIKV strains, different routes of application and dosages; and found a variability of phenotypes including mortality, intra-uterine growth restriction and microcephaly (Yockey et al., 2016; Vermillion et al., 2017; Khaiboullina et al., 2019). Studies in Rhesus monkeys found phenotypes in embryos exposed to ZIKV similar to humans, including smaller brain size, microcalcifications, vasculitis, hemorrhage and apoptosis of neuroprogenitor cells (Adams Waldorf et al., 2016; Martinot et al., 2018). Other non-human primates used to study congenital ZIKV syndrome include marmoset, pigtail and *Cynomolgus* (Pena et al., 2018). Presently, it is clear that the Zika virus is neurotropic and able to infect, disrupt the cell cycle, and trigger cell death of the neural progenitors (Garcez et al., 2016).

Brain organoids, generated from the human pluripotent stem cells, have emerged as a promising technique for modelling the early stages of human neurodevelopment *in vitro*. Experiments using the brain organoids revealed the impact of non-Brazilian and Brazilian Zika strains on the dividing progenitor cells (Qian et al., 2016; Trujillo and Moutri, 2018). It became clear that the virus was preferentially attracted to the dividing neural progenitor cells, including the Integrin $\alpha\nu\beta5$ complex, due to the presence of a set of exclusively expressed membrane receptors and led to cell death (Vazquez and Jurado, 2020; Wang et al., 2020; Zhu et al., 2020).

Evidence for specific mutations such as the S139N on the viral polyprotein, in the circulating Brazilian ZIKV has emerged (Yuan et al., 2017), but it is unclear whether these variants were responsible for the traumatic phenotypes seen in CZS. The human brain organoid model is also a valuable asset to rapidly repurpose the drugs that could prevent infection (Xu et al., 2016) or block viral replication and eventual vertical transmission (Mesci et al., 2018).

Immune and Inflammatory Mechanisms

The immune and inflammatory responses in the pathogenesis of the ZIKV are of particular relevance. ZIKV activates AXL signalling, which suppresses the response of the innate immune system (Mlakar et al., 2016). The ZIKV-Human Interactome Map pointed out that the ZIKV infection modulates 27% of the signalling pathways of the immune system (Gurumayum et al., 2018).

Different studies suggest a critical role of pro-inflammatory cytokines in the pathogenesis of infection by ZIKV. Viral transmission from the mother to the foetus occurs through the placenta, which induces the production of interferon type I and pro-inflammatory cytokines, resulting in increased expression of the antiviral genes and neuroinflammation in the brains of newborns (Vermillion et al., 2017). Interferon type I is a possible mediator of the pregnancy complications, such as spontaneous abortions and growth restriction in mice (Lawrence et al., 2019). Expression of the cytokines IL-1β and TNF- α is significantly increased in the neural progenitor cells in mice with ZIKV and human fibroblast cells as an antiviral response to ZIKV (Shao et al., 2016). Other factors with increased levels after ZIKV infection indicate greater recruitment of inflammatory cells, which act to eliminate the virus but exacerbate neuroinflammation (Foo et al., 2018).

In line with this, there is now emerging evidence that both the progression and clinical outcomes of Zika infection are closely associated with glial cells (Greenhalgh et al., 2020; Quincozes-Santos et al., 2021). Glial cells are essential for brain development

and homeostasis (Greenhalgh et al., 2020). Glial cells can also participate in neuronal migration, potentially contributing to the development of CZS. Although microglial cells can adopt the inflammatory phenotype to exert neuroprotective functions (Augusto-Oliveira et al., 2021), their persistent activation can be associated with chronic neuroinflammation. This potential event can link Zika infection both to microcephaly and to neurodegenerative/neuropsychiatric diseases in adults (Beysda-Silva et al., 2020). ZIKV can also affect the immunological and oxidative responses associated with astrocytes (Ledur et al., 2020). Moreover, ZIKV was able to replicate in an experimental model of adult brain tissue (Figueiredo et al., 2019), as well as affected neuron-glia communication in the hippocampus (Bobermin et al., 2020), suggesting that neurological consequences in Zika-infected adults need more studies and clinical observations. By understanding the interaction among neurons and glial cells, preventive/therapeutic strategies may emerge.

Molecular Markers of Potential Clinical Outcomes

Although research on ZIKV infection is intense, we are still far from understanding the molecular puzzle that results in known clinical phenotypes promoted by the infection. Among those already described outcomes are microcephaly, epilepsy, hearing abnormalities, ocular injury and arthrogryposis (Pierson and Diamond, 2018; Walker et al., 2019). In this sense, many insights on molecular basis of pathological conditions have been made, describing inflammation, immuno-modulation, oxidative stress and signaling pathways implicated in ZIKVinduced neural alterations. These alterations were observed both in vitro and *in vivo* experimental models (Tang et al., 2016; Zhang et al., 2016; Garcez et al., 2017; Hu et al., 2017; McGrath et al., 2017; Tiwari et al., 2017; Nem de Oliveira Souza et al., 2018; Scaturro et al., 2018; Strange et al., 2018; Walker et al., 2019).

High-throughput analyses, such as genomics, transcriptomics, and proteomics, provide insights into the molecular mechanisms and metabolic pathways and can reveal potential targets for the development of new strategies for early diagnosis and therapeutic interventions (Scaturro et al., 2018). Most of the studies integrating systems biology highlight that the neurological phenotypes caused by ZIKV may be associated with 1) downregulation of genes related to neurological development; 2) upregulation of genes related to the inflammatory response; 3) correlation of genes/proteins altered by ZIKV that are also affected in brain malformations and neurological diseases, or upregulation of genes involved with apoptosis 4) (Supplementary Table S4).

Due to the strong neurotropism of ZIKV, it is clear to assume that the infection may leave footprints, that are being molecularly related to neurological diseases (Adams-Waldorf et al., 2018; Platt et al., 2018; Beys-da-Silva et al., 2019, 2020). Here, we reviewed all differentially expressed genes (DEGs) identified in both *in vivo* and *in vitro* models available up to date in ZIKAVID database (Rosa et al., 2020). A gene is considered differentially expressed if there is a statistically significant difference in expression level between two experimental groups. Further, these DEGs were manually checked for potential assignment to molecular markers of known clinical phenotypes of ZIKV infection, and the most frequent neurodegenerative diseases and neuropsychiatric diseases, as observed in **Figure 6**.

These DEGs were checked for potential assignment to molecular markers of the already known clinical phenotypes of ZIKV infection available at MalaCards human disease database (Rappaport et al., 2014) (**Figure 6A**). The same approach was also used for the most frequent neurodegenerative and neuropsychiatric diseases in global population (**Figure 6B**). This comparison reveals specific molecular markers of ZIKV infection linked to associated pathologies giving further insights of the potential long-term effects of ZIKV infection and risks of clinical consequences in other exposed populations, such as youth and adults, that have been neglected in clinical follow-ups.

Among diseases already associated with ZIKV infection, microcephaly, the first and most dramatic condition detected in ZIKV outbreak in Brazil in 2015, presented the highest number of genes assigned, followed by epilepsy, demyelinating, and encephalitis (Figure 6A). For microcephaly, 21 elite genes out of 248 assigned were found. Elite genes are those likely to be associated with causing the disease, since their gene-disease associations are supported by manually curated and trustworthy sources (Rappaport et al., 2014). Clinical evidences have shown that ZIKV may result in encephalitis and other myelitis, attesting our results (Muñoz et al., 2016; Soares et al., 2016; Da Silva et al., 2017; Pereira et al., 2017; Tolosa et al., 2017; Capasso et al., 2019). As previously observed by Lannuzel et al. (2019), long-term sequelae were frequenting in children and adult patients from ZIKV-outbreak in Guadeloupe and Martinique islands. They identified not only Guillain-Barré syndrome (GBS), but other disorders involving both, central and peripheral nervous system, as encephalitis or encephalomyelitis, in addition to nerve palsies. Interestingly, GBS presented the lowest number of genes assigned. GBS presents only 20 genes identified in MalaCards database, what might explain the low number of markers assigned, corresponding to 30% of all genes for this disease, that have its incidence increased after ZIKV outbreak (Walteros et al., 2019). In this way, the set of molecular markers linked to infection in these associated pathologies can be very helpful to build the specific molecular scenario triggered by ZIKV. Among these markers, we can highlight genes associated with the pathophysiological mechanisms of the CZS and clinical neurological outcomes, as well as common signatures that control the functionality of neural cells, including PTEN, SLC2A1, SCN1A, MAP2K1, MAP1B, COMT, SLC2A3, APP, PPARGC1A, CDKL5, among others.

The number of clinical outcomes and associated pathologies linked to ZIKV infection has been increased rapidly, and still remains to be stablished. According to this, the review of molecular markers of diseases found as DEGs in ZIKV patients and experimental models are important to reveal unknown clinical phenotypes, especially those that might be happening later in life. These molecular clues employed in the seeking for new clinical associations might help to predict some neurological diseases, mainly those difficult of early recognition such as Alzheimer's disease (AD). The host altered gene expression as consequence of infection might molecularly trigger dramatic diseases, as pinpointed here. Among viral infections, the human immunodeficiency virus (HIV) was already associated to dementia (Major et al., 2000); herpes simplex virus (HSV) may be a trigger for autism (Wadman, 2017), and other human herpesviruses (HV) were previously associated with neurodegenerative diseases, such as AD and multiple sclerosis (Hogestyn et al., 2018). Since ZIKV has become a health problem only after the recent outbreaks few years ago, currently, the lack of information about its long-term effects is considered one of the main concerns (Adams-Waldorf et al., 2018; Beys-da-Silva et al., 2019; Beys-da-Silva et al., 2020; Walker et al., 2019).

The association of ZIKV to other neurological manifestations have also been described and suggested, beyond that observed in congenital Zika syndrome (Lebov et al., 2018; Beys-da-Silva et al., 2019; 2020; Bobermin et al., 2020). Molecularly, according to the review of DEGs in ZIKV infection, other brain diseases can be potentially linked to virus exposure (Figure 6B). Among of them, Schizophrenia and autism presented the highest number of matched genes in the neuropsychiatric category, followed by bipolar disorder and major depressive disorder, all of them assigning 40-50% of all markers for each disease. Autism is one phenotype that was postulated as a potential clinical outcome in ZIKV, due to its molecular impact (Vianna et al., 2018; Beys-da-Silva et al., 2019). Recently a cohort analyzed in an in utero exposed children has presented 2.1% of individuals diagnosed with autism (Nielsen-Saines et al., 2019). Although the limitations of this cited report cannot ensure that ZIKV infection is responsible for the disease, our group reported a child diagnosed with autism presented the exposure to ZIKV in utero as the only abnormality among all known molecular and genetic causes for autism (Santi et al., 2021). Amyotrophic lateral sclerosis (ALS) and AD have presented an expressive number of genes in the neurodegenerative diseases group, followed by Parkinson's disease (PD) and multiple sclerosis (Figure 6B). For ALS, elite genes such as ANG, ANXA11 and ATXN2 have been correlated with familial and sporadic forms of this disease. Moreover, changes in C9orf72 gene are the most commonly known cause of ALS, and it controls glutamate transporters that are associated with the pathogenesis of the ALS (Fomin et al., 2018). In addition, for autism, one of the elite genes assigned is PTEN that can predict deficits in working memory and process new information slowly (Busch et al., 2019). The APP and PLAU genes, elite genes in MalaCards database for AD, are classically associated with the pathogenesis of AD. PLAU is also linked to other aged-related diseases. In this sense, ZIKV may accelerate the progression of cognitive decline in adult or elderly population. Concerning Parkinson's disease (PD) elite genes assigned to ZIKV infection DEGs, such as ATXN2, GBA, MAPT, and SNCAIP, might synergistically act to influence the onset of this disease after ZIKV exposure (Pascale et al., 2016; Beys-da-Silva et al., 2020). It is important to note that the total number of genes can change several neurochemical parameters that will be able to contribute to other clinical symptoms associated with

neurodegenerative/neuropsychiatric diseases. In this context, schizophrenia that is a complex disorder involving dysregulation of multiple pathways in its pathophysiology showed COMT as an elite gene, as well as ACHE, C9orf72, and BDNF in correlated genes, and all of them are crucial for neurotransmitter systems, which are strongly altered in this disease. A more expressive number of genes, including elite genes, were found in pathologies not yet associated. Not surprisingly, ZIKV infection has being associated to other complex diseases, such as dementia, PD, and schizophrenia in different models and reports (Adams-Waldorf et al., 2018; Platt et al., 2018; Beys-da-Silva et al., 2019; Beys-da-Silva et al., 2020). Recently, it was suggested that ZIKV exposure could lead to severe neuropathological complications in patients with preexisting condition, such as multiple sclerosis (Alves-Leon et al., 2019). However, these consequences could be caused directly by virus or host immune response, and this need to be further evaluated (Souza et al., 2019).

The alert on the molecular markers and potential pathologies above, make clear the relevance on monitoring, not only those infants exposed *in utero*, but other groups infected by the virus, such as children, adults and the elderly. This reinforces the importance of maintaining the surveillance of individuals ZIKV-exposed for long-term outcomes. Therefore, in view of the molecular markers pinpointed and potential association of ZIKV infection with diseases that may appear in future, the review of these data not only indicates the relevance of clinical follow-up of these patients, but also lists genes that could be analyzed in specific cohorts.

Cofactors in CZS Development

It is still a question of how CZS is modulated by various cofactors, from genetic predisposition to environmental difference, that could interfere with multiple stages of the infection process (Barbeito-Andrés et al., 2018; Caires-Júnior et al., 2018). Neural stem cells derived from the iPSCs from discordant affected dizygotic twins showed that ZIKV replicates significantly more in the cell culture of the microcephalic patients, and their genetic profile revealed that differential susceptibility to ZIKV is related to multiple genes or epigenetic mechanisms (Caires-Júnior et al., 2018).

Similarly, the environmental elements could enhance the ZIKV neurotoxicity. The highest prevalence of CZS is in Northeast Brazil, where seasonal drought periods favors harmful cyanobacteria blooms (de Oliveira et al., 2017). Saxitoxin, a toxin produced by cyanobacteria, has been shown to enhance the cell death associated with ZIKV in both brain organoids and mice (Pedrosa et al., 2020). Additionally, the Northeast region has higher rates of malnutrition than other regions of Brazil (de Oliveira et al., 2017; Barbeito-Andrés et al., 2020). Protein malnutrition is known to be critical for the maturation of the immune cells. Immunocompetent pregnant mice fed with protein restriction when infected showed a significantly higher load of ZIKV in comparison to controls, enhanced placental damage, and microcephalic offspring. Folic acid has been shown to prevent placental and brain injuries caused by ZIKV in human cells and a mouse model (Simanjuntak et al., 2020).

Moreover, epidemiological data showed that poverty is correlated with the incidence of microcephaly associated with ZIKV, and this involves a lack of proper sanitation, water hoarding by poorer families leading to the spread of the mosquito vector, working outdoors, demanding access to health care, and poor nutrition (Caires-Júnior et al., 2018).

CONCLUDING REMARKS

As of July 2019, a total of 87 countries and territories had evidence of autochthonous mosquito-borne transmission of Zika virus (ZIKV), and 31 countries reported cases of microcephaly/CZS. The incidence of ZIKV infection in the Americas peaked in 2016 and declined thereafter. The Pan American Health Organization (PAHO/WHO) counted 864,543 cumulative cases from 2015–2020 in the Americas region, and Brazil had the highest number of cases (Bailey and Ventura, 2018). There is no vaccine available to prevent ZIKV infection or effective antiviral treatment. A review in the Cochrane Library database performed in March 2021 identified 22 trials for the Zika vaccine, but none are commercially available yet (Cunha et al., 2020). Therefore, preventive measures at the community level, such as individual measures, are the key to reducing its impact.

CZS encompasses a broad range of sensorimotor impairments with multiple health and social effects. Therefore, comprehensive care for the child and family requires multidisciplinary involvement in undertaking the holistic needs assessment. Many of the therapies are the same as those for cerebral palsy, and it is imperative to engage and support families/caregivers of children with CZS who are chronically disabled, requiring multifaceted treatments. Multisensory integration of vision-specific proprioceptive stimuli and auditory, motor, and cognitive functions plays an essential role in improving child's skills and quality of life. They should be included in a psychosocial group, and a strategy should be implemented to improve the caregivers' psychosocial and physical health (Diniz et al., 2020).

Different organizations have published good guidelines for the treatment and care of children with CZS (Adebanjo et al., 2017). However, we should take into account that the majority of the countries with the highest prevalence of CZS are those with the highest social disparities and poverty rates. In Brazil, as in other Latin American countries, the lack of information and poor access to family planning associated with the criminalization of abortion even in cases of congenital malformations contributed to a disproportionately heavier burden on more impoverished families and geographic asymmetries in birth prevalences of CZS (Cunha et al., 2020; Diniz et al., 2020). The same inequality is also reflected in the access to care for the affected families. Northeast Brazil had the highest number of affected children with a shortage of specialized professionals, mostly concentrated in the capital cities (Peiter et al., 2020). The distances between the families' residence to the health care providers often create difficult displacements associated with physical and mental distress. The burden for the family of caring for an affected child is also financial since it can even cause the inability to work of the mother/caregiver and the loss of a job and has heavy consequences on their mental health and quality of life (Peiter et al., 2020).

In rehabilitation, the International Classification of Functioning, Disability and Health (ICF) includes perceptions of parents and caregivers regarding the issues for their children with CZS. Parents/caregivers highlighted the importance of environmental factors and motor function for their children with CZS. The use of the ICF as a guide for this therapeutic planning enables a holistic framework for considering perspectives that extend beyond the issues with body functions and structures for children with CZS (Campos et al., 2020). Similarly, some researchers have stressed the importance of considering CZS in the framework of a "social model of disability", changing the focus from the biomedical-only approach to include deeper perspectives from the families involved, building more horizontal relationships between the health services and patients/families and stronger involvement from governments (Mendes et al., 2020).

Finally, our review encompasses 6 years of follow-up from the first case reported in the literature, and the possible behavioral and cognitive development of the children presently classified as unaffected or mildly affected is still unknown.

AUTHOR CONTRIBUTIONS

All authors contributed equally in literature search, data collection, data interpretation and writing, and the manuscript was built with the contributions from authors' expertise in the following categories: Clinical aspects: MC, LS-F, AP, VL, AG-A, HL, LV, CV, LF, CS, ML, AA, and MV; Experimental studies: LS, WB-d-S, RL, AQ-S, JG, PPG, JG, TK, FV, DS, LF, and CP. LS-F, MC, and AG-A have written the final version which was reviewed and commented by all authors.

ACKNOWLEDGMENTS

The authors acknowledge funding by grants from the National Institute of Population Medical Genetics—INAGEMP—Brazilian National Research Council (CNPq), CAPES—Coordenação de Aperfeiçoamento de Pessoal de Nível Superior, Brazil; FIPE-HCPA—Fundo de Incentivo à Pesquisa do Hospital de Clinicas de Porto Alegre, Fundação de Amparo à Pesquisa e Inovação do Espírito Santo—FAPES; and DECIT—Ministry of Health, Brazil.

SUPPLEMENTARY MATERIAL

The Supplementary Material for this article can be found online at: https://www.frontiersin.org/articles/10.3389/fgene.2022.758715/full#supplementary-material

REFERENCES

- Abtibol-Bernardino, M. R., de Almeida Peixoto, L. d. F. A., de Oliveira, G. A., de Almeida, T. F., Rodrigues, G. R. I., Otani, R. H., et al. (2020). Neurological Findings in Children without Congenital Microcephaly Exposed to Zika Virus In Utero: A Case Series Study. Viruses 12 (11), 1335. doi:10.3390/v12111335
- Adams Waldorf, K. M., Stencel-Baerenwald, J. E., Kapur, R. P., Studholme, C., Boldenow, E., Vornhagen, J., et al. (2016). Fetal Brain Lesions after Subcutaneous Inoculation of Zika Virus in a Pregnant Nonhuman Primate. *Nat. Med.* 22, 1256–1259. doi:10.1038/nm.4193
- Adams-Waldorf, K. M., Olson, E. M., Nelson, B. R., Little, M.-T. E., and Rajagopal, L. (2018). The Aftermath of Zika: Need for Long-Term Monitoring of Exposed Children. *Trends Microbiology* 26 (9), 729–732. doi:10.1016/j.tim.2018.05.011
- Adebanjo, T., Godfred-Cato, S., Viens, L., Fischer, M., Staples, J. E., Kuhnert-Tallman, W., et al. (2017). Update: Interim Guidance for the Diagnosis, Evaluation, and Management of Infants with Possible Congenital Zika Virus Infection - United States, October 2017. MMWR Morb Mortal Wkly Rep. 66 (41), 1089–1099. doi:10.15585/mmwr.mm6641a1
- Ades, A. E., Brickley, E. B., Alexander, N., Brown, D., Jaenisch, T., Miranda-Filho, D. d. B., et al. (2020). Zika Virus Infection in Pregnancy: a Protocol for the Joint Analysis of the Prospective Cohort Studies of the ZIKAlliance, ZikaPLAN and ZIKAction Consortia. *BMJ open* 10 (12), e035307. doi:10.1136/bmjopen-2019-035307
- Alarcon, A., Martinez-Biarge, M., Cabañas, F., Hernanz, A., Quero, J., and Garcia-Alix, A. (2013). Clinical, Biochemical, and Neuroimaging Findings Predict Long-Term Neurodevelopmental Outcome in Symptomatic Congenital Cytomegalovirus Infection. J. Pediatr. 163 (3), 828–834. doi:10.1016/j.jpeds.2013.03.014
- Alves, L. V., Paredes, C. E., Silva, G. C., Mello, J. G., and Alves, J. G. (2018). Neurodevelopment of 24 Children Born in Brazil with Congenital Zika Syndrome in 2015: a Case Series Study. *BMJ open* 8 (7), e021304. doi:10. 1136/bmjopen-2017-021304
- Alves-Leon, S. V., Lima, M. d. R., Nunes, P. C. G., Chimelli, L. M. C., Rabelo, K., Nogueira, R. M. R., et al. (2019). Zika Virus Found in Brain Tissue of a Multiple Sclerosis Patient Undergoing an Acute Disseminated Encephalomyelitis-like Episode. *Mult. Scler.* 25 (3), 427–430. doi:10.1177/1352458518781992
- Andrade, L. M., Baker Meio, M. D., Gomes, S. C., Jr, Souza, J. P., Figueiredo, M. R., Costa, R. P., et al. (2021). Language Delay Was Associated with a Smaller Head Circumference at Birth in Asymptomatic Infants Prenatally Exposed to the Zika Virus. Acta Paediatr. 110, 2375–2381. doi:10.1111/apa.15878
- Aragao, M. F. V. V., Holanda, A. C., Brainer-Lima, A. M., Petribu, N. C. L., Castillo, M., van der Linden, V., et al. (2017). Nonmicrocephalic Infants with Congenital Zika Syndrome Suspected Only after Neuroimaging Evaluation Compared with Those with Microcephaly at Birth and Postnatally: How Large Is the Zika Virus "Iceberg"? AJNR Am. J. Neuroradiol 38 (7), 1427–1434. doi:10.3174/ajnr.A5216
- Augusto-Oliveira, M., Arrifano, G. P., Delage, C. I., Tremblay, M. È., Crespo-Lopez, M. E., and Verkhratsky, A. (2022). Plasticity of Microglia. *Biol. Rev.* 97 (1), 217–250. doi:10.1111/brv.12797
- A. Ventura, P., C. Lage, M.-L., L. de Carvalho, A., S. Fernandes, A., B. Taguchi, T., and Nascimento-Carvalho, C. M. (2020). Early Gross Motor Development Among Brazilian Children with Microcephaly Born Right after Zika Virus Infection Outbreak. J. Dev. Behav. Pediatr. 41 (2), 134–140. doi:10.1097/DBP. 000000000000722
- Bailey, D. B., Jr, and Ventura, L. O. (2018). The Likely Impact of Congenital Zika Syndrome on Families: Considerations for Family Supports and Services. *Pediatrics* 141 (Suppl. 2), S180–S187. doi:10.1542/peds.2017-2038G
- Barbeito-Andrés, J., Pezzuto, P., Higa, L. M., Dias, A. A., Vasconcelos, J. M., Santos, T. M. P., et al. (2020). Congenital Zika Syndrome Is Associated with Maternal Protein Malnutrition. *Sci. Adv.* 6 (2), eaaw6284. doi:10.1126/sciadv.aaw6284
- Barbeito-Andrés, J., Schuler-Faccini, L., and Garcez, P. P. (2018). Why Is Congenital Zika Syndrome Asymmetrically Distributed Among Human Populations? *Plos Biol.* 16 (8), e2006592. doi:10.1371/journal.pbio.2006592
- Baud, D., Gubler, D. J., Schaub, B., Lanteri, M. C., and Musso, D. (2017). An Update on Zika Virus Infection. *The Lancet* 390 (10107), 2099–2109. doi:10.1016/ S0140-6736(17)31450-2
- Beys-da-Silva, W. O., Quincozes-Santos, A., Tureta, E. F., Rosa, R. L., Berger, M., Bobermin, L. D., et al. (2020). Association between Zika Virus and Future Neurological Diseases. J. Neurol. Sci. 409, 116617. doi:10.1016/j.jns.2019.116617

- Beys-da-Silva, W. O., Rosa, R. L., Santi, L., Berger, M., Park, S. K., Campos, A. R., et al. (2019). Zika Virus Infection of Human Mesenchymal Stem Cells Promotes Differential Expression of Proteins Linked to Several Neurological Diseases. *Mol. Neurobiol.* 56 (7), 4708–4717. doi:10.1007/s12035-018-1417-x
- Blackmon, K., Waechter, R., Landon, B., Noël, T., Macpherson, C., Donald, T., et al. (2020). Epilepsy Surveillance in Normocephalic Children with and without Prenatal Zika Virus Exposure. *Plos Negl. Trop. Dis.* 14 (11), e0008874. doi:10. 1371/journal.pntd.0008874
- Bobermin, L. D., Quincozes-Santos, A., Santos, C. L., Varela, A. P. M., Teixeira, T. F., Wartchow, K. M., et al. (2020). Zika Virus Exposure Affects Neuron-Glia Communication in the Hippocampal Slices of Adult Rats. *Sci. Rep.* 10 (1), 21604. doi:10.1038/s41598-020-78735-y
- Brasil, P., Brasil, J. P., Jr, Moreira, M. E., Ribeiro Nogueira, R. M., Damasceno, L., Wakimoto, M., et al. (2016). Zika Virus Infection in Pregnant Women in Rio de Janeiro. N. Engl. J. Med. 375 (24), 2321–2334. doi:10.1056/ NEJMoa1602412
- Busch, R. M., Srivastava, S., Srivastava, S., Hogue, O., Frazier, T. W., Klaas, P., et al. (2019). Neurobehavioral Phenotype of Autism Spectrum Disorder Associated with Germline Heterozygous Mutations in PTEN. *Transl Psychiatry* 9 (1), 253. doi:10.1038/s41398-019-0588-1
- Caires-Júnior, L. C., Goulart, E., Melo, U. S., Araujo, B. H. S., Alvizi, L., Soares-Schanoski, A., et al. (2018). Discordant Congenital Zika Syndrome Twins Show Differential *In Vitro* Viral Susceptibility of Neural Progenitor Cells. *Nat. Commun.* 9 (1), 475. doi:10.1038/s41467-017-02790-9
- Campos, T. N. C., Schiariti, V., Gladstone, M., Melo, A., Tavares, J. S., Magalhães, A. G., et al. (2020). How Congenital Zika Virus Impacted My Child's Functioning and Disability: a Brazilian Qualitative Study Guided by the ICF. BMJ open 10 (12), e038228. doi:10.1136/bmjopen-2020-038228
- Capasso, A., Ompad, D. C., Vieira, D. L., Wilder-Smith, A., and Tozan, Y. (2019). Incidence of Guillain-Barré Syndrome (GBS) in Latin America and the Caribbean before and during the 2015-2016 Zika Virus Epidemic: A Systematic Review and Meta-Analysis. *Plos Negl. Trop. Dis.* 13 (8), e0007622. doi:10.1371/journal.pntd.0007622
- Cardona-Ospina, J. A., Zapata, M. F., Grajales, M., Arias, M. A., Grajales, J., Bedoya-Rendón, H. D., et al. (2021). Physical Growth and Neurodevelopment of a Cohort of Children after 3.5 Years of Follow-Up from Mothers with Zika Infection during Pregnancy-Third Report of the ZIKERNCOL Study. J. Trop. Pediatr. 67 (2), fmab032. doi:10.1093/tropej/fmab032
- Cardoso, T. F., Jr, Santos, R. S. d., Corrêa, R. M., Campos, J. V., Silva, R. d. B., Tobias, C. C., et al. (2019). Congenital Zika Infection: Neurology Can Occur without Microcephaly. Arch. Dis. Child. 104 (2), 199–200. doi:10.1136/ archdischild-2018-314782
- Carvalho, A., Brites, C., Mochida, G., Ventura, P., Fernandes, A., Lage, M. L., et al. (2019). Clinical and Neurodevelopmental Features in Children with Cerebral Palsy and Probable Congenital Zika. *Brain Develop.* 41 (7), 587–594. doi:10. 1016/j.braindev.2019.03.005
- Cavalcante, T. B., Ribeiro, M. R. C., Sousa, P. d. S., Costa, E. d. P. F., Alves, M. T. S. S. d. B. e., Simões, V. M. F., et al. (2021). Congenital Zika Syndrome: Growth, Clinical, and Motor Development Outcomes up to 36 Months of Age and Differences According to Microcephaly at Birth. *Int. J. Infect. Dis.* 105, 399–408. doi:10.1016/j.ijid.2021.02.072
- Cavalheiro, S., Lopez, A., Serra, S., Da Cunha, A., da Costa, M. D. S., Moron, A., et al. (2016). Microcephaly and Zika Virus: Neonatal Neuroradiological Aspects. *Childs Nerv Syst.* 32 (6), 1057–1060. doi:10.1007/s00381-016-3074-6
- Cugola, F. R., Fernandes, I. R., Russo, F. B., Freitas, B. C., Dias, J. L. M., Guimarães, K. P., et al. (2016). The Brazilian Zika Virus Strain Causes Birth Defects in Experimental Models. *Nature* 534, 267–271. doi:10.1038/nature18296
- Cunha, L. S., Medeiros, W. R., Lima Junior, F. A. V., and Pereira, S. A. (2020). Relação dos indicadores de desigualdade social na distribuição espacial dos casos de Zika Vírus. *Ciênc. Saúde Coletiva* 25 (5), 1839–1850. doi:10.1590/1413-81232020255.34642019
- da Silva, I. R. F., Frontera, J. A., Bispo de Filippis, A. M., and Nascimento, O. J. M. d.RIO-GBS-ZIKV Research Group (2017). Neurologic Complications Associated with the Zika Virus in Brazilian Adults. *JAMA Neurol.* 74 (10), 1190–1198. doi:10.1001/jamaneurol.2017.1703
- de Araújo, T. V. B., Ximenes, R. A. d. A., Miranda-Filho, D. d. B., Souza, W. V., Montarroyos, U. R., de Melo, A. P. L., et al. (2018). Association between Microcephaly, Zika Virus Infection, and Other Risk Factors in Brazil: Final

Report of a Case-Control Study. Lancet Infect. Dis. 18 (3), 328-336. doi:10.1016/ S1473-3099(17)30727-2

- de Fatima Vasco Aragao, M., van der Linden, V., Brainer-Lima, A. M., Coeli, R. R., Rocha, M. A., Sobral da Silva, P., et al. (2016). Clinical Features and Neuroimaging (CT and MRI) Findings in Presumed Zika Virus Related Congenital Infection and Microcephaly: Retrospective Case Series Study. *Bmj* 353, i1901. doi:10.1136/bmj.i1901
- de Oliveira, W. K., de França, G. V. A., Carmo, E. H., Duncan, B. B., de Souza Kuchenbecker, R., and Schmidt, M. I. (2017). Infection-related Microcephaly after the 2015 and 2016 Zika Virus Outbreaks in Brazil: a Surveillance-Based Analysis. *The Lancet* 390 (10097), 861–870. doi:10.1016/S0140-6736(17)31368-5
- de Paula Freitas, B., de Oliveira Dias, J. R., Prazeres, J., Sacramento, G. A., Ko, A. I., Maia, M., et al. (2016). Ocular Findings in Infants with Microcephaly Associated with Presumed Zika Virus Congenital Infection in Salvador, Brazil. *JAMA Ophthalmol.* 134 (5), 529–535. doi:10.1001/jamaophthalmol.2016.0267
- de Paula Freitas, B., Ko, A. I., Khouri, R., Mayoral, M., Henriques, D. F., Maia, M., et al. (2017a). Glaucoma and Congenital Zika Syndrome. *Ophthalmology* 124 (3), 407–408. doi:10.1016/j.ophtha.2016.10.004
- de Paula Freitas, B., Zin, A., Ko, A., Maia, M., Ventura, C. V., and Belfort, R., Jr (2017b). Anterior-Segment Ocular Findings and Microphthalmia in Congenital Zika Syndrome. *Ophthalmology* 124 (12), 1876–1878. doi:10.1016/j.ophtha. 2017.06.009
- Del Campo, M., Feitosa, I. M. L., Ribeiro, E. M., Horovitz, D. D. G., Pessoa, A. L. S., França, G. V. A., et al. (2017). The Phenotypic Spectrum of Congenital Zika Syndrome. Am. J. Med. Genet. 173 (4), 841–857. doi:10.1002/ajmg.a.38170
- Deng, Y.-Q., Zhang, N.-N., Li, X.-F., Wang, Y.-Q., Tian, M., Qiu, Y.-F., et al. (2017). Intranasal Infection and Contact Transmission of Zika Virus in guinea Pigs. *Nat. Commun.* 8, 1648. doi:10.1038/s41467-017-01923-4
- Diniz, D., Ali, M., Ambrogi, I., and Brito, L. (2020). Understanding Sexual and Reproductive Health Needs of Young Women Living in Zika Affected Regions: a Qualitative Study in Northeastern Brazil. *Reprod. Health* 17 (1), 22. doi:10. 1186/s12978-020-0869-4
- Einspieler, C., Utsch, F., Brasil, P., Panvequio Aizawa, C. Y., Peyton, C., Hydee Hasue, R., et al. (2019). Association of Infants Exposed to Prenatal Zika Virus Infection with Their Clinical, Neurologic, and Developmental Status Evaluated via the General Movement Assessment Tool. *JAMA Netw. Open* 2 (1), e187235. doi:10.1001/jamanetworkopen.2018.7235
- Faiçal, A. V., de Oliveira, J. C., Oliveira, J. V. V., de Almeida, B. L., Agra, I. A., Alcantara, L. C. J., et al. (2019). Neurodevelopmental Delay in Normocephalic Children with In Utero Exposure to Zika Virus. *bmjpo* 3 (1), e000486. doi:10. 1136/bmjpo-2019-000486
- Familiar, I., Boivin, M., Magen, J., Azcorra, J. A., Phippen, C., Barrett, E. A., et al. (2021). Neurodevelopment Outcomes in Infants Born to Women with Zika Virus Infection during Pregnancy in Mexico. *Child. Care Health Dev.* 47 (3), 311–318. doi:10.1111/cch.12842
- Faria, A. d. O. P. d., Miterhof, M. E. V. d. C. R., Vianna, R. A. d. O., Carvalho, F. R., Dalcastel, L. A. B., Oliveira, S. A. d., et al. (2020). Audiological Findings in Children Suspected to Have Been Exposed to the Zika Virus in the Intrauterine Period. Otology & neurotology 41 (7), e848–e853. doi:10.1097/MAO.00000000002704
- Fernandez, M. P., Parra Saad, E., Ospina Martinez, M., Corchuelo, S., Mercado Reyes, M., Herrera, M. J., et al. (2017). Ocular Histopathologic Features of Congenital Zika Syndrome. *JAMA Ophthalmol.* 135 (11), 1163–1169. doi:10. 1001/jamaophthalmol.2017.3595
- Figueiredo, C. P., Barros-Aragão, F. G. Q., Neris, R. L. S., Frost, P. S., Soares, C., Souza, I. N. O., et al. (2019). Zika Virus Replicates in Adult Human Brain Tissue and Impairs Synapses and Memory in Mice. *Nat. Commun.* 10 (1), 3890. doi:10. 1038/s41467-019-11866-7
- Fomin, V., Richard, P., Hoque, M., Li, C., Gu, Z., Fissore-O'Leary, M., et al. (2018). The C9ORF72 Gene, Implicated in Amyotrophic Lateral Sclerosis and Frontotemporal Dementia, Encodes a Protein that Functions in Control of Endothelin and Glutamate Signaling. Mol. Cel Biol 38 (22), e00155–18. doi:10.1128/MCB.00155-18
- Foo, S.-S., Chen, W., Chan, Y., Lee, W.-S., Lee, S.-A., Cheng, G., et al. (2018). Biomarkers and Immunoprofiles Associated with Fetal Abnormalities of ZIKV-Positive Pregnancies. JCI Insight 3 (21), e124152. doi:10.1172/jci.insight.124152
- França, G. V. A., Schuler-Faccini, L., Oliveira, W. K., Henriques, C. M. P., Carmo, E. H., Pedi, V. D., et al. (2016). Congenital Zika Virus Syndrome in Brazil: a Case Series of the First 1501 Livebirths with Complete Investigation. *The Lancet* 388 (10047), 891–897. doi:10.1016/S0140-6736(16)30902-3

- Frota, L. M. d. C. P., Sampaio, R. F., Miranda, J. L., Brasil, R. M. C., Gontijo, A. P. B., Mambrini, J. V. d. M., et al. (2020). Children with Congenital Zika Syndrome: Symptoms, Comorbidities and Gross Motor Development at 24 Months of Age. *Heliyon* 6 (6), e04130. doi:10.1016/j.heliyon.2020.e04130
- Garcez, P. P., Loiola, E. C., Madeiro da Costa, R., Higa, L. M., Trindade, P., Delvecchio, R., et al. (2016). Zika Virus Impairs Growth in Human Neurospheres and Brain Organoids. *Science* 352 (6287), 816–818. doi:10. 1126/science.aaf6116
- Garcez, P. P., Nascimento, J. M., de Vasconcelos, J. M., Madeiro da Costa, R., Delvecchio, R., Trindade, P., et al. (2017). Zika Virus Disrupts Molecular Fingerprinting of Human Neurospheres. Sci. Rep. 7, 40780. doi:10.1038/srep40780
- Gerzson, L. R., de Almeida, C. S., Silva, J. H. d., Feitosa, M. M. A., de Oliveira, L. N., and Schuler-Faccini, L. (2020). Neurodevelopment of Nonmicrocephalic Children, after 18 Months of Life, Exposed Prenatally to Zika Virus. J. Child. Neurol. 35 (4), 278–282. doi:10.1177/0883073819892128
- Gouvea, L. A., Martins, M., Vivacqua, D., Rosseto, J., Lima, G., Frota, A. C., et al. (2021). Complications and Sequelae in Patients with Congenital Microcephaly Associated with Zika Virus Infection: Two-Year Follow-Up. *J. Child. Neurol.* 36 (7), 537–544. doi:10.1177/0883073820983163
- Grant, R., Fléchelles, O., Tressières, B., Dialo, M., Elenga, N., Mediamolle, N., et al. (2021). In Utero Zika Virus Exposure and Neurodevelopment at 24 Months in Toddlers Normocephalic at Birth: a Cohort Study. *BMC Med.* 19 (1), 12. doi:10. 1186/s12916-020-01888-0
- Greenhalgh, A. D., David, S., and Bennett, F. C. (2020). Immune Cell Regulation of Glia during CNS Injury and Disease. *Nat. Rev. Neurosci.* 21 (3), 139–152. doi:10. 1038/s41583-020-0263-9
- Gurumayum, S., Brahma, R., Naorem, L. D., Muthaiyan, M., Gopal, J., and Venkatesan, A. (2018). ZikaBase: An Integrated ZIKV- Human Interactome Map Database. *Virology* 514, 203–210. doi:10.1016/j.virol.2017.11.007
- Hoen, B., Schaub, B., Funk, A. L., Ardillon, V., Boullard, M., Cabié, A., et al. (2018). Pregnancy Outcomes after ZIKV Infection in French Territories in the Americas. N. Engl. J. Med. 378 (11), 985–994. doi:10.1056/NEJMoa1709481
- Honein, M. A., Dawson, A. L., Petersen, E. E., Jones, A. M., Lee, E. H., Yazdy, M. M., et al. (2017). Birth Defects Among Fetuses and Infants of US Women with Evidence of Possible Zika Virus Infection during Pregnancy. *JAMA* 317 (1), 59–68. doi:10.1001/jama.2016.19006
- Hu, B., Huo, Y., Yang, L., Chen, G., Luo, M., Yang, J., et al. (2017). ZIKV Infection Effects Changes in Gene Splicing, Isoform Composition and IncRNA Expression in Human Neural Progenitor Cells. *Virol. J.* 14 (1), 217. doi:10. 1186/s12985-017-0882-6
- Jean, F., Stuart, A., and Tarailo-Graovac, M. (2020). Dissecting the Genetic and Etiological Causes of Primary Microcephaly. *Front. Neurol.* 11, 570830. doi:10. 3389/fneur.2020.570830
- Khaiboullina, S. F., Lopes, P., de Carvalho, T. G., Real, A. L. C. V., Souza, D. G., Costa, V. V., et al. (2019). Host Immune Response to ZIKV in an Immunocompetent Embryonic Mouse Model of Intravaginal Infection. *Viruses* 1711 (6), 558. doi:10.3390/v11060558
- Khan, K., and Khan, W. (2018). Congenital Toxoplasmosis: An Overview of the Neurological and Ocular Manifestations. *Parasitol. Int.* 67 (6), 715–721. doi:10. 1016/j.parint.2018.07.004
- Lannuzel, A., Fergé, J.-L., Lobjois, Q., Signate, A., Rozé, B., Tressières, B., et al. (2019). Long-term Outcome in neuroZika. *Neurology* 92 (21), e2406–e2420. doi:10.1212/WNL.00000000007536
- Lawrence, J. H., Sherer, M. L., Tavlarides-Hontz, P., Parcells, M. S., and Schwarz, J. M. (2019). An Investigation into the Immune Response of Cultured Neural Rat Cells Following Zika Virus Infection. J. neuroimmunology 332, 73–77. doi:10.1016/j.jneuroim.2019.04.002
- Leal, M. C., Muniz, L. F., Ferreira, T. S. A., Santos, C. M., Almeida, L. C., Van Der Linden, V., et al. (2016). Hearing Loss in Infants with Microcephaly and Evidence of Congenital Zika Virus Infection - Brazil, November 2015-May 2016. MMWR Morb. Mortal. Wkly. Rep. 65 (34), 917–919. doi:10.15585/mmwr. mm6534e3
- Lebov, J. F., Brown, L. M., MacDonald, P. D. M., Robertson, K., Bowman, N. M., Hooper, S. R., et al. (2018). Review: Evidence of Neurological Sequelae in Children with Acquired Zika Virus Infection. *Pediatr. Neurol.* 85, 16–20. doi:10. 1016/j.pediatrneurol.2018.03.001
- Ledur, P. F., Karmirian, K., Pedrosa, C. d. S. G., Souza, L. R. Q., Assis-de-Lemos, G., Martins, T. M., et al. (2020). Zika Virus Infection Leads to Mitochondrial

Failure, Oxidative Stress and DNA Damage in Human iPSC-Derived Astrocytes. Sci. Rep. 10 (1), 1218. doi:10.1038/s41598-020-57914-x

- Li, H., Saucedo-Cuevas, L., Regla-Nava, J. A., Chai, G., Sheets, N., Tang, W., et al. (2016). Zika Virus Infects Neural Progenitors in the Adult Mouse Brain and Alters Proliferation. *Cell stem cell* 19 (5), 593–598. doi:10.1016/j.stem.2016.08.005
- Linden, V., Lins, O. G., Petribu, N. C., Melo, A. C. M. G., Moore, J., Rasmussen, S. A., et al. (2019a). Diaphragmatic Paralysis: Evaluation in Infants with Congenital Zika Syndrome. *Birth defects Res.* 111 (19), 1577–1583. doi:10.1002/bdr2.1597
- Lopes Moreira, M. E., Nielsen-Saines, K., Brasil, P., Kerin, T., Damasceno, L., Pone, M., et al. (2018). Neurodevelopment in Infants Exposed to Zika Virus In Utero. *N. Engl. J. Med.* 379 (24), 2377–2379. doi:10.1056/NEJMc1800098
- Loyola, S., Huaman, A., Popuche, D., Castillo, E., Ampuero, J. S., Silva, M., et al. (2021). Evaluation of Two Serological Assays for Diagnosing Zika Virus Infection. *Diagnostics* 11 (9), 1696. doi:10.3390/diagnostics11091696
- Macnamara, F. N. (1954). Zika Virus : A Report on Three Cases of Human Infection during an Epidemic of Jaundice in Nigeria. *Trans. R. Soc. Trop. Med. Hyg.* 48 (2), 139–145. doi:10.1016/0035-9203(54)90006-1
- Maia, C. Q., Lima, W. G., Nizer, W. S. d. C., and Ferreira, J. M. S. (2021). Epilepsy in Children with Congenital Zika Syndrome: A Systematic Review and Metaanalysis. *Epilepsia* 62 (5), 1193–1207. doi:10.1111/epi.16890
- Major, E. O., Rausch, D., Marra, C., and Clifford, D. (2000). HIV-associated Dementia. *Science* 288 (5465), 439. doi:10.1126/science.288.5465.439d
- Marques, F. J. P., Teixeira, M. C. S., Barra, R. R., de Lima, F. M., Dias, B. L. S., Pupe, C., et al. (2019). Children Born with Congenital Zika Syndrome Display Atypical Gross Motor Development and a Higher Risk for Cerebral Palsy. J. Child. Neurol. 34 (2), 81–85. doi:10.1177/0883073818811234
- Martinot, A. J., Abbink, P., Afacan, O., Prohl, A. K., Bronson, R., Hecht, J. L., et al. (2018). Fetal Neuropathology in Zika Virus-Infected Pregnant Female Rhesus Monkeys. *Cell* 173, 1111–1122. doi:10.1016/j.cell.2018.03.019
- Mayer-Proschel, M., Hogestyn, J., and Mock, D. (2018). Contributions of Neurotropic Human Herpesviruses Herpes Simplex Virus 1 and Human Herpesvirus 6 to Neurodegenerative Disease Pathology. *Neural Regen. Res.* 13 (2), 211–221. doi:10.4103/1673-5374.226380
- McGrath, E. L., Rossi, S. L., Gao, J., Widen, S. G., Grant, A. C., Dunn, T. J., et al. (2017). Differential Responses of Human Fetal Brain Neural Stem Cells to Zika Virus Infection. Stem Cel. Rep. 8 (3), 715–727. doi:10.1016/j.stemcr.2017.01.008
- Mejdoubi, M., Monthieux, A., Cassan, T., Lombard, C., Flechelles, O., and Adenet, C. (2017). Brain MRI in Infants after Maternal Zika Virus Infection during Pregnancy. N. Engl. J. Med. 377 (14), 1399–1400. doi:10.1056/NEJMc1612813
- Melo, A., Gama, G. L., Da Silva Júnior, R. A., De Assunção, P. L., Tavares, J. S., Da Silva, M. B., et al. (2020). Motor Function in Children with Congenital Zika Syndrome. Dev. Med. Child. Neurol. 62 (2), 221–226. doi:10.1111/dmcn.14227
- Mendes, A. G., Campos, D. d. S., Silva, L. B., Moreira, M. E. L., and Arruda, L. O. d. (2020). Enfrentando uma nova realidade a partir da síndrome congênita Do vírus zika: a perspectiva das famílias. *Ciênc. Saúde Coletiva* 25 (10), 3785–3794. doi:10.1590/1413-812320202510.00962019
- Mesci, P., Macia, A., Moore, S. M., Shiryaev, S. A., Pinto, A., Huang, C.-T., et al. (2018). Blocking Zika Virus Vertical Transmission. *Sci. Rep.* 8 (1), 1218. doi:10. 1038/s41598-018-19526-4
- Mlakar, J., Korva, M., Tul, N., Popović, M., Poljšak-Prijatelj, M., Mraz, J., et al. (2016). Zika Virus Associated with Microcephaly. *N. Engl. J. Med.* 374 (10), 951–958. doi:10.1056/NEJMoa1600651
- Moore, C. A., Staples, J. E., Dobyns, W. B., Pessoa, A., Ventura, C. V., Fonseca, E. B. d., et al. (2017). Characterizing the Pattern of Anomalies in Congenital Zika Syndrome for Pediatric Clinicians. *JAMA Pediatr.* 171 (3), 288–295. doi:10. 1001/jamapediatrics.2016.3982
- Morris, J., Orioli, I. M., Benavides-Lara, A., de la Paz Barboza-Arguello, M., Tapia, M. A. C., de França, G. V. A., et al. (2021). Prevalence of Microcephaly: the Latin American Network of Congenital Malformations 2010-2017. *bmjpo* 5, e001235. doi:10.1136/bmjpo-2021-001235
- Moura da Silva, A. A., Ganz, J. S. S., Sousa, P. d. S., Doriqui, M. J. R., Ribeiro, M. R. C., Branco, M. d. R. F. C., et al. (2016). Early Growth and Neurologic Outcomes of Infants with Probable Congenital Zika Virus Syndrome. *Emerg. Infect. Dis.* 22 (11), 1953–1956. doi:10.3201/eid2211.160956
- Mulkey, S. B., Bulas, D. I., Vezina, G., Fourzali, Y., Morales, A., Arroyave-Wessel, M., et al. (2019). Sequential Neuroimaging of the Fetus and Newborn with In Utero Zika Virus Exposure. *JAMA Pediatr.* 173 (1), 52–59. doi:10.1001/ jamapediatrics.2018.4138

- Mulkey, S. B., Vezina, G., Bulas, D. I., Khademian, Z., Blask, A., Kousa, Y., et al. (2018). Neuroimaging Findings in Normocephalic Newborns with Intrauterine Zika Virus Exposure. *Pediatr. Neurol.* 78, 75–78. doi:10.1016/j.pediatrneurol.2017.10.012
- Muñoz, L., Barreras, P., and Pardo, C. (2016). Zika Virus-Associated Neurological Disease in the Adult: Guillain-Barré Syndrome, Encephalitis, and Myelitis. Semin. Reprod. Med. 34 (5), 273–279. doi:10.1055/s-0036-1592066
- N. Costa, M. C., Cardim, L. L., Teixeira, M. G., Barreto, M. L., Carvalho-Sauer, R. d. C. O. d., Barreto, F. R., et al. (2020). Case Fatality Rate Related to Microcephaly Congenital Zika Syndrome and Associated Factors: A Nationwide Retrospective Study in Brazil †. Viruses 12 (11), 1228. doi:10.3390/v12111228
- Nem de Oliveira Souza, I., Frost, P. S., França, J. V., Nascimento-Viana, J. B., Neris, R. L. S., Freitas, L., et al. (2018). Acute and Chronic Neurological Consequences of Early-Life Zika Virus Infection in Mice. *Sci. Transl. Med.* 10 (444), eaar2749. doi:10.1126/scitranslmed.aar2749
- Nielsen-Saines, K., Brasil, P., Kerin, T., Vasconcelos, Z., Gabaglia, C. R., Damasceno, L., et al. (2019). Delayed Childhood Neurodevelopment and Neurosensory Alterations in the Second Year of Life in a Prospective Cohort of ZIKV-Exposed Children. *Nat. Med.* 25 (8), 1213–1217. doi:10.1038/s41591-019-0496-1
- Nunes, M. L., Esper, N. B., Franco, A. R., Radaelli, G., Soder, R. B., Bomfim, R., et al. (2021). Epilepsy after Congenital Zika Virus Infection: EEG and Neuroimaging Features. *Seizure* 84, 14–22. doi:10.1016/j.seizure.2020.11.004
- Pascale, E., Di Battista, M. E., Rubino, A., Purcaro, C., Valente, M., Fattapposta, F., et al. (2016). Genetic Architecture of MAPT Gene Region in Parkinson Disease Subtypes. *Front. Cel. Neurosci.* 10, 96. doi:10.3389/fncel.2016.00096
- Pedrosa, C. d. S. G., Souza, L. R. Q., Gomes, T. A., de Lima, C. V. F., Ledur, P. F., Karmirian, K., et al. (2020). The Cyanobacterial Saxitoxin Exacerbates Neural Cell Death and Brain Malformations Induced by Zika Virus. *Plos Negl. Trop. Dis.* 14 (3), e0008060. doi:10.1371/journal.pntd.0008060
- Peiter, P. C., Pereira, R. d. S., Nunes Moreira, M. C., Nascimento, M., Tavares, M. d. F. L., Franco, V. d. C., et al. (2020). Zika Epidemic and Microcephaly in Brazil: Challenges for Access to Health Care and Promotion in Three Epidemic Areas. *PloS one* 15 (7), e0235010. doi:10.1371/journal.pone.0235010
- Pena, L. J., Miranda Guarines, K., Duarte Silva, A. J., Sales Leal, L. R., Mendes Félix, D., Silva, A., et al. (2018). *In Vitro* and *In Vivo* Models for Studying Zika Virus Biology. *J. Gen. Virol.* 99 (12), 1529–1550. doi:10.1099/jgv.0.001153
- Pereira, H. V. F. S., Dos Santos, S. P., Amâncio, A. P. R. L., de Oliveira-Szejnfeld, P. S., Flor, E. O., de Sales Tavares, J., et al. (2020). Neurological Outcomes of Congenital Zika Syndrome in Toddlers and Preschoolers: a Case Series. *Lancet Child. Adolesc. Health* 4 (5), 378–387. doi:10.1016/S2352-4642(20)30041-9
- Peçanha, P. M., Gomes Junior, S. C., Pone, S. M., Pone, M. V. d. S., Vasconcelos, Z., Zin, A., et al. (2020). Neurodevelopment of Children Exposed Intra-uterus by Zika Virus: A Case Series. *PloS one* 15 (2), e0229434. doi:10.1371/journal.pone.0229434
- Pierson, T. C., and Diamond, M. S. (2018). The Emergence of Zika Virus and its New Clinical Syndromes. *Nature* 560 (7720), 573–581. doi:10.1038/s41586-018-0446-y
- Platt, D. J., Smith, A. M., Arora, N., Diamond, M. S., Coyne, C. B., and Miner, J. J. (2018). Zika Virus-Related Neurotropic Flaviviruses Infect Human Placental Explants and Cause Fetal Demise in Mice. *Sci. Transl. Med.* 10 (426), eaao7090. doi:10.1126/scitranslmed.aao7090
- Qian, X., Nguyen, H. N., Song, M. M., Hadiono, C., Ogden, S. C., Hammack, C., et al. (2016). Brain-Region-Specific Organoids Using Mini-Bioreactors for Modeling ZIKV Exposure. *Cell* 165 (5), 1238–1254. doi:10.1016/j.cell.2016.04.032
- Quincozes-Santos, A., Santos, C. L., de Souza Almeida, R. R., da Silva, A., Thomaz, N. K., Costa, N. L. F., et al. (2021). Gliotoxicity and Glioprotection: the Dual Role of Glial Cells. *Mol. Neurobiol.* 58 (12), 6577–6592. doi:10.1007/s12035-021-02574-9
- Rabe, I. B., Staples, J. E., Villanueva, J., Hummel, K. B., Johnson, J. A., Rose, L., et al. (2016). Interim Guidance for Interpretation of Zika Virus Antibody Test Results. MMWR Morb. Mortal. Wkly. Rep. 65, 543–546. doi:10.15585/mmwr.mm6521e1
- Rappaport, N., Twik, M., Nativ, N., Stelzer, G., Bahir, I., Stein, T. I., et al. (2014). MalaCards: A Comprehensive Auto-maticallyMined Database of Human Diseases. *Curr. Protoc. Bioinformatics* 47, 1.24.1–1.24.19. doi:10.1002/ 0471250953.bi0124s47
- Rasmussen, S. A., Jamieson, D. J., Honein, M. A., and Petersen, L. R. (2016). Zika Virus and Birth Defects - Reviewing the Evidence for Causality. N. Engl. J. Med. 19374 (20), 1981–1987. doi:10.1056/NEJMsr1604338
- Reynolds, M. R., Jones, A. M., Petersen, E. E., Lee, E. H., Rice, M. E., Bingham, A., et al. (2017). Vital Signs: Update on Zika Virus-Associated Birth Defects and Evaluation of All U.S. Infants with Congenital Zika Virus Exposure - U.S. Zika

Pregnancy Registry, 2016. MMWR Morb Mortal Wkly Rep. 66 (13), 366–373. doi:10.15585/mmwr.mm6613e1

- Rice, M. E., Galang, R. R., Roth, N. M., Ellington, S. R., Moore, C. A., Valencia-Prado, M., et al. (2018). Vital Signs:Zika-Associated Birth Defects and Neurodevelopmental Abnormalities Possibly Associated with Congenital Zika Virus Infection - U.S. Territories and Freely Associated States, 2018. *MMWR Morb. Mortal. Wkly. Rep.* 67 (31), 858–867. doi:10.15585/mmwr.mm6731e1
- Rosa, R. L., Santi, L., Berger, M., Tureta, E. F., Quincozes-Santos, A., Souza, D. O., et al. (2020). ZIKAVID-zika Virus Infection Database: a New Platform to Analyze the Molecular Impact of Zika Virus Infection. J. Neurovirol. 26 (1), 77–83. doi:10.1007/s13365-019-00799-y
- Russell, L. J., Weaver, D. D., Bull, M. J., Weinbaum, M., and Opitz, J. M. (1984). In Utero brain Destruction Resulting in Collapse of the Fetal Skull, Microcephaly, Scalp Rugae, and Neurologic Impairment: the Fetal Brain Disruption Sequence. *Am. J. Med. Genet.* 17 (2), 509–521. doi:10.1002/ajmg.1320170213
- Sanchis, A., Cerveró, L., Bataller, A., Tortajada, J. L., Huguet, J., Crow, Y. J., et al. (2005). Genetic Syndromes Mimic Congenital Infections. J. Pediatr. 146 (5), 701–705. doi:10.1016/j.jpeds.2005.01.033
- Santi, L., Riesgo, R. S., Quincozes-Santos, A., Schuler-Faccini, L., Tureta, E. F., Rosa, R. L., et al. (2021). Zika Virus Infection Associated with Autism Spectrum Disorder: A Case Report. *Neuroimmunomodulation* 28, 229–232. doi:10.1159/ 000516560
- Sanz Cortes, M., Rivera, A. M., Yepez, M., Guimaraes, C. V., Diaz Yunes, I., Zarutskie, A., et al. (2018). Clinical Assessment and Brain Findings in a Cohort of Mothers, Fetuses and Infants Infected with ZIKA Virus. Am. J. Obstet. Gynecol. 218 (4), 440e1–440. doi:10.1016/j.ajog.2018.01.012
- Scaturro, P., Stukalov, A., Haas, D. A., Cortese, M., Draganova, K., Płaszczyca, A., et al. (2018). An Orthogonal Proteomic Survey Uncovers Novel Zika Virus Host Factors. *Nature* 561 (7722), 253–257. doi:10.1038/s41586-018-0484-5
- Schuler-Faccini, L., Ribeiro, E. M., Feitosa, I. M. L., Horovitz, D. D. G., Cavalcanti, D. P., Pessoa, A., et al. (2016). Possible Association between Zika Virus Infection and Microcephaly - Brazil, 2015. MMWR Morb. Mortal. Wkly. Rep. 65 (3), 59–62. doi:10.15585/mmwr.mm6503e2
- Sequerra, E. B., Rocha, A. J., de Medeiros, G. O. C., Neto, M. M., Maia, C. R. S., Arrais, N. M. R., et al. (2020). Association between Brain Morphology and Electrophysiological Features in Congenital Zika Virus Syndrome: A Cross-Sectional, Observational Study. *EClinicalMedicine* 26, 100508. doi:10.1016/j. eclinm.2020.100508
- Shaheen, R., Maddirevula, S., Ewida, N., Alsahli, S., Abdel-Salam, G. M. H., Zaki, M. S., et al. (2019). Genomic and Phenotypic Delineation of Congenital Microcephaly. *Genet. Med.* 21 (3), 545–552. doi:10.1038/s41436-018-0140-3
- Shao, Q., Herrlinger, S., Yang, S.-L., Lai, F., Moore, J. M., Brindley, M. A., et al. (2016). Zika Virus Infection Disrupts Neurovascular Development and Results in Postnatal Microcephaly with Brain Damage. *Development* 143 (22), 4127–4136. doi:10.1242/dev.143768
- Shapiro-Mendoza, C. K., Rice, M. E., Galang, R. R., Fulton, A. C., VanMaldeghem, K., Prado, M. V., et al. (2017). Pregnancy Outcomes after Maternal Zika Virus Infection during Pregnancy - U.S. Territories, January 1, 2016-April 25, 2017. MMWR Morb Mortal Wkly Rep. 66 (23), 615–621. doi:10.15585/mmwr.mm6623e1
- Siddharthan, V., Van Wettere, A. J., Li, R., Miao, J., Wang, Z., Morrey, J. D., et al. (2017). Zika Virus Infection of Adult and Fetal STAT2 Knock-Out Hamsters. *Virology* 507, 89–95. doi:10.1016/j.virol.2017.04.013
- Simanjuntak, Y., Ko, H.-Y., Lee, Y.-L., Yu, G.-Y., and Lin, Y.-L. (2020). Preventive Effects of Folic Acid on Zika Virus-Associated Poor Pregnancy Outcomes in Immunocompromised Mice. *Plos Pathog.* 16 (5), e1008521. doi:10.1371/ journal.ppat.1008521
- Soares, C. N., Brasil, P., Carrera, R. M., Sequeira, P., de Filippis, A. B., Borges, V. A., et al. (2016). Fatal Encephalitis Associated with Zika Virus Infection in an Adult. J. Clin. Virol. 83, 63–65. doi:10.1016/j.jcv.2016.08.297
- Soares de Oliveira-Szejnfeld, P., Levine, D., Melo, A. S. d. O., Amorim, M. M. R., Batista, A. G. M., Chimelli, L., et al. (2016). Congenital Brain Abnormalities and Zika Virus: What the Radiologist Can Expect to See Prenatally and Postnatally. *Radiology* 281 (1), 203–218. doi:10.1148/radiol.2016161584
- Sobral da Silva, P. F., Eickmann, S. H., Arraes de Alencar Ximenes, R., Ramos Montarroyos, U., de Carvalho Lima, M., Turchi Martelli, C. M., et al. (2020). Pediatric Neurodevelopment by Prenatal Zika Virus Exposure: a Cross-Sectional Study of the Microcephaly Epidemic Research Group Cohort. *BMC Pediatr.* 20 (1), 472. doi:10.1186/s12887-020-02331-2

- Souza, I. N. O., Barros-Aragão, F. G. Q., Frost, P. S., Figueiredo, C. P., and Clarke, J. R. (2019). Late Neurological Consequences of Zika Virus Infection: Risk Factors and Pharmaceutical Approaches. *Pharmaceuticals* 12 (2), 60. doi:10. 3390/ph12020060
- Strange, D. P., Green, R., Siemann, D. N., Gale, M., Jr, and Verma, S. (2018). Immunoprofiles of Human Sertoli Cells Infected with Zika Virus Reveals Unique Insights into Host-Pathogen Crosstalk. *Sci. Rep.* 8 (1), 8702. doi:10. 1038/s41598-018-27027-7
- Takahasi, E. H. M., Alves, M. T. S. S. d. B., Ribeiro, M. R. C., Souza, V. F. P., Simões, V. M. F., Borges, M. C. R., et al. (2021). Gross Motor Function in Children with Congenital Zika Syndrome. *Neuropediatrics* 52 (1), 034–043. doi:10.1055/s-0040-1718919
- Tang, H., Hammack, C., Ogden, S. C., Wen, Z., Qian, X., Li, Y., et al. (2016). Zika Virus Infects Human Cortical Neural Progenitors and Attenuates Their Growth. *Cell stem cell* 18 (5), 587–590. doi:10.1016/j.stem.2016.02.016
- Tiwari, S. K., Dang, J., Qin, Y., Lichinchi, G., Bansal, V., and Rana, T. M. (2017). Zika Virus Infection Reprograms Global Transcription of Host Cells to Allow Sustained Infection. *Emerging Microbes & Infections* 6 (4), 1–10. doi:10.1038/emi.2017.9
- Tolosa, N., Tinker, S. C., Pacheco, O., Valencia, D., Botero, D. S., Tong, V. T., et al. (2017). Zika Virus Disease in Children in Colombia, August 2015 to May 2016. *Paediatr. Perinat. Epidemiol.* 31 (6), 537–545. doi:10.1111/ppe.12391
- Trujillo, C. A., and Muotri, A. R. (2018). Brain Organoids and the Study of Neurodevelopment. *Trends Molecular Medicine* 24 (12), 982–990. doi:10.1016/ j.molmed.2018.09.005
- Valdes, V., Zorrilla, C. D., Gabard-Durnam, L., Muler-Mendez, N., Rahman, Z. I., Rivera, D., et al. (2019). Cognitive Development of Infants Exposed to the Zika Virus in Puerto Rico. JAMA Netw. Open 2 (10), e1914061. doi:10.1001/ jamanetworkopen.2019.14061
- van der Linden, H., Jr, Carvalho, M. D., van der Linden, V., Lacerda, K. M., Pessoa, A., Carneiro, M. L., et al. (2018). Epilepsy Profile in Infants with Congenital Zika Virus Infection. N. Engl. J. Med. 379 (9), 891–892. doi:10.1056/ NEJMc1716070
- van der Linden, H., Jr, van der Linden, V., Pessoa, A., and D. Valente, K. (2020b). Continuous Epileptiform Discharges during Sleep as an Evolutionary Pattern in Patients with Congenital Zika Virus Syndrome. *Epilepsia* 61 (9), e107–e115. doi:10.1111/epi.16631
- van der Linden, H., Silveira-Moriyama, L., van der Linden, V., Pessoa, A., Valente, K., Mink, J., et al. (2020a). Movement Disorders in Children with Congenital Zika Virus Syndrome. *Brain Develop.* 42 (10), 720–729. doi:10.1016/j.braindev. 2020.06.016
- van der Linden, V., de Lima Petribu, N. C., Pessoa, A., Faquini, I., Paciorkowski, A. R., van der Linden, H., Jr, et al. (2019b). Association of Severe Hydrocephalus with Congenital Zika Syndrome. *JAMA Neurol.* 76 (2), 203–210. doi:10.1001/ jamaneurol.2018.3553
- van der Linden, V., Filho, E. L. R., Lins, O. G., van der Linden, A., Aragão, M. d. F. V. V., Brainer-Lima, A. M., et al. (2016b). Congenital Zika Syndrome with Arthrogryposis: Retrospective Case Series Study. *Bmj* 354, i3899. doi:10.1136/bmj.i3899
- van der Linden, V., Pessoa, A., Dobyns, W., Barkovich, A. J., Júnior, H. v. d. L., Filho, E. L. R., et al. (2016a). Description of 13 Infants Born during October 2015-January 2016 with Congenital Zika Virus Infection without Microcephaly at Birth - Brazil. *MMWR Morb. Mortal. Wkly. Rep.* 65 (47), 1343–1348. doi:10. 15585/mmwr.mm6547e2
- Vazquez, C., and Jurado, K. A. (2020). Playing Favorites: Integrin $\alpha\nu\beta$ 5 Mediates Preferential Zika Infection of Neural Stem Cells. Cell Stem Cell 26 (2), 133–135. doi:10.1016/j.stem.2020.01.007
- Ventura, C. V., Maia, M., Dias, N., Ventura, L. O., and Belfort, R., Jr (2016b). Zika: Neurological and Ocular Findings in Infant without Microcephaly. *The Lancet* 387 (10037), 2502. doi:10.1016/S0140-6736(16)30776-0
- Ventura, C. V., Maia, M., Travassos, S. B., Martins, T. T., Patriota, F., Nunes, M. E., et al. (2016). Risk Factors Associated with the Ophthalmoscopic Findings Identified in Infants with Presumed Zika Virus Congenital Infection. JAMA Ophthalmol. 134 (8), 912–918. doi:10.1001/jamaophthalmol.2016.1784
- Ventura, C. V., Ventura Filho, M. C., and Ventura, L. O. (2019). Ocular Manifestations and Visual Outcome in Children with Congenital Zika Syndrome. *Top. Magn. Reson. Imaging TMRI* 28 (1), 23–27. doi:10.1097/ RMR.000000000000192
- Ventura, C. V., Zin, A., Paula Freitas, B. d., Ventura, L. O., Rocha, C., Costa, F., et al. (2021). Ophthalmological Manifestations in Congenital Zika Syndrome in 469

Brazilian Children. J. Am. Assoc. Pediatr. Ophthalmol. Strabismus 25 (3), e1-158. doi:10.1016/j.jaapos.2021.01.009

- Ventura, L. O., Lawrence, L., Ventura, C. V., Dutton, G. N., Marinho, P., Ferro, P. F., et al. (2017). Response to Correction of Refractive Errors and Hypoaccommodation in Children with Congenital Zika Syndrome. J. Am. Assoc. Pediatr. Ophthalmol. Strabismus 21 (6), 480–484. doi:10.1016/j.jaapos.2017.07.206
- Ventura, L. O., Ventura, C. V., Dias, N. d. C., Vilar, I. G., Gois, A. L., Arantes, T. E., et al. (2018). Visual Impairment Evaluation in 119 Children with Congenital Zika Syndrome. J. Am. Assoc. Pediatr. Ophthalmol. Strabismus 22 (3), 218–222. doi:10.1016/j.jaapos.2018.01.009
- Vermillion, M. S., Lei, J., Shabi, Y., Baxter, V. K., Crilly, N. P., McLane, M., et al. (2017). Intrauterine Zika Virus Infection of Pregnant Immunocompetent Mice Models Transplacental Transmission and Adverse Perinatal Outcomes. *Nat. Commun.* 8, 14575. doi:10.1038/ncomms14575
- Vianna, P., Gomes, J. d. A., Boquett, J. A., Fraga, L. R., Schuch, J. B., Vianna, F. S. L., et al. (2018). Zika Virus as a Possible Risk Factor for Autism Spectrum Disorder: Neuroimmunological Aspects. *Neuroimmunomodulation* 25 (5-6), 320–327. doi:10.1159/000495660
- Wachholz, G. E., Varela, A. P. M., Teixeira, T. F., Matos, S. M. S., Soster, P., Vianna, F. S. L., et al. (2021). Zika Virus-induced Brain Malformations in Chicken Embryos. *Birth Defects Res.* 1113 (1), 22–31. doi:10.1002/bdr2.1813
- Wadman, M. (2017). Herpes Virus May Be a Trigger for Autism. Science 2017, aal0813. doi:10.1126/science.aal0813
- Walker, C. L., Little, M.-T. E., Roby, J. A., Armistead, B., Gale, M., Jr, Rajagopal, L., et al. (2019). Zika Virus and the Nonmicrocephalic Fetus: Why We Should Still Worry. Am. J. Obstet. Gynecol. 220 (1), 45–56. doi:10.1016/j.ajog.2018.08.035
- Walteros, D. M., Soares, J., Styczynski, A. R., Abrams, J. Y., Galindo-Buitrago, J. I., Acosta-Reyes, J., et al. (2019). Long-term Outcomes of Guillain-Barré Syndrome Possibly Associated with Zika Virus Infection. *PloS one* 14 (8), e0220049. doi:10.1371/journal.pone.0220049
- Wang, S., Zhang, Q., Tiwari, S. K., Lichinchi, G., Yau, E. H., Hui, H., et al. (2020). Integrin αvβ5 Internalizes Zika Virus during Neural Stem Cells Infection and Provides a Promising Target for Antiviral Therapy. *Cel Rep.* 30 (4), 969–983. doi:10.1016/j.celrep.2019.11.020
- Wheeler, A. C., Toth, D., Ridenour, T., Lima Nóbrega, L., Borba Firmino, R., Marques da Silva, C., et al. (2020). Developmental Outcomes Among Young Children with Congenital Zika Syndrome in Brazil. *JAMA Netw. Open* 3 (5), e204096. doi:10.1001/jamanetworkopen.2020.4096
- Wichgers Schreur, P. J., van Keulen, L., Anjema, D., Kant, J., and Kortekaas, J. (2018). Microencephaly in Fetal Piglets Following In Utero Inoculation of Zika Virus. *Emerging Microbes & Infections* 7 (1), 1–11. doi:10.1038/s41426-018-0044-y
- Xu, M., Lee, E. M., Wen, Z., Cheng, Y., Huang, W.-K., Qian, X., et al. (2016). Identification of Small-Molecule Inhibitors of Zika Virus Infection and Induced

Neural Cell Death via a Drug Repurposing Screen. Nat. Med. 22 (10), 1101–1107. doi:10.1038/nm.4184

- Yepez, J. B., Murati, F. A., Pettito, M., Peñaranda, C. F., de Yepez, J., Maestre, G., et al. (2017). Ophthalmic Manifestations of Congenital Zika Syndrome in Colombia and Venezuela. *JAMA Ophthalmol.* 135 (5), 440–445. doi:10.1001/ jamaophthalmol.2017.0561
- Yockey, L. J., Varela, L., Rakib, T., Khoury-Hanold, W., Fink, S. L., Stutz, B., et al. (2016). Vaginal Exposure to Zika Virus during Pregnancy Leads to Fetal Brain Infection. *Cell* 166, 1247–1256. doi:10.1016/j.cell.2016.08.004
- Yuan, L., Huang, X.-Y., Liu, Z.-Y., Zhang, F., Zhu, X.-L., Yu, J.-Y., et al. (2017). A Single Mutation in the prM Protein of Zika Virus Contributes to Fetal Microcephaly. *Science* 358 (6365), 933–936. doi:10.1126/science.aam7120
- Zhang, F., Hammack, C., Ogden, S. C., Cheng, Y., Lee, E. M., Wen, Z., et al. (2016). Molecular Signatures Associated with ZIKV Exposure in Human Cortical Neural Progenitors. *Nucleic Acids Res.* 44 (18), 8610–8620. doi:10.1093/nar/ gkw765
- Zhu, Z., Mesci, P., Bernatchez, J. A., Gimple, R. C., Wang, X., Schafer, S. T., et al. (2020). Zika Virus Targets Glioblastoma Stem Cells through a SOX2-Integrin αvβ5 Axis. Cell Stem Cell 26 (2), 187–204. doi:10.1016/j.stem.2019.11.016
- Zin, A. A., Tsui, I., Rossetto, J., Vasconcelos, Z., Adachi, K., Valderramos, S., et al. (2017). Screening Criteria for Ophthalmic Manifestations of Congenital Zika Virus Infection. *JAMA Pediatr.* 171 (9), 847–854. doi:10.1001/jamapediatrics. 2017.1474

Conflict of Interest: The authors declare that the research was conducted in the absence of any commercial or financial relationships that could be construed as a potential conflict of interest.

Publisher's Note: All claims expressed in this article are solely those of the authors and do not necessarily represent those of their affiliated organizations, or those of the publisher, the editors and the reviewers. Any product that may be evaluated in this article, or claim that may be made by its manufacturer, is not guaranteed or endorsed by the publisher.

Copyright © 2022 Schuler-Faccini, del Campo, García-Alix, Ventura, Boquett, van der Linden, Pessoa, van der Linden Júnior, Ventura, Leal, Kowalski, Rodrigues Gerzson, Skilhan de Almeida, Santi, Beys-da-Silva, Quincozes-Santos, Guimarães, Garcez, Gomes, Vianna, Anjos da Silva, Fraga, Vieira Sanseverino, Muotri, Lopes da Rosa, Abeche, Marcolongo-Pereira and Souza. This is an open-access article distributed under the terms of the Creative Commons Attribution License (CC BY). The use, distribution or reproduction in other forums is permitted, provided the original author(s) and the copyright owner(s) are credited and that the original publication in this journal is cited, in accordance with accepted academic practice. No use, distribution or reproduction is permitted which does not comply with these terms.